



National Comprehensive
Cancer Network®

NCCN Clinical Practice Guidelines in Oncology (NCCN Guidelines®)

Pediatric Central Nervous System Cancers

Version 1.2024 — February 26, 2024

[NCCN.org](https://www.nccn.org)

[Continue](#)



NCCN Guidelines Version 1.2024 Pediatric Central Nervous System Cancers

***Amar Gajjar, MD/Chair €**
St. Jude Children's Research Hospital/
The University of Tennessee Health
Science Center

***Anita Mahajan, MD/Vice-Chair §**
Mayo Clinic Comprehensive Cancer
Center

Mohamed Abdelbaki, MD Ψ
Siteman Cancer Center at Barnes-
Jewish Hospital and Washington
University School of Medicine |
St. Louis Children's Hospital

Clarke Anderson, MD € Ψ
City of Hope National Medical Center

Reuben Antony, MD, MBBCh, MRCP Ψ
UC Davis Comprehensive Cancer
Center

Tejus Bale, MD, PhD ≠
Memorial Sloan Kettering Cancer
Center

Ranjit Bindra, MD, PhD §
Yale Cancer Center/Smilow Cancer
Hospital | Yale New Haven Children's
Hospital

Daniel C. Bowers, MD €
UT Southwestern Simmons
Comprehensive Cancer Center |
Children's Medical Center Dallas

Susan Chi, MD Ψ €
Mass General Cancer Center

Kenneth Cohen, MD, MBA € Ψ
The Sidney Kimmel Comprehensive
Cancer Center at Johns Hopkins |
Johns Hopkins Children's Center

Bonnie Cole, MD ≠
Fred Hutchinson Cancer Center |
Children's Hospital and Medical Center

Scott Coven, MD, MPH Ψ €
Indiana University Melvin and Bren
Simon Comprehensive Cancer Center
| Riley Children's Health

Wendy Darlington, MD €
The UChicago Medicine
Comprehensive Cancer Center |
UChicago Medicine Comer Children's
Hospital

***Kathleen Dorris, MD € Ψ**
University of Colorado Cancer Center |
Children's Hospital Colorado

Jennifer Elster, MD Ψ
UC San Diego Moores Cancer Center|
Rady Children's Hospital-San Diego

***Ralph Ermoian, MD §**
Fred Hutchinson Cancer Center |
Seattle Children's Hospital

***Andrea Franson, MD, MS € Ψ**
University of Michigan Rogel Cancer
Center | C.S. Mott Children's Hospital

Jeffrey Helgager, MD, PhD ≠
University of Wisconsin Carbone
Cancer Center | American Family
Children's Hospital

Daniel Landi, MD ‡
Duke Cancer Institute | Duke
Children's Hospital and Health Center

Yi Li, MD ϕ
UCSF Helen Diller Family
Comprehensive Cancer Center |
UCSF Benioff Children's Hospital

***Chi Lin, MD, PhD §**
Fred & Pamela Buffett Cancer Center |
Children's Hospital and Medical Center

Laura Metrock, MD Ψ
O'Neal Comprehensive Cancer Center
at UAB | Children's of Alabama

***Ronica Nanda, MD §**
Moffitt Cancer Center

Joshua Palmer, MD §
The Ohio State University
Comprehensive Cancer Center -
James Cancer Hospital
and Solove Research Institute |
Nationwide Children's Hospital

***Sonia Partap, MD € Ψ**
Stanford Cancer Institute |
Lucile Packard Children's Hospital

Ashley Plant, MD € Ψ
Robert H. Lurie Comprehensive
Cancer Center of Northwestern
University | Ann & Robert H. Lurie
Children's Hospital of Chicago

Sunit Pruthi, MD ϕ
Vanderbilt-Ingram Cancer Center |
Monroe Carrell Jr. Children's Hospital
at Vanderbilt

Renee Reynolds, MD ¶
Roswell Park Oishei Children's Cancer
and Blood Disorders Program

Duncan Stearns, MD €
Case Comprehensive Cancer Center/
University Hospitals Seidman Cancer
Center and Cleveland Clinic Taussig
Cancer Institute | University Hospitals
Rainbow Babies and Children's
Hospital

Phillip Storm, MD ¶
Abramson Cancer Center
at the University of Pennsylvania |
Children's Hospital of Philadelphia

***Anthony Wang, MD ¶**
UCLA Jonsson Comprehensive
Cancer Center | UCLA Mattel
Children's Hospital

Nicholas Whipple, MD, MPH €
Huntsman Cancer Institute
at the University of Utah |
Primary Children's Medical Center

Wafik Zaky, MBBCh €
The University of Texas
MD Anderson Cancer Center

NCCN

Nicole McMillian, MS
Swathi Ramakrishnan, PhD

Continue

ϕ Diagnostic radiology	€ Pediatric oncology
¶ Internal medicine	§ Radiotherapy/Radiation oncology
Ψ Neurology/Neuro-oncology	¶ Surgery/Surgical oncology
≠ Pathology	* Discussion Section Writing Committee
‡ Hematology/Hematology oncology	



[NCCN Pediatric Central Nervous System Cancers Panel Members](#) [Summary of the Guidelines Updates](#)

Pediatric Diffuse High-Grade Gliomas

[Introduction \(PGLIO INTRO\)](#)

[Radiologic Presentation \(PGLIO-1\)](#)

[Adjuvant Treatment and Follow-up \(PGLIO-2 and PGLIO-3\)](#)

[Treatment for Recurrent and Progressive Disease \(PGLIO-4\)](#)

Principles of:

- [Neuroimaging \(PGLIO-A\)](#)
- [Neuropathology \(PGLIO-B\)](#)
- [Surgery \(PGLIO-C\)](#)
- [Radiation Therapy Management \(PGLIO-D\)](#)
- [Systemic Therapy \(PGLIO-E\)](#)

Pediatric Medulloblastoma: Children and Adolescents

[Introduction \(PMB INTRO\)](#)

[Radiologic Presentation \(PMB-1\)](#)

[WNT and SHH Adjuvant/Maintenance Treatment \(PMB-2\)](#)

[Combined \(includes Groups 3 and 4\), Adjuvant/Maintenance Treatment \(PMB-3\)](#)

[Follow-up/Surveillance \(PMB-4\)](#)

[Treatment for Recurrent or Progressive Disease \(PMB-5\)](#)

Principles of:

- [Neuroimaging \(PMB-A\)](#)
- [Neuropathology \(PMB-B\)](#)
- [Surgery \(PMB-C\)](#)
- [Radiation Therapy Management \(PMB-D\)](#)
- [Systemic Therapy \(PMB-E\)](#)

[Abbreviations \(ABBR-1\)](#)

The NCCN Guidelines® are a statement of evidence and consensus of the authors regarding their views of currently accepted approaches to treatment. Any clinician seeking to apply or consult the NCCN Guidelines is expected to use independent medical judgment in the context of individual clinical circumstances to determine any patient's care or treatment. The National Comprehensive Cancer Network® (NCCN®) makes no representations or warranties of any kind regarding their content, use or application and disclaims any responsibility for their application or use in any way. The NCCN Guidelines are copyrighted by National Comprehensive Cancer Network®. All rights reserved. The NCCN Guidelines and the illustrations herein may not be reproduced in any form without the express written permission of NCCN. ©2024.

Clinical Trials: NCCN believes that the best management for any patient with cancer is in a clinical trial. Participation in clinical trials is especially encouraged.

Find an NCCN Member Institution:
<https://www.nccn.org/home/member-institutions>.

NCCN Categories of Evidence and Consensus: All recommendations are category 2A unless otherwise indicated.

See [NCCN Categories of Evidence and Consensus](#).

NCCN Categories of Preference: All recommendations are considered appropriate.

See [NCCN Categories of Preference](#).



Terminologies in all NCCN Guidelines are being actively modified to advance the goals of equity, inclusion, and representation. Updates in Version 1.2024 of the NCCN Guidelines for Pediatric Central Nervous System Cancers from Version 2.2023 include:

General

- Page designations for the Pediatric Diffuse High-Grade Gliomas algorithm changed from PED CNS to PGLIO. (eg, PED CNS-A changed to PGLIO-A)
- A new algorithm was added for the treatment of Pediatric Medulloblastoma: Children and Adolescents ([PMB INTRO](#))

Pediatric Diffuse High-Grade Gliomas

[INTRO PGLIO 1 of 2](#)

- Introduction statement revised: All patients with pediatric diffuse high-grade gliomas should be cared for by a multidisciplinary team with experience managing central nervous system (CNS) tumors. *At this time, the Pediatric Diffuse High-Grade Glioma Guideline refers to children and adolescents ≤21 years of age.*
- Footnote a is new: Primary spinal cord tumors are not addressed in these guidelines.

[INTRO PGLIO 2 of 2](#)

- Reference 5 is new: Hatoum R, Chen J, Lavergne P, et al. Extent of tumor resection and survival in pediatric patients with high-grade gliomas: A systematic review and meta-analysis. JAMA Netw Open 2022;5:e2226551.

PGLIO-1

- Radiologic Presentation; Revised: *Brain* MRI suggestive of high-grade glioma

PGLIO-A Principles of Neuroimaging

- The title for this section was changed to: Principles of ~~Brain And Spine Tumor~~ *Neuroimaging*
- Revised: "...differentiate radiation necrosis from active neoplasm, and guide biopsy. *Baseline imaging of the brain and spine, especially by MRI, is recommended before treatment for high-grade gliomas.* Imaging is always... ~~Below is a~~ *The following pages list of imaging modalities"*

[PGLIO-A 2 of 4](#)

- MRI of the Brain and/or Spine (entire neural axis) (with and without IV contrast)
 - ▶ This section has been extensively revised, including the addition of the following bullets:
 - ◇ Pediatric high-grade glioma typically presents as infiltrative T2/FLAIR hyperintense intracranial masses with indistinct borders, heterogeneous enhancement, and mass effect. These tumors may spread through the corpus callosum into the other hemisphere
 - ◇ Brain and spine MRI with and without gadolinium is the recommended imaging modality for staging and response evaluation for high-grade glioma.
 - ◇ Rapid sequence MRI is not a substitute for a full brain and spine MRI when staging or assessing for response evaluation for high-grade glioma.
 - ◇ CT is not recommended for staging and response evaluation for high-grade glioma unless in the very rare cases where MRI is not feasible.
 - ◇ Basic MRI sequences of the brain should include: T2/FLAIR, diffusion-weighted imaging (DWI), gradient echo (GRE) or susceptibility weighted imaging (SWI), T1-weighted images pre-contrast, as well as T1-weighted images in two planes post-contrast (one of which would ideally be acquired as a 3D sequence).

[PGLIO-A 3 of 4](#)

- CT of the Brain (with contrast or with and without contrast)
 - ▶ 2nd bullet revised: *Recommended* in those patients in whom an MRI is *not available* or contraindicated because of unsafe implants or foreign bodies
 - ▶ New bullet added: Noncontrast CT is generally sufficient to rule out acute intracranial abnormality. Patients should subsequently undergo MRI unless contraindicated or not available. In those cases, CT with contrast may be obtained to evaluate the mass, understanding it has limited sensitivity compared to MRI.
 - ▶ 4th bullet revised: Benefits: shorter acquisition *time*; generally no sedation is needed; ideal in acutely emergent or immediate postoperative settings; sensitive to acute blood *products* and calcium
 - ▶ Last bullet revised: Limitations: ionizing radiation; limited soft tissue contrast; *limited evaluation of metastatic disease*; metal causes *streak artifact*, which limits evaluation.

[Continued](#)**UPDATES**

**Updates in Version 1.2024 of the NCCN Guidelines for Pediatric Central Nervous System Cancers from Version 2.2023 include:****[PGLIO-A 3 of 4](#)** (continued)

- MRI Perfusion; Last bullet revised: "...other general limitations of MRI are as *previously* listed"
- MR Spectroscopy; Last bullet revised: "Limitations: complex acquisition; *technique and post-processing that benefits from expertise*; long acquisitions *times; requires* nonstandard acquisition and post-processing..."
- PET Studies
 - ▶ Bullet revised: ~~Brain~~ PET Studies
 - ▶ Limitations: *limited* spatial resolution *compared to brain CT and MRI*; *heterogenous* availability of radioisotopes; additional radiation exposure
- Supplemental Imaging for Preoperative Planning; last bullet revised: "Diffusion tensor imaging (DTI) *with tractography* may also be used to..."

[PGLIO-A 4 of 4](#)

- New references added:
 - ▶ Subramanian S, Ahmad T. Childhood Brain Tumors. StatPearls [Internet]. Treasure Island (FL): StatPearls Publishing;2023.
 - ▶ Jaju A, Li Y, Dahmouh H, et al. Imaging of pediatric brain tumors: A COG Diagnostic Imaging Committee/SPR Oncology Committee/ASPNR White Paper. *Pediatr Blood Cancer* 2023;70 Suppl 4:e30147.
 - ▶ Rogers SN, Udayasankar U, Pruthi S, et al. Imaging of pediatric spine and spinal cord tumors: A COG Diagnostic Imaging Committee/SPR Oncology Committee/ASPNR White Paper. *Pediatr Blood Cancer* 2023;70 Suppl 4:e30150.

[PGLIO-B](#)

- Section title revised: Principles of ~~Brain Tumor~~ *Neuropathology*

[PGLIO-C](#) Principles of Surgery

- Surgical Procedure
 - ▶ 3rd bullet revised: In pediatric diffuse high-grade gliomas, a ~~small number of prospective and retrospective studies have~~ *meta-analysis has* demonstrated an association between greater extent of resection and improved overall survival and progression-free survival (PFS).
 - ▶ Last bullet revised: "...tumor involvement in specific critical brain areas and poor Karnofsky Performance Status (KPS) score..."
- Postoperative Management; bullets removed
 - ▶ Monitor sodium and serum osmolarity
 - ▶ Avoid fluctuations in blood pressure – hypo or hypertension

[PGLIO-D](#) Principles of Radiation Therapy Management

- Pediatric Diffuse High-Grade Glioma (except diffuse midline glioma and diffuse intrinsic pontine glioma)
 - ▶ Adjuvant (Dose, timing); 2nd arrow sub-bullet revised: Initiation of RT is recommended whenever a patient has recovered from surgery and within ~~4–8~~ 8 weeks after surgical resection.

[PGLIO-D 3 of 3](#)

- The Normal Tissue Constraints table was revised including reordering the list of Organs at Risk and corresponding constraints.
- Organs at risk:
 - ▶ Optic globes changed to *Eyes*
 - ▶ Revised: Spinal cord (*cervical spinal cord: cranial most 6 cm*)
- Footnote c is new: These are for standard-risk craniospinal irradiation (CSI) (23.4 Gy). For high-risk CSI (36 Gy), these constraints are not applicable, but should be minimized without compromising target coverage.
- Footnote d is new" Uninvolved brain is defined by the posterior fossa boost volume.

**INTRODUCTION TO PEDIATRIC DIFFUSE HIGH-GRADE GLIOMAS^{1-5,a}**

All patients with pediatric diffuse high-grade gliomas should be cared for by a multidisciplinary team with experience managing central nervous system (CNS) tumors.^b At this time, the Pediatric Diffuse High-Grade Gliomas Guideline refers to children and adolescents ≤21 years of age.

Epidemiology of Pediatric Diffuse High-Grade Gliomas

- 14.8% of all intracranial neoplasms are among children and adolescents (<19 years).
- The incidence of pediatric diffuse high-grade gliomas among children and adolescents is roughly 1.8 per 100,000 population.
- Incidence varies with age.
- 5-year overall survival is <20%.
- Prognostic features include age at presentation (<3 and >13 years), tumor location, sex, extent of resection, and genomic profile.

Risk Factors

- Inherited predispositions to cancer include, but are not limited to:
 - ▶ Neurofibromatosis type 1 (NF1)
 - ▶ Li-Fraumeni syndrome
 - ▶ Turcot syndrome/Lynch syndrome/constitutional mismatch repair deficiency (cMMRD):
 - ◊ Mutations in *APC*/familial adenomatous polyposis (FAP) locus (more often associated with medulloblastoma)
 - ◊ Mutations in mismatch repair (MMR) genes
- Exposure to ionizing radiation: Therapeutic cranial radiation treatments increase risk for pediatric diffuse high-grade gliomas.

Clinical Presentation

- The most common symptoms include effects of increased intracranial pressure, such as headache, nausea, and vomiting.
- Other presenting symptoms include seizure, hemiparesis, monoparesis, cranial nerve deficits, ataxia, hemisensory loss, dysphasia, aphasia, and memory impairment.
- Presenting symptoms among infants include increased head circumference and loss of developmental milestones.
- Shorter length of symptoms is associated with worse prognosis in older studies.

Treatment

- Treatment for pediatric diffuse high-grade gliomas frequently includes surgery, radiation therapy (RT), and chemotherapy.
- Goals of surgery include the safe reduction of tumor-associated mass effect and obtaining adequate tissue for histologic and molecular classification.
- Referral for cancer predisposition evaluation and/or genetic counseling should be considered.

^a Primary spinal cord tumors are not addressed in these guidelines.

^b A multidisciplinary team that includes pediatric oncologists/neuro-oncologists, pediatric radiation oncologists, pathologists with expertise in neuropathology and molecular pathology, pediatric neuroradiologists, and pediatric neurosurgeons is strongly encouraged.

Note: All recommendations are category 2A unless otherwise indicated.

Clinical Trials: NCCN believes that the best management of any patient with cancer is in a clinical trial. Participation in clinical trials is especially encouraged.

References



INTRODUCTION TO PEDIATRIC DIFFUSE HIGH-GRADE GLIOMAS REFERENCES

¹ Udaka YT, Packer RJ. Pediatric brain tumors. *Neurol Clin* 2018;36:533-556.

² Coleman C, Stoller S, Grotzer M, Stucklin AG. Pediatric hemispheric high-grade glioma: targeting the future. *Cancer Metastasis Rev* 2020;39:245-260.

³ Ostrom QT, Patil N, Cioffi G, et al. CBTRUS Statistical Report: Primary Brain and Other Central Nervous System Tumors Diagnosed in the United States in 2013–2017, *Neuro-Oncology* 2020;22(12 Suppl 2):iv1-iv96.

⁴ Jones C, Karajannis MA, Jones DTW, et al. Pediatric high-grade glioma: biologically and clinically in need of new thinking. *Neuro Oncol* 2017;19:153-161.

⁵ Hatoum R, Chen J, Lavergne P, et al. Extent of tumor resection and survival in pediatric patients with high-grade gliomas: A systematic review and meta-analysis. *JAMA Netw Open* 2022;5:e2226551.

Note: All recommendations are category 2A unless otherwise indicated.

Clinical Trials: NCCN believes that the best management of any patient with cancer is in a clinical trial. Participation in clinical trials is especially encouraged.



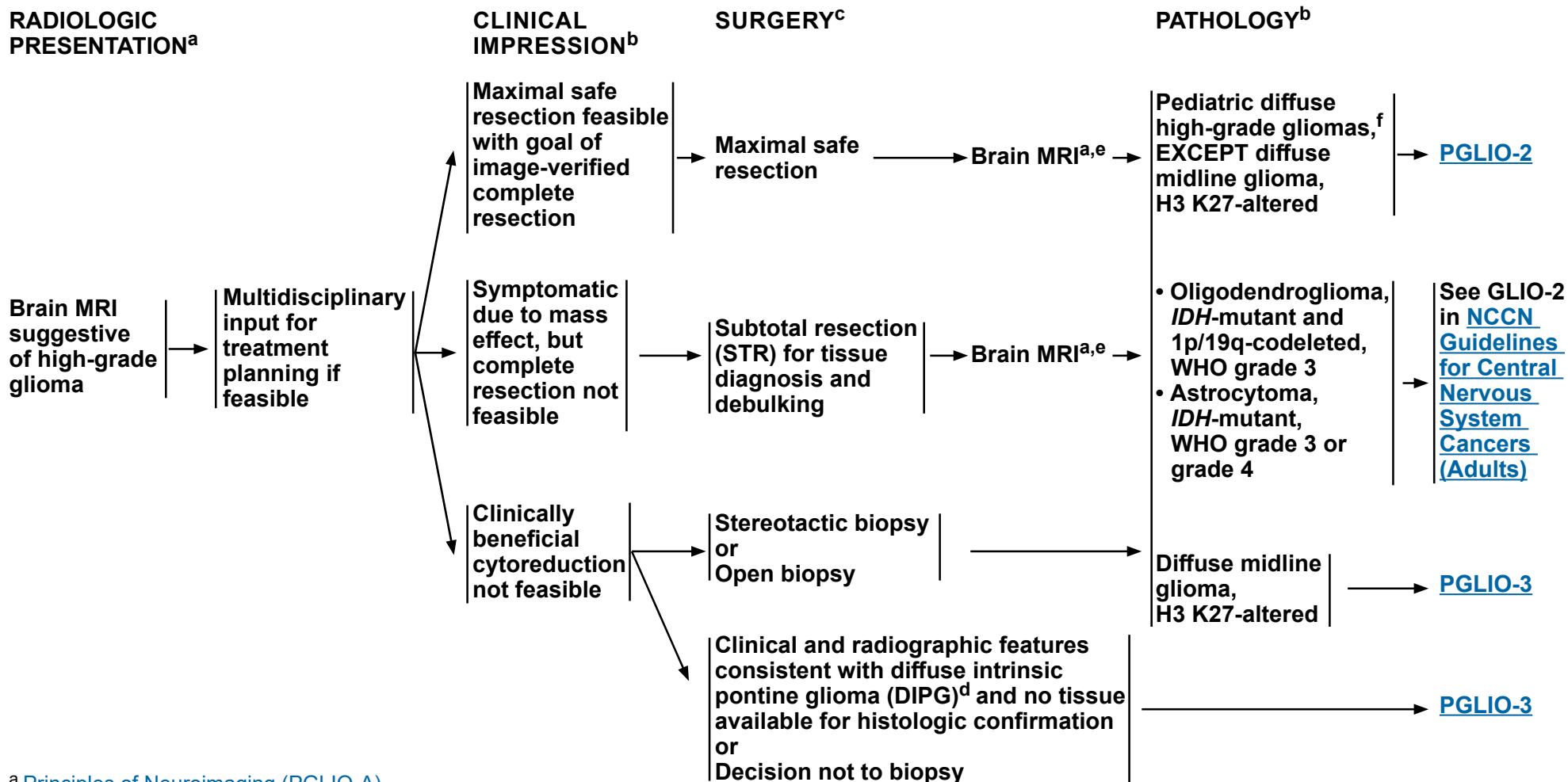

^a [Principles of Neuroimaging \(PGLIO-A\)](#).

^b [Principles of Neuropathology \(PGLIO-B\)](#).

^c The goals of surgery are to obtain a pathologic diagnosis and molecular genetic characterization, alleviate symptoms related to increased intracranial pressure or tumor mass effect, increase survival, and decrease corticosteroid dose requirements. See [Principles of Surgery \(PGLIO-C\)](#).

^d Encourage biopsy if atypical features on MRI are present, if patient is <3 years of age, or if standard of care at institution.

^e Postoperative follow-up is ideally between 24–48 hours.

^f Diagnoses include diffuse hemispheric glioma, H3 G34-mutant; pediatric diffuse high-grade glioma, H3 wild-types and *IDH* wild-type; and infant-type hemispheric glioma, in addition to other high-grade glial entities.

Note: All recommendations are category 2A unless otherwise indicated.

Clinical Trials: NCCN believes that the best management of any patient with cancer is in a clinical trial. Participation in clinical trials is especially encouraged.



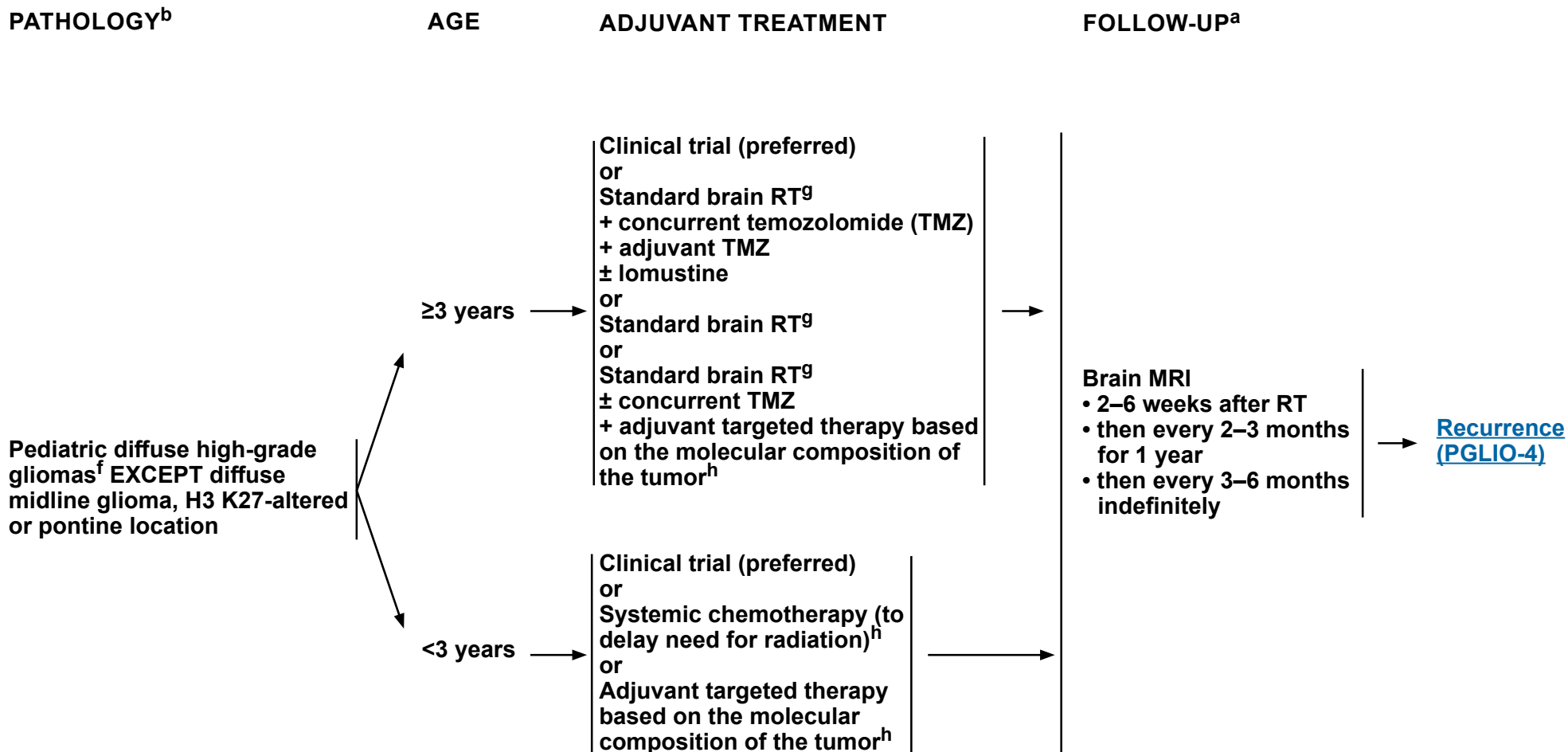

^a [Principles of Neuroimaging \(PGLIO-A\)](#).

^b [Principles of Neuropathology \(PGLIO-B\)](#).

^f Diagnoses include diffuse hemispheric glioma, H3 G34-mutant; pediatric diffuse high-grade glioma, H3 wild-types and IDH wild-type; and infant-type hemispheric glioma, in addition to other high-grade glial entities.

^g [Principles of Radiation Therapy Management \(PGLIO-D\)](#).

^h [Principles of Systemic Therapy \(PGLIO-E\)](#).

Note: All recommendations are category 2A unless otherwise indicated.
Clinical Trials: NCCN believes that the best management of any patient with cancer is in a clinical trial. Participation in clinical trials is especially encouraged.



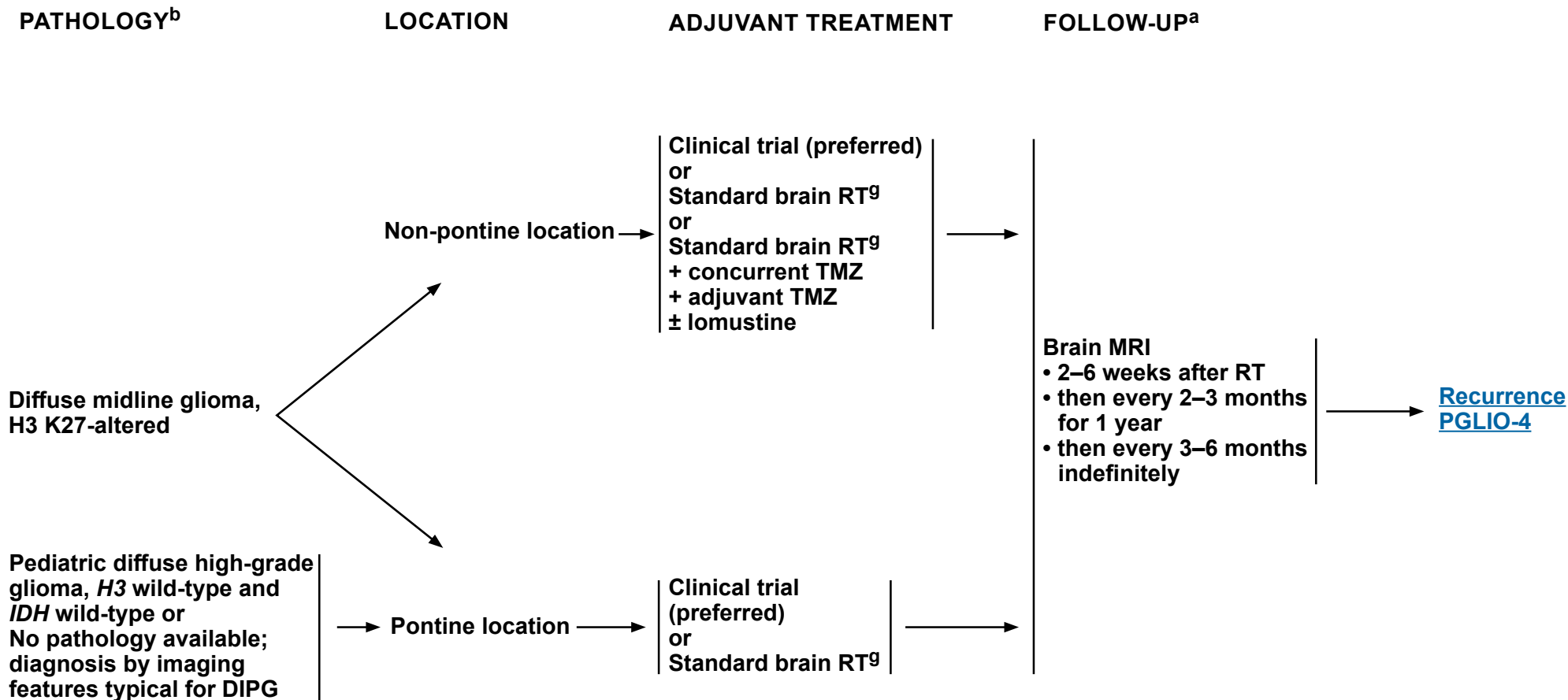

^a [Principles of Neuroimaging \(PGLIO-A\)](#).

^b [Principles of Neuropathology \(PGLIO-B\)](#).

^g [Principles of Radiation Therapy Management \(PGLIO-D\)](#).

Note: All recommendations are category 2A unless otherwise indicated.
Clinical Trials: NCCN believes that the best management of any patient with cancer is in a clinical trial. Participation in clinical trials is especially encouraged.



NCCN Guidelines Version 1.2024

Pediatric Diffuse High-Grade Gliomas



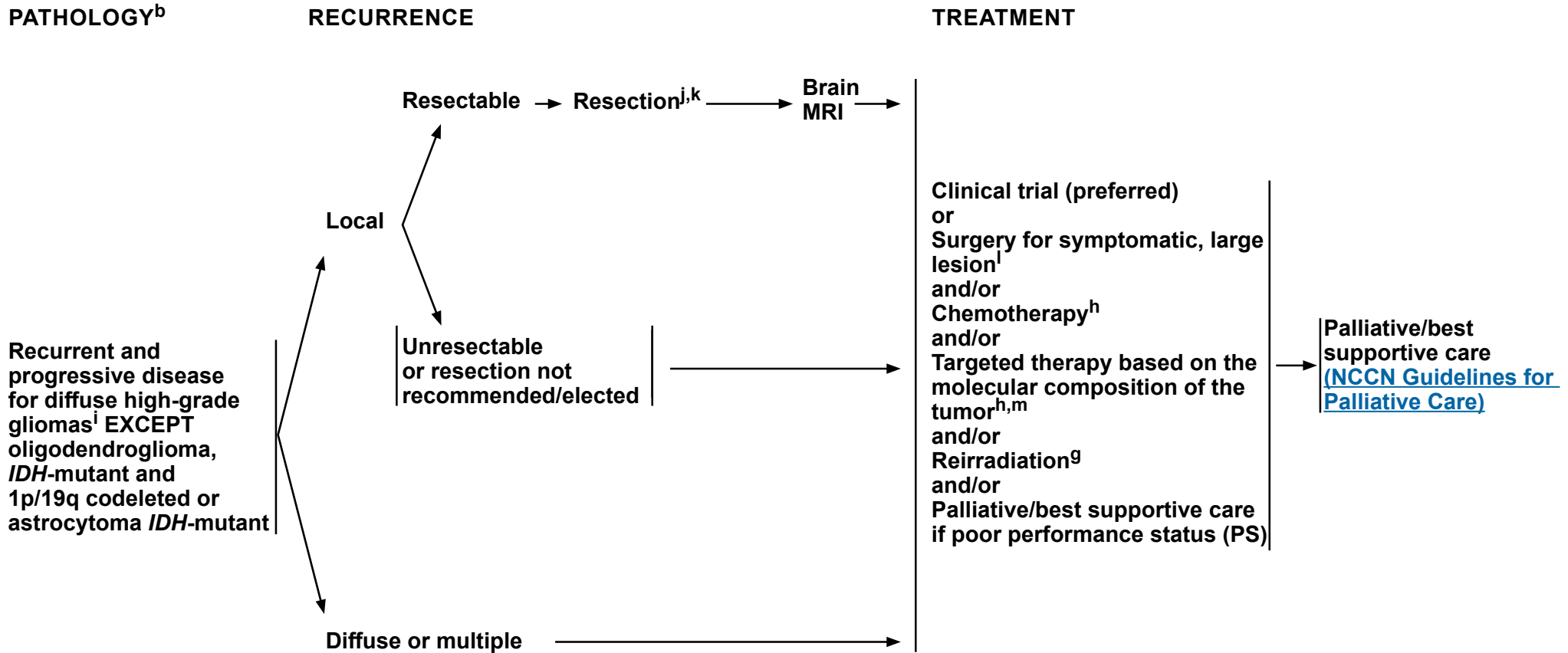

^b [Principles of Neuropathology \(PGLIO-B\)](#).

^g [Principles of Radiation Therapy Management \(PGLIO-D\)](#).

^h [Principles of Systemic Therapy \(PGLIO-E\)](#).

ⁱ Diagnoses include diffuse hemispheric glioma, H3 G34-mutant; pediatric diffuse high-grade glioma, H3 wild-types and IDH wild-type; infant-type hemispheric glioma; and diffuse midline glioma, H3 K27-altered, in addition to other high-grade glial entities.

^j [Principles of Surgery PGLIO-C](#).

^k Consider enrollment in phase 0 or preoperative clinical trials before resection.

^l Re-resection at the time of recurrence may improve outcomes. As in adult patients with diffuse high-grade glioma, tumor involvement in specific critical brain areas and poor PS score may be associated with unfavorable re-resection outcomes.

^m For high tumor mutational burden (TMB) or personal or family history of cMMRD, consider checkpoint blockade; RAF and MEK inhibition for tumors with *BRAF* V600E mutation, and TRK inhibitors for tumors with *NTRK* gene fusion are recommended.

Note: All recommendations are category 2A unless otherwise indicated.

Clinical Trials: NCCN believes that the best management of any patient with cancer is in a clinical trial. Participation in clinical trials is especially encouraged.



PRINCIPLES OF NEUROIMAGING^a

Conventional MRI is recommended for tumor diagnosis, surgical guidance, and therapeutic monitoring. It may be complemented by advanced neuroimaging techniques such as magnetic resonance (MR) perfusion imaging, MR spectroscopy, and PET to enhance diagnostic capability, differentiate radiation necrosis from active neoplasm, and guide biopsy. Baseline imaging of the brain and spine, especially by MRI, is recommended before treatment for high-grade gliomas. Imaging is always recommended to investigate the etiology of emergent signs and symptoms. The following pages list imaging modalities available and used in neuro-oncology to make treatment decisions.

^a Some imaging modalities or techniques may not be available at all institutions.

Note: All recommendations are category 2A unless otherwise indicated.

Clinical Trials: NCCN believes that the best management of any patient with cancer is in a clinical trial. Participation in clinical trials is especially encouraged.

[Continued](#)
[References](#)

PGLIO-A
1 OF 4

**PRINCIPLES OF NEUROIMAGING^a****MRI¹⁻⁴ of the Brain and/or Spine (entire neural axis) (with and without IV contrast)**

- **Benefits:** Excellent soft tissue contrast and depiction of neoplasms through a combination of standard, universally available pulse sequences; able to demonstrate characteristic imaging appearance of pediatric high-grade gliomas to facilitate diagnosis and evaluate for metastatic disease; and confers no ionizing radiation
- **Limitations:** Relatively long examinations and sensitive to patient motion, so younger children generally require deep sedation/anesthesia; implanted metallic devices can cause significant artifact; some implants are unsafe in MRI environment
- **Pediatric high-grade glioma typically presents as infiltrative T2/FLAIR hyperintense intracranial masses with indistinct borders, heterogeneous enhancement, and mass effect. These tumors may spread through the corpus callosum into the other hemisphere.⁵**
- **Brain and spine MRI with and without gadolinium is the recommended imaging modality for staging and response evaluation for high-grade glioma.**
- **Rapid sequence MRI is not a substitute for a full brain and spine MRI when staging or assessing for response evaluation for high-grade glioma.**
- **CT is not recommended for staging and response evaluation for high-grade glioma unless in the very rare cases where MRI is not feasible.**
- **Basic MRI sequences of the brain should include: T2/FLAIR, diffusion-weighted imaging (DWI), gradient echo (GRE) or susceptibility weighted imaging (SWI), T1-weighted images pre-contrast, as well as T1-weighted images in two planes post-contrast (one of which would ideally be acquired as a 3D sequence).^{6,7}**
 - ▶ **These should be utilized for initial preliminary diagnostic evaluation and immediate postoperative follow-up (ideally within 24–48 hours post-op, if clinically feasible) to facilitate comparison of disease burden (measurable and non-measurable disease) on initial exam and extent of resection on immediate postoperative scan.**
 - ▶ **2D acquisitions should be ≤4-mm slices; 3D acquisitions should be nearly isotropic.**
 - ▶ **T1 post-contrast sequences should be obtained as either 3D T1-weighted GRE or turbo spin echo (TSE) acquisitions for planar reconstructions and/or volumetric analysis of tumors.**
- **Basic MRI imaging of the spine should include sagittal and axial T2-weighted and post-contrast T1-weighted images of the entire neural axis. Additional sequences such as high-resolution heavily T2-weighted images, 3D balanced steady-state free precession (bSSFP) sequence (CISS/FIESTA-C), and/or DWI may be helpful.^{1,7}**
 - ▶ **These should be utilized to evaluate for infiltrative disease within the spinal cord as well as leptomeningeal spread of neoplasm.**
 - ▶ **Sagittal slices should be ≤3 mm and axial slices may be 3- to 4-mm slices.**
 - ▶ **Preoperative spine imaging should be performed at the time of brain imaging, because many children require sedation to tolerate the exam and to prevent potential confusion for blood products in the spinal canal in the postoperative setting.**
 - ▶ **Postoperative spine MRIs should be delayed to occur at least 10 to 14 days postoperatively, if evaluating for leptomeningeal spread of neoplasm to avoid confusion with blood products.**
- **For MRI contrast, Group II gadolinium-based contrast agents (GBCAs) are recommended for use given the potential of higher gadolinium retention with linear GBCAs.⁶**
- **Follow-up studies of the brain and spine should be performed at intervals defined by the treatment algorithms. More frequent imaging may be necessary if indicated by the treating physician in the event of clinical deterioration or evolving imaging findings that are concerning for recurrent or residual disease.**
 - ▶ **Longitudinal follow-up studies may be complemented by MR perfusion or MR spectroscopy, if those techniques are available, to assess response to therapy or to evaluate for progression, pseudoprogression, or radiation necrosis.**

^a Some imaging modalities or techniques may not be available at all institutions.

Note: All recommendations are category 2A unless otherwise indicated.

Clinical Trials: NCCN believes that the best management of any patient with cancer is in a clinical trial. Participation in clinical trials is especially encouraged.

[Continued](#)
[References](#)

PGLIO-A
2 OF 4

**PRINCIPLES OF NEUROIMAGING^a****CT of the Brain (with contrast or with and without contrast)**

- Can be used for rapid assessment in the acute setting and for the evaluation of acute intracranial hemorrhage, ventriculomegaly, and shunt-related complications
- Recommended in those patients in whom an MRI is not available or contraindicated because of unsafe implants or foreign bodies
- Noncontrast CT is generally sufficient to rule out acute intracranial abnormality. Patients should subsequently undergo MRI unless contraindicated or not available. In those cases, CT with contrast may be obtained to evaluate the mass, understanding it has limited sensitivity compared to MRI.⁶
- Benefits: shorter acquisition time; generally no sedation is needed; ideal in acutely emergent or immediate postoperative settings; sensitive to acute blood products and calcium
- Limitations: ionizing radiation; limited soft tissue contrast; limited evaluation of metastatic disease; metal causes streak artifact, which limits evaluation

MR Perfusion^{6,8-10}: Measures cerebral blood volume and/or cerebral blood flow in neoplasms; choice of various techniques (dynamic susceptibility contrast-enhanced [DSC] vs. dynamic contrast-enhanced [DCE] vs. arterial spin labeling [ASL] perfusion) will depend upon user availability and preference

- May be helpful for grading neoplasms, assessing response to therapy, identifying malignant degeneration and pseudoprogression, distinguishing radiation necrosis from recurrent neoplasm, and choosing biopsy site
- Limitations: reliability degraded by adjacent metal, blood byproducts, air, and bone/soft tissue interface; other general limitations of MRI are as previously listed

MR Spectroscopy^{6,10,11}: Assess metabolites of neoplasms (choice of single voxel vs. multivoxel spectroscopy will depend on user preference and availability)

- May be helpful for grading neoplasms, assessing response to therapy, identifying malignant degeneration and pseudoprogression, distinguishing radiation necrosis from recurrent neoplasm, and choosing biopsy site
- Limitations: complex acquisition technique and post-processing that benefits from expertise; long acquisition times; requires nonstandard acquisition and post-processing; reliability degraded by adjacent metal, blood byproducts, and bone/soft tissue/air interfaces

PET Studies: Assess brain tissue metabolism with radiopharmaceuticals

- May be useful in differentiating between neoplasm and radiation necrosis, tumor grading, or identifying more aggressive focus for biopsy
- Limitations: limited spatial resolution compared to brain CT and MRI; heterogenous availability of radioisotopes; additional radiation exposure

Supplemental Imaging for Preoperative Planning:

- Isotropic volumetric MRI to accurately localize the neoplasms by coregistering the data with intraoperative guidance software; often complemented with isotropic CT studies to improve localization⁶
- Functional MRI studies can be used to depict spatial relationships between eloquent cortex (eg, regions of the brain primarily responsible for speech, vision, and motor and sensory function) and the neoplasms to serve as a road map and promote safe resections⁶
- Diffusion tensor imaging (DTI) with tractography may also be used to localize major white matter tracts underlying the eloquent cortex that could also compromise vital functions if injured during surgery⁶

^a Some imaging modalities or techniques may not be available at all institutions.

Note: All recommendations are category 2A unless otherwise indicated.

Clinical Trials: NCCN believes that the best management of any patient with cancer is in a clinical trial. Participation in clinical trials is especially encouraged.

[References](#)

**REFERENCES**

- ¹ Erker C, Tamrazi B, Poussaint TY, et al. Response assessment in paediatric high-grade glioma: recommendations from the Response Assessment in Pediatric Neuro-Oncology (RAPNO) working group. *Lancet Oncol* 2020;21:e317-e329.
- ² Cooney TM, Cohen KJ, Guimaraes CV, et al. Response assessment in diffuse intrinsic pontine glioma: recommendations from the Response Assessment in Pediatric Neuro-Oncology (RAPNO) working group. *Lancet Oncol* 2020;21:e330-e336.
- ³ Jaspan T, Morgan PS, Warmuth-Metz M, et al. Response assessment in pediatric neuro-oncology: Implementation and expansion of the RANO criteria in a randomized phase II trial of pediatric patients with newly diagnosed high-grade gliomas. *AJNR Am J Neuroradiol* 2016;37:1581-1587.
- ⁴ Ellingson BM, Bendszus M, Boxerman J, et al. Consensus recommendations for a standardized brain tumor imaging protocol in clinical trials. *Neuro Oncol* 2015;17:1188-1198.
- ⁵ Subramanian S, Ahmad T. *Childhood Brain Tumors*. StatPearls [Internet]. Treasure Island (FL): StatPearls Publishing;2023.
- ⁶ Jaju A, Li Y, Dahmouh H, et al. Imaging of pediatric brain tumors: A COG Diagnostic Imaging Committee/SPR Oncology Committee/ASPNR White Paper. *Pediatr Blood Cancer* 2023;70 Suppl 4:e30147.
- ⁷ Rogers SN, Udayasankar U, Pruthi S, et al. Imaging of pediatric spine and spinal cord tumors: A COG Diagnostic Imaging Committee/SPR Oncology Committee/ASPNR White Paper. *Pediatr Blood Cancer* 2023;70 Suppl 4:e30150.
- ⁸ Wan B, Wang S, Tu M, et al. The diagnostic performance of perfusion MRI for differentiating glioma recurrence from pseudoprogression: A meta-analysis. *Medicine (Baltimore)* 2017;96:e6333.
- ⁹ Barajas RF Jr, Chang JS, Segal MR, et al. Differentiation of recurrent glioblastoma multiforme from radiation necrosis after external beam radiation therapy with dynamic susceptibility-weighted contrast-enhanced perfusion MR imaging. *Radiology* 2009;253:486-496.
- ¹⁰ van Dijken BRJ, van Laar PJ, Holtman GA, van der Hoorn A. Diagnostic accuracy of magnetic resonance imaging techniques for treatment response evaluation in patients with high-grade glioma, a systematic review and meta-analysis. *Eur Radiol* 2017;27:4129-4144..
- ¹¹ Zhang H, Ma L, Wang Q, et al. Role of magnetic resonance spectroscopy for the differentiation of recurrent glioma from radiation necrosis: a systematic review and meta-analysis. *Eur J Radiol* 2014;83:2181-2189.

Note: All recommendations are category 2A unless otherwise indicated.**Clinical Trials: NCCN believes that the best management of any patient with cancer is in a clinical trial. Participation in clinical trials is especially encouraged.**



PRINCIPLES OF NEUROPATHOLOGY

The standard practice for tumor classification should involve integration of histologic and molecular features, as per the World Health Organization (WHO) 2021 Classification of Tumors of the Central Nervous System. A general workflow for processing of tissue and tumor characterization using histologic, immunohistochemical (IHC), and molecular data is presented. However, this is not meant to serve as an exhaustive algorithm for diagnosis and classification of the multitude of subtypes of pediatric diffuse high-grade gliomas that have presently been described.

Standard Histopathologic Examination and Classification

Histologic and IHC examination of the tumor should be performed. Care should be taken to conserve tissue, and IHC studies for molecular markers may be skipped in lieu of submitting tissue directly for molecular studies in cases where the specimen is scant. Commonly used IHC markers for molecular alterations, and broad indications for using them, are presented below. Molecular alterations demonstrated by IHC may require confirmation by molecular methods ([Molecular Characterization \[PGLIO-B 2 of 4\]](#)).

Commonly Used IHC Markers for High-Grade Glial Tumors

- ***BRAF* V600E** (particularly if epithelioid or piloid histology): potentially therapeutically actionable
- **H3 K27me3** (particularly for midline, diffuse glial tumors¹): Loss (negativity) is diagnostic of diffuse midline glioma, H3 K27-altered, WHO grade 4, with fulfillment of appropriate histologic parameters, particularly with a supportive molecular profile. Should be used in conjunction with H3 K27M, in which positivity is also diagnostic of this entity in the appropriate context
- ***INI1* (SMARCB1)** rhabdoid morphology
- ***IDH1* R132H** (particularly for adolescent and young adult [AYA] patients): Positivity is diagnostic of an *IDH*-mutant diffuse glioma including oligodendroglioma; *IDH*-mutant and 1p/19q codeleted, and astrocytoma, *IDH*-mutant. These tumors are considered to be adult-type diffuse gliomas and are beyond the scope of these guidelines. Please refer to the adult [NCCN Guidelines for Central Nervous System Cancers](#).

Limited Tissue Sample/Specimen

- When tissue is limited, recommend obtaining the following if possible:
 - ▶ Hematoxylin and eosin (H&E) histology
 - ▶ Limited IHC panel
 - ▶ Next-generation sequencing (NGS)
 - ▶ Methylation profiling
- Limited IHC panels should only employ stains that would provide essential diagnostic information; in cases of particularly limited tissue, stains for mutations (such as *IDH1* R132H or *BRAF* V600E) already covered by NGS can also be omitted if redundant.

Note: All recommendations are category 2A unless otherwise indicated.

Clinical Trials: NCCN believes that the best management of any patient with cancer is in a clinical trial. Participation in clinical trials is especially encouraged.

[Continued](#)
[References](#)

PGLIO-B
1 OF 4

**PRINCIPLES OF NEUROPATHOLOGY****Molecular Characterization**

- **Pediatric diffuse high-grade gliomas comprise a rare, but biologically diverse group of tumors. In adults, molecular workup has remained relatively simple, with focus on distinguishing *IDH*-mutant from *IDH*-wild-type gliomas. However, in the majority of pediatric tumors, there exists a high degree of histologic overlap and non-specificity of histologic features amongst the numerous recognized pathologic entities, and underlying molecular alterations in pediatric gliomas are distinct from those seen in adults. This underscores the immense importance of molecular testing in pediatric tumor diagnostics.**
 - ▶ **Molecular testing in many cases is critical to diagnosis, distinguishing high-grade tumors from lower grade counterparts, and uncovering alterations that have been demonstrated to be prognostically relevant²⁻⁷ ([Table 1 PGLIO-B 3 of 4](#)).**
 - ▶ **While targeted therapies are still limited, clinical trial stratification is becoming increasingly dependent on molecular characterization.**
- **In light of the number of genes of interest, in conjunction with the many types of recurrent alterations (including point mutations, insertion/deletions, copy number variations, and fusions), broad molecular testing is required for comprehensive classification of pediatric diffuse high-grade gliomas:**
 - ▶ **Copy number and fusion detection:**
 - ◊ **NGS with fusion detection (*ROS1*, *MET*, *NTRK1/2/3*, *ALK*, *FGFR1/2/3*)**
 - ◊ **RNA sequencing**
 - ◊ **High-resolution copy number array**
 - ▶ **DNA methylation-based analysis may offer objective, more precise tumor classification; however, it should not be used as a first-line molecular test**
- **In the pediatric population, dedicated germline testing should be strongly considered in the appropriate clinical context, recognizing that not all sequencing assays readily distinguish between germline and somatic variants.^{8,9}**

Note: All recommendations are category 2A unless otherwise indicated.

Clinical Trials: NCCN believes that the best management of any patient with cancer is in a clinical trial. Participation in clinical trials is especially encouraged.

[Continued](#)
[References](#)

PGLIO-B
2 OF 4

PRINCIPLES OF NEUROPATHOLOGY

Table 1^{a,6,7}

Molecular Alterations of Significance in Pediatric Gliomas	Molecular Alterations Consistent with "High Grade" in Pediatric Diffuse Gliomas
<ul style="list-style-type: none"> • <i>IDH1/2</i> mutations with or without 1p/19q codeletion (adult-type gliomas) • H3 K27Me3 loss (epigenetic loss of trimethylation at this site) • <i>H3-3A K28M</i> mutation (historic synonyms H3.3 K27M and H3F3A p.K28M) • <i>H3C2</i> p.K28M mutation (historic synonyms H3.1 K27M and HIST1H3B K27M) • <i>H3C3</i> p.K28M mutation (historic synonym HIST1H3C K27M) • <i>H3 G34</i> mutation • <i>MYB</i> fusion • <i>MYBL1</i> fusion • <i>BRAF</i> V600E mutation • <i>BRAF</i> fusion • <i>BCOR</i> internal tandem duplication • <i>EGFR</i> mutations • <i>FGFR1</i> TKD-duplicated • <i>FGFR1</i> mutation • <i>FGFR1</i> fusion • <i>FGFR2</i> fusion • <i>NTRK1/2/3</i> fusion • <i>ALK</i> fusion • <i>ROS1</i> fusion • <i>MET</i> fusion • Other MAPK pathway alterations 	<ul style="list-style-type: none"> • Homozygous deletion of <i>CDKN2A/2B</i> • <i>TP53</i> mutation • Amplification of <i>PDGFRA</i>, <i>EGFR</i>, <i>MET</i>, or <i>MYCN</i> • Complex karyotype • H3 K27Me3 loss by <i>IHC/H3</i> K27M mutation by sequencing—informs a grade 4 neoplasm in appropriate context

^a Human gene nomenclature evolves over time. For a current list of gene nomenclature, please refer to the HGNC database, Human Genome Organization (HUGO) Gene Nomenclature Committee site: <https://www.genenames.org/>

Note: All recommendations are category 2A unless otherwise indicated.
Clinical Trials: NCCN believes that the best management of any patient with cancer is in a clinical trial. Participation in clinical trials is especially encouraged.

[References](#)





PRINCIPLES OF NEUROPATHOLOGY REFERENCES

- ¹ WHO classification of tumours series, 5th ed.; vol. 6. Available from: <https://tumourclassification.iarc.who.int/chapters/45>.
- ² Ryall S, Zapotocky M, Fukuoka K, et al. Integrated molecular and clinical analysis of 1,000 pediatric low-grade gliomas. *Cancer Cell* 2020;37:569-583.
- ³ Clarke M, Mackay A, Ismer B, et al. Infant high-grade gliomas comprise multiple subgroups characterized by novel targetable 3 gene fusions and favorable outcomes. *Cancer Discov* 2020;10:942-963.
- ⁴ Guerreiro Stucklin AS, Ryall S, Fukuoka, et al. Alterations in ALK/ROS1/NTRK/MET drive a group of infantile hemispheric gliomas. *Nat Commun* 2019;10:4343.
- ⁵ Johnson A, Severson E, Gay L, et al. Comprehensive genomic profiling of 282 pediatric low- and high-grade gliomas reveals genomic drivers, tumor mutational burden, and hypermutation signatures. *Oncologist* 1017;22:1478-1490.
- ⁶ Ellison DW, Hawkins C, Jones DWT, et al. cIMPACT-NOW update 4: diffuse gliomas characterized by MYB, MYBL1, or FGFR1 alterations or BRAF^{V600E} mutation. *Acta Neuropathol* 2019;137:683-687.
- ⁷ Louis DN, Wesseling P, Aldape K, et al. cIMPACT-NOW update 6: new entity and diagnostic principle recommendations of the cIMPACT-Utrecht meeting on future CNS tumor classification and grading. *Brain Pathol* 2020;30:844-856.
- ⁸ Zhang J, Walsh MF, Wu G, et al. Germline mutations in predisposition genes in pediatric cancer. *N Eng J Med* 2015;373:2336-2346.
- ⁹ Akhavanfard S, Padmanabhan R, Yehia L, et al. Comprehensive germline genomic profiles of children, adolescents and young adults with solid tumors. *Nat Commun* 2020;11:2206.

Note: All recommendations are category 2A unless otherwise indicated.

Clinical Trials: NCCN believes that the best management of any patient with cancer is in a clinical trial. Participation in clinical trials is especially encouraged.



PRINCIPLES OF SURGERY

Preoperative Assessment

- Perform labs, imaging, and multidisciplinary consult.
- Treat emergent situations prior to further investigative studies or interventions.
- Consider medical management to treat focal neurologic deficits, seizure, and pain (ie, dexamethasone, anti-epileptics, acetaminophen).
- Avoid medications that may alter the patient's neurologic examination or increase surgical risks (eg, narcotics).
- Patients should undergo neuroaxis imaging if clinically indicated.
- Consider advanced imaging in cases where patients may benefit from it.
- Consider appropriate ancillary testing.
- Outside of emergent clinical presentations, multidisciplinary case discussion should be utilized for treatment planning and optimization of patient care. Treatment decision planning should include radiation oncology, neurosurgery, radiology, and oncology/neuro-oncology.
- Consider physical therapy/occupational therapy and sleep and swallow assessments to assist with comorbidity management.
- Consider referral to a child life social worker for family/patient support.

Surgical Procedure

- Alleviate symptoms related to increased intracranial pressure or tumor mass effect, increase survival, and decrease corticosteroid dose requirements.
- Obtain adequate and optimal tissue for a pathologic diagnosis and molecular genetic characterization.
- In pediatric diffuse high-grade gliomas, a meta-analysis has demonstrated an association between greater extent of resection and improved overall survival.
- Nearly all diffuse high-grade gliomas recur. Re-resection at the time of recurrence may improve outcomes. As in adult patients with diffuse high-grade gliomas, tumor involvement in specific critical brain areas and poor PS score may be associated with unfavorable re-resection outcomes.

Postoperative Management

- Monitor for signs and symptoms of increased intracranial pressure.
- Consider the following:
 - ▶ Seizure prophylaxis¹
 - ▶ Antibiotics for infection prophylaxis
 - ▶ Deep vein thrombosis (DVT) prophylaxis

¹ Greenhalgh J, Weston J, Dendar Y, et al. Antiepileptic drugs as prophylaxis for postcraniotomy seizures. Cochrane Database Syst Rev 2020;4:CD007286.

Note: All recommendations are category 2A unless otherwise indicated.

Clinical Trials: NCCN believes that the best management of any patient with cancer is in a clinical trial. Participation in clinical trials is especially encouraged.



**PRINCIPLES OF RADIATION THERAPY MANAGEMENT****Pediatric Diffuse High-Grade Glioma (except diffuse midline glioma and diffuse intrinsic pontine glioma)****• Adjuvant (Dose, timing)**

- ▶ **50.4–54 Gy with a cone-down to 59.4 to 60 Gy in 1.8 to 2.0 Gy fractions for newly diagnosed disease.**
 - ◊ **Simultaneous integrated boost (SIB) techniques can be considered to deliver 1.8 and 2.0 Gy x 30 fractions concurrently to 54 and 60 Gy.**
- ▶ **Initiation of RT is recommended whenever a patient has recovered from surgery and within 8 weeks after surgical resection.**

• Reirradiation (Dose, timing)

- ▶ **The majority of data are from adult high-grade glioma studies of recurrent glioblastoma multiforme (GBM).**
- ▶ **Studies have suggested improvements in progression-free survival (PFS), but limited overall survival gains.**
- ▶ **Multiple dosing schedules have been reported for reirradiation and should be performed with a conformal technique.**
 - ◊ **30–35 Gy in 5–15 fractions (eg, 30 Gy in 5 fractions, or 35 Gy in 10 fractions)**
 - ◊ **54–60 Gy in 30 fractions (long interval from prior RT)**
 - ◊ **Stereotactic radiosurgery (SRS) with a median marginal dose of 16 Gy**

• Principles of Radiation Therapy (Include simulation, treatment planning, and normal tissue RT constraints)

- ▶ **Child life specialists, audio and video distraction techniques, and other pediatric-friendly interventions can improve pediatric tolerance of RT without anesthesia.**
- ▶ **Proton therapy may be considered for patients with better prognoses (eg, *IDH1*-mutated tumors, 1p/19q-codeleted, younger age).**
- ▶ **In most instances intensity-modulated RT (IMRT) allows reduction of risk or magnitude of side effects from treatment.**
- ▶ **Patients should be placed supine with immobilization. CT simulation for treatment planning should include ≤0.25 cm slice thickness. Volumetric CT simulation for treatment planning is recommended.**
- ▶ **Image-guided RT (IGRT) may be used to ensure daily setup accuracy.**
- ▶ **Tumor volumes are best defined using pre- and postoperative MRI imaging using both post-contrast T1 volumetric and T2/FLAIR sequences to define GTV. Volumetric T2/FLAIR and DTI (for white matter tracts) are optional but can be helpful sequences to define GTV.**
- ▶ **GTV1 includes the enhancing and non-enhancing areas of tumor both pre- and post-resection. GTV1 should take into account changes in brain anatomy post-resection and surgical tracts for deep tumors may be excluded if not involved pre-surgery.**
- ▶ **GTV2 will include residual tumor post-resection. It will typically include the resection bed. For no residual tumor GTV1 = GTV2.**
- ▶ **CTV1 is an isotropic 1- to 2-cm expansion of GTV1, with the larger margins along white matter tracts.**
- ▶ **CTV2 is an isotropic expansion of 0.5–1 cm on GTV2.**
- ▶ **PTV1/2 is an isotropic expansion that is institution-specific, but typically 3–5 mm, and dependent on frequency and modality of imaging, and size of the targets. Planning target volume (PTV) definition in proton therapy may be beam-specific or replaced by robustness testing.**
- ▶ **PTV1 = 50.4–54 Gy**
- ▶ **PTV2 = 59.4–60 Gy**
- ▶ **Maximal PTV coverage should be balanced against normal tissue tolerances ([PGLIO-D 3 of 3](#)).**
- ▶ **Accepted normal tissue constraints should be used, and although the prognosis of these patients often is poor, ALARA (as low as reasonably achievable) principles still apply to the lenses, retina, pituitary gland/hypothalamus, cochlea, lacrimal glands, hippocampi, temporal lobes, spinal cord, and uninvolved brain.**

Note: All recommendations are category 2A unless otherwise indicated.

Clinical Trials: NCCN believes that the best management of any patient with cancer is in a clinical trial. Participation in clinical trials is especially encouraged.

[Continued](#)**PGLIO-D**
1 OF 3



PRINCIPLES OF RADIATION THERAPY MANAGEMENT

Diffuse Midline Glioma/Diffuse Intrinsic Pontine Glioma

- Initiation of RT should be considered as soon as possible after diagnosis, given the highly effective nature of this modality for symptom management.
- Recommend using IMRT; 3D conformal RT is an acceptable option.
- 54 Gy in 1.8 Gy fractions (30 total fractions) is recommended; higher doses are now considered non-standard.
- An option of hypofractionated RT (39 Gy in 3 Gy fractions [13 total fractions]) is emerging as an alternative treatment to standard fractionation, although data are limited and studies are ongoing to assess the benefit/safety of this approach. This is also being tested in the reirradiation setting.
- Palliative reirradiation of 20–30 Gy has been shown to alleviate symptoms related to tumor progression.
- Tumor volumes
 - ▶ Gross tumor volume (GTV): Defined as the tumor best demonstrated on MRI. The MRI sequence that best defines the extent of disease should be used. The T2 sequence is usually the most appropriate image to use for GTV definition for these patients.
 - ▶ Clinical target volume (CTV): Shall include the GTV with a 1-cm margin in all directions, respecting anatomic barriers to spread.
 - ▶ Planning target volume (PTV): Shall include the CTV with a 0.3–0.5 cm margin dependent on immobilization techniques. Exact margins will be left up to the discretion of the treating radiation oncologist and may not be uniform in all dimensions. The clinician should consider the effects of the beam penumbra when designing the treatment apertures.

Note: All recommendations are category 2A unless otherwise indicated.

Clinical Trials: NCCN believes that the best management of any patient with cancer is in a clinical trial. Participation in clinical trials is especially encouraged.

[Continued](#)

PGLIO-D
2 OF 3



NCCN Guidelines Version 1.2024

Pediatric Diffuse High-Grade Gliomas

PRINCIPLES OF RADIATION THERAPY MANAGEMENT

NORMAL TISSUE CONSTRAINTS^a

Organs at Risk (OAR) ^b	Pediatric Diffuse High-Grade Glioma Constraints
Eyes	D50% ≤10 Gy D10% ≤35 Gy
Lenses	As low as possible
Optic nerves and chiasm	D50% ≤54 Gy D10% ≤56 Gy
Pituitary gland/hypothalamus	Mean dose <25 Gy ^c
Hippocampi	Mean dose <30 Gy ^c
Temporal lobes	No more than 1 cc exceeding 60 Gy, maximum dose of 65 Gy ^c
Cochlea	D50% ≤35 Gy
Brainstem	<ul style="list-style-type: none"> • Cannot exceed 60 Gy max dose <ul style="list-style-type: none"> ▶ For 60 Gy <0.3 cc, mean dose <56.1 Gy • If protons are used for a non-brainstem primary in patient with good prognosis: <ul style="list-style-type: none"> ▶ Max brainstem dose <56.6 Gy ▶ D50% <52.4 Gy
Spinal cord (cervical spinal cord: cranial most 6 cm)	D50% ≤26 Gy D10% ≤57 Gy
Uninvolved brain (Brain – PTV)	No more than 1% or 1 cc of the tissue outside of either PTV receiving more than 110% of the prescribed dose ^d

^a The noted normal tissue constraints are per COG ACNS0831 and ARAR0331.

^b In general all normal tissues should be as low as reasonably achievable even if the constraint is achieved (ALARA principle).

^c These are for standard-risk craniospinal irradiation (CSI) (23.4 Gy). For high-risk CSI (36 Gy), these constraints are not applicable, but should be minimized without compromising target coverage.

^d Uninvolved brain is defined by the posterior fossa boost volume.

Note: All recommendations are category 2A unless otherwise indicated.

Clinical Trials: NCCN believes that the best management of any patient with cancer is in a clinical trial. Participation in clinical trials is especially encouraged.



NCCN Guidelines Version 1.2024

Pediatric Diffuse High-Grade Gliomas

PRINCIPLES OF SYSTEMIC THERAPY^{a,b} (PARTICIPATION IN A CLINICAL TRIAL IS STRONGLY ENCOURAGED)

	Preferred Regimens	Other Recommended Regimens	Useful in Certain Circumstances
Adjuvant Therapy	RT + concurrent TMZ + adjuvant TMZ + lomustine ¹	RT + concurrent TMZ + adjuvant TMZ ² <u>Age <3 years:</u> • Chemotherapy only ▶ Cyclophosphamide/vincristine/cisplatin/etoposide ³ ▶ Vincristine/carboplatin/TMZ ⁴ • Targeted therapy only ▶ Targeted therapy including, but not limited to the following: – If <i>BRAF</i> V600E mutated: ▪ Dabrafenib/trametinib ⁵ ▪ Vemurafenib ⁶ – If <i>TRK</i> fusion-positive: ▪ Larotrectinib ⁷ ▪ Entrectinib ⁸ – If hypermutant tumor: ▪ Nivolumab ^{9,10} ▪ Pembrolizumab ¹¹	RT ± concurrent TMZ ^{1,2} + adjuvant targeted therapy including, but not limited to the following: <u>If <i>BRAF</i> V600E mutated:</u> • Dabrafenib/trametinib ⁵ • Vemurafenib ⁶ <u>If <i>TRK</i> fusion-positive:</u> • Larotrectinib ⁷ • Entrectinib ⁸ <u>If hypermutant tumor:</u> • Nivolumab ^{9,10} • Pembrolizumab ¹¹
Recurrent or Progressive Disease	Targeted therapy including, but not limited to the following: <u>If <i>BRAF</i> V600E mutated:</u> • Dabrafenib/trametinib ⁵ • Vemurafenib ⁶ <u>If <i>TRK</i>-fusion positive:</u> • Larotrectinib ⁷ • Entrectinib ⁸ <u>If hypermutant tumor:</u> • Nivolumab ^{9,10} • Pembrolizumab ¹¹	Reirradiation if feasible	<u>For palliation:</u> • Oral etoposide ¹² • Bevacizumab ^{13,c} • Nitrosoureas (lomustine or carmustine) ¹

^a Regimens and recommendations on this page are for those patients who elect not to participate in clinical trials.

^b Monitor (labs and/or imaging) as clinically indicated.

^c An FDA-approved biosimilar is an appropriate substitute for bevacizumab.

Note: All recommendations are category 2A unless otherwise indicated.

Clinical Trials: NCCN believes that the best management of any patient with cancer is in a clinical trial. Participation in clinical trials is especially encouraged.

[Continued](#)





PRINCIPLES OF SYSTEMIC THERAPY REFERENCES

- 1 Jakacki RI, Cohen KJ, Buxton A, et al. Phase 2 study of concurrent radiotherapy and temozolomide followed by temozolomide and lomustine in the treatment of children with high-grade glioma: a report of the Children's Oncology Group ACNS0423 study. *Neuro Oncol* 2016;18:1442-1450.
- 2 Cohen KJ, Pollack, IF, Zhou T, et al. Temozolomide in the treatment of high-grade gliomas in children: a report from the Children's Oncology Group Neuro Oncol 2011;13:317-323.
- 3 Duffner P, Krischer JP, Burger PC, et al. Treatment of infants with malignant gliomas: the Pediatric Oncology Group experience *J Neurooncol* 1996;28:245-256.
- 4 Espinoza JC, Haley K, Patel N, et al. Outcome of young children with high-grade glioma treated with irradiation-avoiding intensive chemotherapy regimens: Final report of the Head Start II and III trials *Pediatr Blood Cancer* 2016;63:1806-1813.
- 5 Toll SA, Tran HN, Cotter J, et al. Sustained response of three pediatric BRAFV600E mutated high-grade gliomas to combined BRAF and MEK inhibitor therapy. *Oncotarget* 2019;10:555-557.
- 6 Nicolaides T, Nazemi K, Crawford J, et al. Phase I study of vemurafenib in children with recurrent or progressive BRAF V600E mutant brain tumors: Pacific Pediatric Neuro-Oncology Consortium study (PNOC-002) *Oncotarget* 2020;11:1942-1952.
- 7 Laetesh TW, DuBois SG, Mascarenhas L, et al. Larotrectinib for paediatric solid tumours harbouring NTRK gene fusions: phase 1 results from a multicentre, open-label, phase 1/2 study. *Lancet Oncology* 2018;19:705-714.
- 8 Desai AV, Robinson GW, Gauvain K, et al. Entrectinib in children and young adults with solid or primary CNS tumors harboring NTRK, ROS1 or ALK aberrations (STARTRK-NG). *Neuro Oncol* 2022 Apr 8: noac087. doi: 10.1093/neuonc/noac087. Epub ahead of print. PMID: 35395680.
- 9 Bouffett E, Larouche V, Campbell BB, et al. Immune checkpoint inhibition for hypermutant glioblastoma multiforme resulting from germline biallelic mismatch repair deficiency. *J Clin Oncol* 2016;34:2206-2211.
- 10 Larouche V, Atkinson A, Albrecht S, et al. Sustained complete response of recurrent glioblastoma to combined checkpoint inhibition in a young patient with constitutional mismatch repair deficiency *Pediatr Blood Cancer* 2018;65:e27389.
- 11 Cacciotti C, Choi J, Alexandrescu S, et al. Immune checkpoint inhibition for pediatric patients with recurrent/refractory CNS tumors: a single institution experience *J Neurooncol* 2020;149:113-122.
- 12 Needle MN, Molloy PT, Geyer JR, et al. Phase II study of daily oral etoposide in children with recurrent brain tumors and other solid tumors *Med Pediatr Oncol* 1997;29:28-32.
- 13 Grill J, Massimino M, Bouffet E, et al. Phase II, open-label, randomized, multicenter trial (HERBY) of bevacizumab in pediatric patients with newly diagnosed high-grade glioma. *J Clin Oncol* 2018;36:951-958.

Note: All recommendations are category 2A unless otherwise indicated.

Clinical Trials: NCCN believes that the best management of any patient with cancer is in a clinical trial. Participation in clinical trials is especially encouraged.



**INTRODUCTION TO PEDIATRIC MEDULLOBLASTOMA: CHILDREN AND ADOLESCENTS¹⁻⁴**

- All patients with pediatric medulloblastoma should be treated by a multidisciplinary team with experience managing pediatric CNS tumors.^a At this time, the pediatric medulloblastoma Guideline refers to children and adolescents ≥3 years of age and ≤21 years of age. Treatment in children <3 years may need to be individualized.
- Early referral to radiation oncology and pediatric oncology is recommended.
- Timely molecular testing is recommended.

Epidemiology of Pediatric Medulloblastoma

- Incidence of medulloblastoma among children and adolescents <19 years old is 0.40 (95% confidence interval [CI] = 0.38–0.42) per 100,000 population.
- Consists of at least four distinct molecular subtypes. The four most often recognized molecular subtypes include wingless (WNT), sonic hedgehog (SHH), Group 3,^b and Group 4.^b
- Incidence and subtype vary with age and sex. More common among younger children and males.
- 5-year overall survival is 65%–70%.
- Prognostic features: Age at presentation (<3 years), presence of metastatic tumor, extent of resection, molecular subtype, and other molecular features, initial choice, and timing of therapy.

Risk Factors:

- **Inherited Predispositions to Cancer:**
 - ▶ Li-Fraumeni syndrome: Germline TP53 gene mutations and/or family history of breast cancer, sarcoma, leukemia, adrenocortical carcinoma, and choroid plexus carcinoma
 - ▶ Turcot syndrome/Lynch syndrome/cMMRD:
 - ◊ Associated with colon cancer, medulloblastoma, and high-grade glioma
 - ◊ Germline mutations in APC/FAP locus (more often associated with medulloblastoma), and MMR genes *hMSH2*, *hMSH6*, *hMLH1*, and *hPMS2*
 - ▶ Gorlin's syndrome [nevroid basal cell carcinoma syndrome (NBCCS)]:
 - ◊ Multiple basal cell carcinomas, jaw cysts, skeletal abnormalities, pits on palms and soles, and calcifications of dura
 - ◊ Germline PTCH1 and SUFU mutations
- Germline *BRCA2* and *PALB2* mutations

^a A multidisciplinary team that includes pediatric oncologists/neuro-oncologists, pediatric radiation oncologists, pathologists with expertise in neuropathology and molecular pathology, pediatric neuroradiologists, and pediatric neurosurgeons is strongly encouraged.

^b Historically, Groups 3 and 4 were combined and collectively referred to as "Non-WNT/non-SHH" medulloblastoma.

Note: All recommendations are category 2A unless otherwise indicated.

Clinical Trials: NCCN believes that the best management of any patient with cancer is in a clinical trial. Participation in clinical trials is especially encouraged.

[Continued](#)
[References](#)

PMB INTRO
1 OF 3





INTRODUCTION TO PEDIATRIC MEDULLOBLASTOMA: CHILDREN AND ADOLESCENTS¹⁻⁴

Clinical Presentation

- Most common symptoms include effects of increased intracranial pressure, such as headache, nausea and vomiting.
- Other presenting symptoms include ataxia, cranial nerve deficits, loss of developmental milestones, and back pain.

Treatment

- Treatment for medulloblastoma includes surgery, RT, and chemotherapy.
- Goals of surgery include maximal safe resection, reduction of tumor-associated mass effect, relief of hydrocephalus, and obtaining adequate tissue for histologic and molecular classification.
- Referral for cancer predisposition evaluation is appropriate for patients with tumors harboring molecular features suggestive of germline predisposition to cancer or clinical history is consistent with an inherited predisposition to cancer.
- If available, enrollment in molecular classification-based clinical trial is encouraged.
- Recommend referral to infertility risk/fertility preservation counseling for patients treated with chemotherapy.⁵ Also see [NCCN Guidelines for Adolescent and Young Adult \(AYA\) oncology](#) as appropriate.

Note: All recommendations are category 2A unless otherwise indicated.

Clinical Trials: NCCN believes that the best management of any patient with cancer is in a clinical trial. Participation in clinical trials is especially encouraged.





INTRODUCTION TO PEDIATRIC MEDULLOBLASTOMA: CHILDREN AND ADOLESCENTS

REFERENCES

- ¹ Northcott PA, Korshunov A, Witt H, et al. Medulloblastoma comprises four distinct molecular variants. *J Clin Oncol* 2011;10;29:1408-1414.
- ² Ostrom QT, Price M, Neff, C. CBTRUS Statistical Report: Primary Brain and Other Central Nervous System Tumors Diagnosed in the United States in 2015–2019. *Neuro Oncol* 2022;24(Suppl 5):v1-v95.
- ³ Taylor MD, Northcott PA, Korshunov A, et al. Molecular subgroups of medulloblastoma: the current consensus. *Acta Neuropathol* 2012;123:465-472.
- ⁴ Waszak SM, Northcott PA, Buchhalter I, et al. Spectrum and prevalence of genetic predisposition in medulloblastoma: a retrospective genetic study and prospective validation in a clinical trial cohort. *Lancet Oncol* 2018;19:785-798.
- ⁵ Lee SJ, Schover LR, Partridge AH, et al. American Society of Clinical Oncology recommendations on fertility preservation in cancer patients. *J Clin Oncol* 2006;24:2917-2931.

Note: All recommendations are category 2A unless otherwise indicated.

Clinical Trials: NCCN believes that the best management of any patient with cancer is in a clinical trial. Participation in clinical trials is especially encouraged.





NCCN Guidelines Version 1.2024

Pediatric Medulloblastoma: Children and Adolescents

RADIOLOGIC PRESENTATION^a

CLINICAL IMPRESSION^d

SURGERY^g



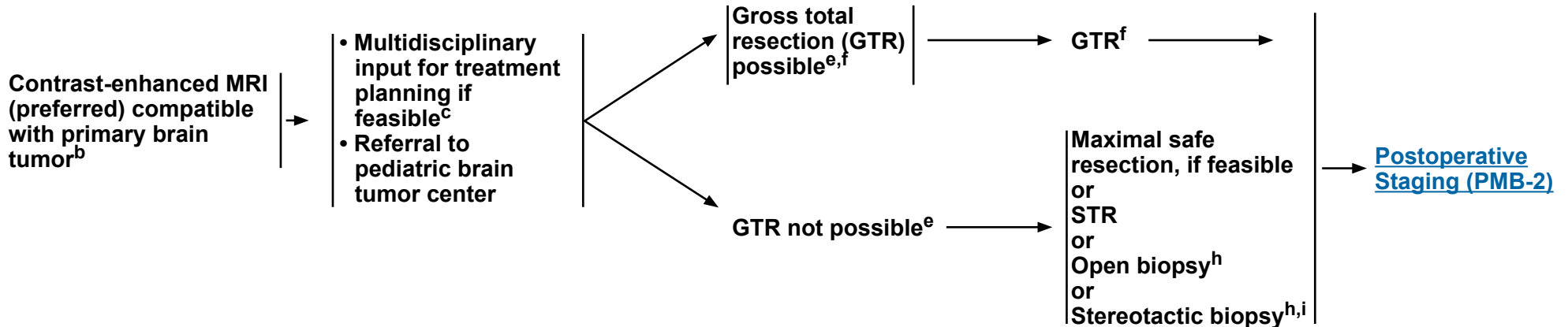

^a [Principles of Neuroimaging \(PMB-A\)](#).

^b Preoperative MRI (with and without gadolinium) should be obtained to avoid confusion with blood byproducts or postoperative changes. Brain and spine MRI with and without gadolinium is the recommended imaging modality for staging and response evaluation. Rapid sequence MRI is not a substitute for a full brain and spine MRI when staging or assessing for response evaluation. CT is not recommended for staging and response evaluation unless in the very rare cases where MRI is not feasible.

^c Consider a multidisciplinary review in treatment planning, before surgery, and once pathology is available.

^d [Principles of Neuropathology \(PMB-B\)](#).

^e Endoscopic third ventriculostomy (ETV) or Pplacement of ventriculoperitoneal (VP) shunt for management of hydrocephalus is acceptable if needed.

^f Initial surgery should be performed with the goal of GTR while minimizing neurologic deficits incurred from surgery. Near total resection (NTR) ($\leq 1.5 \text{ cm}^2$ residual) is acceptable in some settings. Less than NTR is also acceptable after review postoperatively by a multidisciplinary team.

^g [Principles of Surgery \(PMB-C\)](#).

^h Strongly recommend referring patient to a pediatric brain tumor center to be evaluated for possible further, more complete surgical resection.

ⁱ Stereotactic biopsy may be considered only if patient had gross leptomeningeal disease and no detectable primary site.

Note: All recommendations are category 2A unless otherwise indicated.

Clinical Trials: NCCN believes that the best management of any patient with cancer is in a clinical trial. Participation in clinical trials is especially encouraged.



NCCN Guidelines Version 1.2024

Pediatric Medulloblastoma: Children and Adolescents



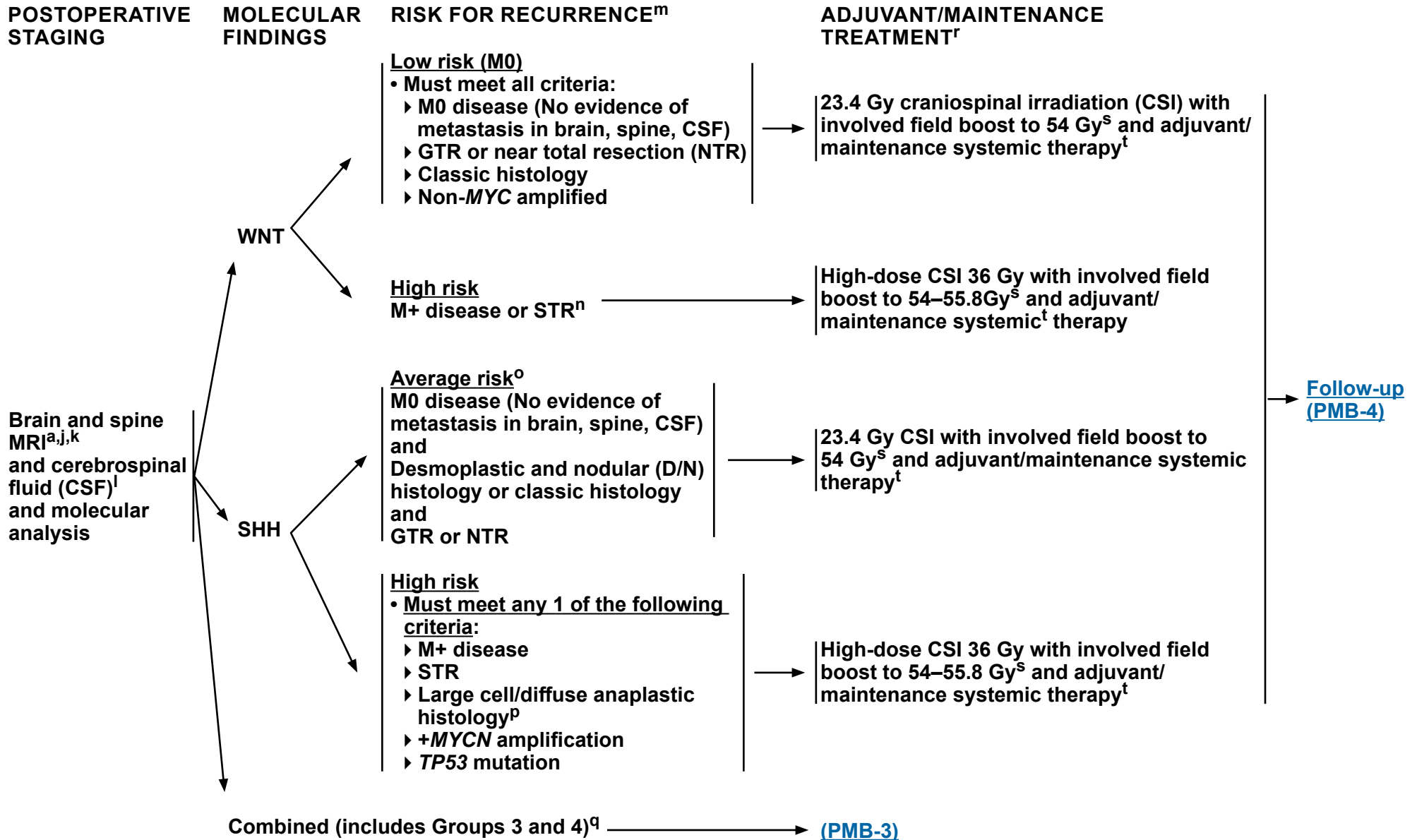

Note: All recommendations are category 2A unless otherwise indicated.
Clinical Trials: NCCN believes that the best management of any patient with cancer is in a clinical trial. Participation in clinical trials is especially encouraged.

[Footnotes on PMB-2A](#)



FOOTNOTES FOR [PMB-2](#)

^a [Principles of Neuroimaging \(PMB-A\)](#).

^j Brain and spine MRI should be provided together to reduce anesthesia exposure. Diagnostic brain and spine MRI should be done for staging preoperatively.

Postoperative imaging is required for the brain only and is ideally obtained within the first 24-72 hours (within 24 hours preferred).

^k If spine MRI is not done prior to surgery, imaging should wait 10–14 days postoperatively to get an accurate diagnostic spine MRI for staging but preoperative spine MRI is strongly recommended.

^l Lumbar puncture for CSF studies should be done ≥ 10 days postoperatively and before adjuvant treatment.

^m Risk stratification in medulloblastoma is critical to treatment strategy.

ⁿ It is unclear whether having an STR alone is a high-risk factor for recurrence for WNT medulloblastoma. These patients may be considered average risk with further evidence.

^o Higher risk because of molecular pathology should be treated with higher dose of RT and chemotherapy for higher risk.

^p It is unclear whether large cell/anaplastic histology alone is a high-risk factor for recurrence.

^q Historically, Groups 3 and 4 were combined and collectively referred to as “Non-WNT/non-SHH” medulloblastoma.

^r Radiation is not recommended for patients <3 years of age, but radiation-avoiding strategies may be used for patients >3 years of age per the treating physician’s discretion; this Guideline is for children receiving “radiation inclusive” treatment strategies.

^s [Principles of Radiation Therapy \(PMB-D\)](#).

^t [Principles of Systemic Therapy \(PMB-E\)](#).

Note: All recommendations are category 2A unless otherwise indicated.

Clinical Trials: NCCN believes that the best management of any patient with cancer is in a clinical trial. Participation in clinical trials is especially encouraged.



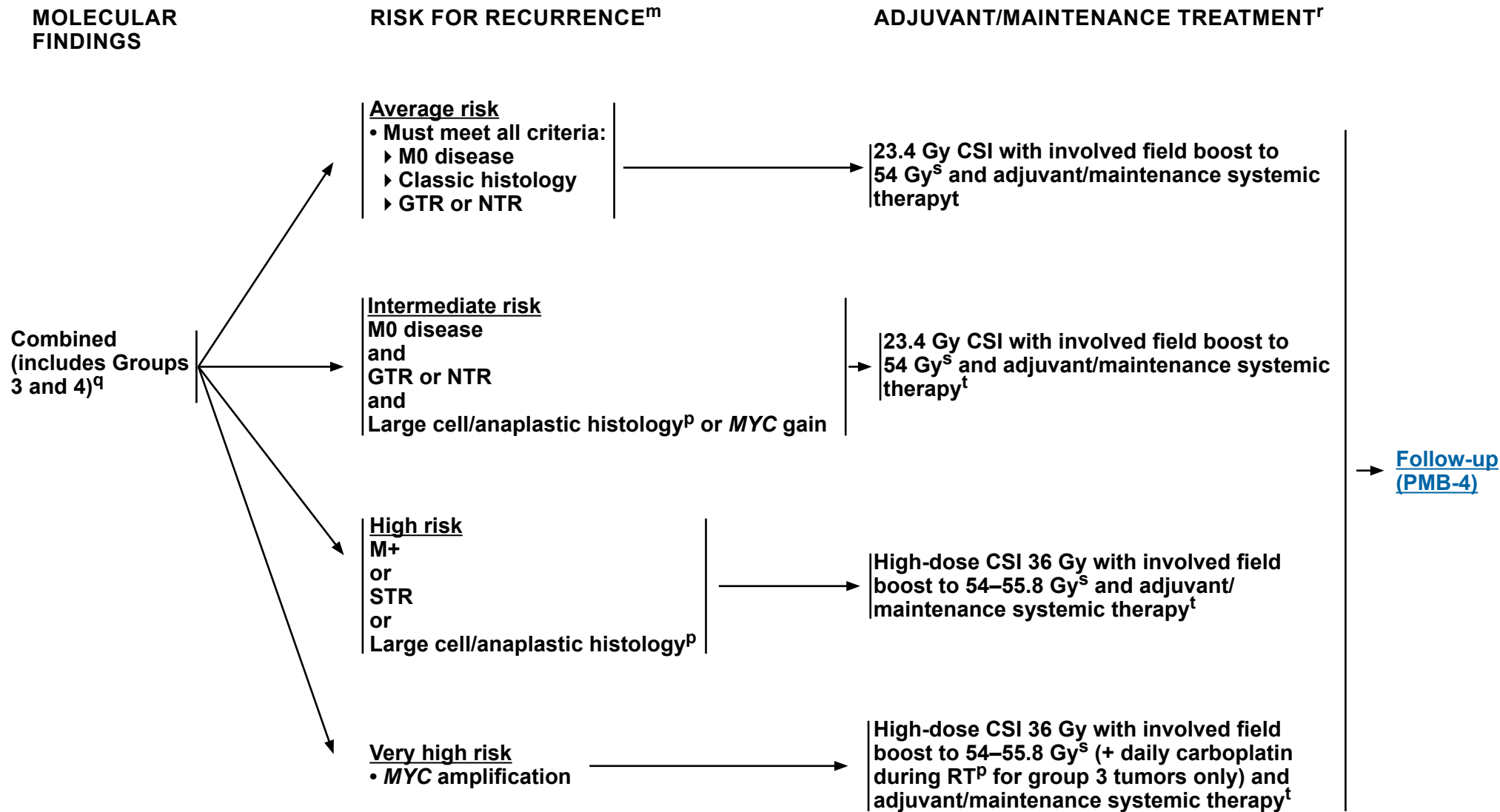

[Footnotes on PMB-3A](#)

Note: All recommendations are category 2A unless otherwise indicated.
Clinical Trials: NCCN believes that the best management of any patient with cancer is in a clinical trial. Participation in clinical trials is especially encouraged.





FOOTNOTES FOR [PMB-3](#)

^m Risk stratification in medulloblastoma is critical to treatment strategy.

^p It is unclear whether large cell/anaplastic histology alone is a high-risk factor for recurrence.

^q Historically, Groups 3 and 4 were combined and collectively referred to as "Non-WNT/non-SHH" medulloblastoma.

^r Radiation is not recommended for patients <3 years of age, but radiation-avoiding strategies may be used for patients >3 years of age per the treating physician's discretion; this Guideline is for children receiving "radiation inclusive" treatment strategies.

^s [Principles of Radiation Therapy \(PMB-D\)](#).

^t [Principles of Systemic Therapy \(PMB-E\)](#).

Note: All recommendations are category 2A unless otherwise indicated.

Clinical Trials: NCCN believes that the best management of any patient with cancer is in a clinical trial. Participation in clinical trials is especially encouraged.





FOLLOW-UP/SURVEILLANCE^u

Low or average risk or intermediate risk for medulloblastoma (after completion of adjuvant/maintenance treatment)

- History and physical (H&P)
 - ▶ every 3–4 months for 2 years,
 - ▶ then every 6 months for 3 years,
 - ▶ then as clinically indicated
- Brain MRI
 - ▶ every 3–4 months for 2 years,
 - ▶ then every 6 months for 3 years,
 - ▶ then as clinically indicated
- Spine MRI
 - ▶ every 6 months for 2 years,
 - ▶ then as clinically indicated
- CSF
 - ▶ every 6 months for 2 years,
 - ▶ then as clinically indicated
- Complete blood count (CBC)
 - ▶ every 3–4 months for 2 years,
 - ▶ then every 6 months for 3 years,
 - ▶ then as clinically indicated
- Endocrine tests
 - ▶ annually for 5 years, then as clinically indicated
- Hearing test
 - ▶ every year for 5 years, then as clinically indicated
- Ophthalmic evaluation (assessment for vision, dry eye, and cataracts)
 - ▶ every year for 5 years, then as clinically indicated
- Neurocognitive testing
 - ▶ at 1 year,
 - ▶ then at 3 years,
 - ▶ then at 5 years,
 - ▶ then as clinically indicated
- Annual skin exam

High risk or very high risk for medulloblastoma^u (after completion of adjuvant/maintenance treatment)

- H&P
 - ▶ every 3–4 months for 2 years,
 - ▶ then every 6 months for 3 years,
 - ▶ then as clinically indicated
- Brain MRI
 - ▶ every 3–4 months for 2 years,
 - ▶ then every 6 months for 3 years,
 - ▶ then as clinically indicated
- Spine MRI
 - ▶ every 3–4 months for 2 years,
 - ▶ then every year for 3 years,
 - ▶ then as clinically indicated
- CSF
 - ▶ every 3–4 months for 2 years,
 - ▶ then as clinically indicated
- CBC
 - ▶ every 3–4 months for 2 years,
 - ▶ then every 6 months for 3 years,
 - ▶ then as clinically indicated
- Endocrine tests
 - ▶ annually for 5 years, then as clinically indicated
- Hearing test
 - ▶ every year for 5 years, then as clinically indicated
- Ophthalmic evaluation (assessment for vision, dry eye, and cataracts)
 - ▶ every year for 5 years, then as clinically indicated
- Neurocognitive testing
 - ▶ at 1 year,
 - ▶ then at 3 years,
 - ▶ then 5 years,
 - ▶ then as clinically indicated
- Annual skin exam

→ Recurrent disease or progressive disease (PMB-5)

^u After 5 years, consider following the Children's Oncology Group (COG): [Long-Term Follow-Up Guidelines for Survivors of Childhood, Adolescent, and Young Adult Cancers](#).

Note: All recommendations are category 2A unless otherwise indicated.
Clinical Trials: NCCN believes that the best management of any patient with cancer is in a clinical trial. Participation in clinical trials is especially encouraged.





NCCN Guidelines Version 1.2024

Pediatric Medulloblastoma: Children and Adolescents

CLINICAL STAGING

SURGERY^g

TREATMENT FOR RECURRENCE



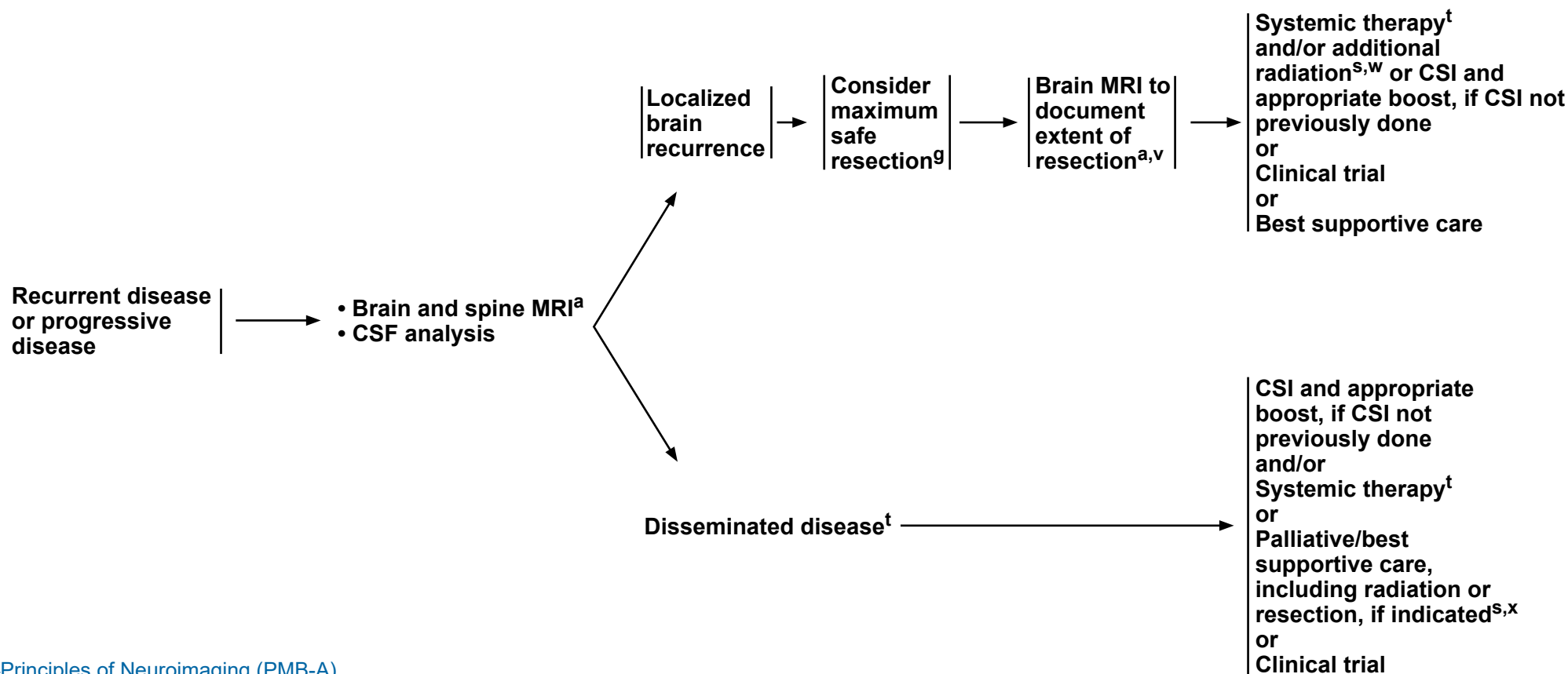

^a [Principles of Neuroimaging \(PMB-A\)](#).

^g [Principles of Surgery \(PMB-C\)](#).

^s [Principles of Radiation Therapy \(PMB-D\)](#).

^t [Principles of Systemic Therapy \(PMB-E\)](#).

^v Postoperative follow-up is ideally between 24–48 hours after surgery.

^w Multidisciplinary consult is needed to determine if radiation is recommended. Radiation may be considered for palliation or treatment for recurrence.

^x Consider resection for palliation of symptoms where indicated.

Note: All recommendations are category 2A unless otherwise indicated.

Clinical Trials: NCCN believes that the best management of any patient with cancer is in a clinical trial. Participation in clinical trials is especially encouraged.





PRINCIPLES OF NEUROIMAGING^a

Conventional MRI is recommended for tumor diagnosis, surgical guidance, and therapeutic monitoring. It may be complemented by advanced neuroimaging techniques such as MR perfusion imaging, MR spectroscopy, a PET to enhance diagnostic capability, differentiate radiation necrosis from active neoplasm, and guide biopsy. Baseline imaging of the brain and spine is recommended before treatment; MRI is especially recommended for accurate staging for medulloblastoma. Imaging is always recommended to investigate the etiology of emergent signs and symptoms. The following pages list imaging modalities available and used in neuro-oncology to make treatment decisions.

^a Some imaging modalities or techniques may not be available at all institutions.

Note: All recommendations are category 2A unless otherwise indicated.

Clinical Trials: NCCN believes that the best management of any patient with cancer is in a clinical trial. Participation in clinical trials is especially encouraged.

[Continued
References](#)

**PMB-A
1 OF 4**

**PRINCIPLES OF NEUROIMAGING^a****MRI¹⁻⁴ of the Brain and/or Spine (entire neural axis) (with and without IV contrast)**

- **Benefits:** excellent soft tissue contrast and depiction of neoplasms through a combination of standard, universally available pulse sequences; able to demonstrate characteristic imaging appearance of pediatric medulloblastoma to facilitate diagnosis and evaluate for metastatic disease; and confers no ionizing radiation.
- **Limitations:** Relatively long examinations and sensitive to patient motion, so younger children generally require deep sedation/anesthesia; implanted metallic devices can cause significant artifact; some implants are unsafe in MRI environment.
- Pediatric medulloblastoma typically presents as large, heterogeneous, posterior fossa mass that occupies either the fourth ventricle or cerebellar hemisphere. The mass characteristically demonstrates reduced diffusion due to high cellularity. Most cases demonstrate heterogeneous cyst formation or necrosis, with heterogeneous and variable enhancement. In the spine, medulloblastoma can demonstrate leptomeningeal dissemination.^{5,6}
- Brain and spine MRI with and without gadolinium is the recommended imaging modality for initial staging and response evaluation for medulloblastoma.
- Rapid sequence MRI is not a substitute for a full brain and spine MRI when staging or assessing for response evaluation for medulloblastoma.
- CT is not recommended for staging and response evaluation for medulloblastoma unless in the very rare cases where MRI is not feasible.
- Basic MRI sequences of the brain should include: T2/FLAIR, DWI, GRE or SWI, T1-weighted images pre-contrast, as well as T1-weighted images in two planes post-contrast (one of which would ideally be acquired as a 3D sequence).^{7,8}
 - ▶ These should be utilized for initial preliminary diagnostic evaluation and immediate postoperative follow-up (ideally within 24–48 hours post-op, if clinically feasible) to facilitate comparison of disease burden (measurable and non-measurable disease) on initial exam and extent of resection on the immediate postoperative scan.
 - ▶ 2D acquisitions should be ≤4-mm slices; 3D acquisitions should be nearly isotropic.
 - ▶ T1 post-contrast sequences should be obtained as either 3D T1-weighted GRE or TSE acquisitions for planar reconstructions and/or volumetric analysis of tumors.
- Basic MRI imaging of the spine is designed to evaluate for leptomeningeal disease and should include sagittal T2-W images, and post-contrast sagittal and axial T1-weighted images of the entire spine. Additional sequences such as high-resolution heavily T2-weighted images, 3D bSSFP sequence (CISS/FIESTA-C), and/or DWI may be helpful and should also be obtained when feasible.⁸
 - ▶ These sequences should be utilized to evaluate for leptomeningeal spread of neoplasm.
 - ▶ Sagittal slices should be ≤3 mm and axial slices may be 3- to 4-mm slices in thickness.
 - ▶ Preoperative spine imaging should be performed at the time of brain imaging, because many children require sedation to tolerate the exam and to prevent potential confusion for blood products in the spinal canal in the postoperative setting.
 - ▶ Postoperative spine MRIs should be delayed to occur at least 10–14 days postoperatively, if evaluating for leptomeningeal spread of neoplasm to avoid confusion with blood products.
- For MRI contrast, Group II GBCAs are recommended for use given the potential of higher gadolinium retention with linear GBCAs.⁷
- Follow-up studies of the brain and spine should be performed at intervals defined by the treatment algorithms. More frequent imaging may be necessary if indicated by the treating physician in the event of clinical deterioration or evolving imaging findings that are concerning for recurrent or residual disease.
 - ▶ Longitudinal follow-up studies may be complemented by MR perfusion or MR spectroscopy, if those techniques are available, to assess response to therapy or to evaluate for progression, pseudoprogression, or radiation necrosis.

^a Some imaging modalities or techniques may not be available at all institutions.

Note: All recommendations are category 2A unless otherwise indicated.

Clinical Trials: NCCN believes that the best management of any patient with cancer is in a clinical trial. Participation in clinical trials is especially encouraged.

[Continued](#)
[References](#)

PMB-A
2 OF 4



**PRINCIPLES OF NEUROIMAGING^a****CT of the Brain (with contrast or with and without contrast):**

- Can be used for rapid assessment in the acute setting and for the evaluation of acute intracranial hemorrhage, ventriculomegaly, and shunt-related complications.
- Recommended in those patients in whom an MRI is not available or contraindicated because of unsafe implants or foreign bodies.
- Noncontrast CT is sufficient to rule out acute intracranial abnormality. Patients should subsequently undergo MRI unless contraindicated or not available. In those cases, CT with contrast may be obtained to evaluate the mass, understanding it has limited sensitivity compared to MRI.⁷
- Benefits: shorter acquisition time; generally no sedation is needed; ideal in acutely emergent or immediate postoperative settings; sensitive to acute blood products and calcium.
- Limitations: ionizing radiation; limited soft tissue contrast; limited evaluation of metastatic disease, metal causes streak artifact, which limits evaluation.

MR Perfusion:^{7,9-11} Measures cerebral blood volume and/or cerebral blood flow in neoplasms; choice of various techniques (DSC vs. DCE vs. ASL perfusion) will depend upon user availability and preference.

- May be helpful for grading neoplasms, assessing response to therapy, identifying malignant degeneration and pseudoprogression, distinguishing radiation necrosis from recurrent neoplasm, and choosing biopsy site.
- Limitations: reliability degraded by adjacent metal, blood products, air, and bone/soft tissue interface; poor signal to noise (ASL imaging) and other general limitations of MRI are as previously listed.

MR Spectroscopy:^{7,11,12} Assess metabolites of neoplasms (choice of single voxel vs. multivoxel spectroscopy will depend on user preference and availability).

- May be helpful for grading neoplasms, assessing response to therapy, identifying malignant degeneration and pseudoprogression, distinguishing radiation necrosis from recurrent neoplasm, and choosing biopsy site.
- Limitations: complex acquisition technique and post-processing that benefits from expertise; long acquisition times; reliability degraded by adjacent metal, blood products, and bone/soft tissue/air interfaces.

PET Studies: Assess brain tissue metabolism with radiopharmaceuticals.

- May be useful in differentiating between neoplasm and radiation necrosis, tumor grading, or identifying more aggressive focus for biopsy. In some studies, intensity of fluorodeoxyglucose (FDG)-PET uptake has been correlated with prognosis and survival in medulloblastoma.^{13,14}
- Limitations: limited spatial resolution compared to brain CT and MRI; heterogenous availability of radioisotopes; additional radiation exposure.

Supplemental Imaging for Preoperative Planning:

- Isotropic volumetric MRI to accurately localize the neoplasms by coregistering the data with intraoperative guidance software; often complemented with isotropic CT studies to improve localization.⁷
- Functional MRI studies can be used to depict spatial relationships between eloquent cortex (eg, regions of the brain primarily responsible for speech, vision, and motor and sensory function) and the neoplasms to serve as a road map and promote safe resections.⁷
- DTI with tractography may also be used to localize major white matter tracts underlying the eloquent cortex that could also compromise vital functions if injured during surgery.⁷
- Different deep learning and artificial intelligence (AI) techniques for imaging that assist in identifying different pediatric medulloblastoma types are still at an early stage. There's a possibility of enhancing the classification of medulloblastoma subtypes by merging data from textured images and the original histopathologic images. This evaluation that combines radiology and genomics could become significant in the coming times.¹⁵

^a Some imaging modalities or techniques may not be available at all institutions.

Note: All recommendations are category 2A unless otherwise indicated.

Clinical Trials: NCCN believes that the best management of any patient with cancer is in a clinical trial. Participation in clinical trials is especially encouraged.

References

**PRINCIPLES OF NEUROIMAGING
REFERENCES**

- ¹ Erker C, Tamrazi B, Poussaint TY, et al. Response assessment in paediatric high-grade glioma: recommendations from the Response Assessment in Pediatric Neuro-Oncology (RAPNO) working group. *Lancet Oncol* 2020;21:e317-e329.
- ² Cooney TM, Cohen KJ, Guimaraes CV, et al. Response assessment in diffuse intrinsic pontine glioma: recommendations from the Response Assessment in Pediatric Neuro-Oncology (RAPNO) working group. *Lancet Oncol* 2020;21:e330-e336.
- ³ Jaspan T, Morgan PS, Warmuth-Metz M, et al. Response assessment in pediatric neuro-oncology: Implementation and expansion of the RANO criteria in a randomized phase II trial of pediatric patients with newly diagnosed high-grade gliomas. *AJNR Am J Neuroradiol* 2016;37:1581-1587.
- ⁴ Ellingson BM, Bendszus M, Boxerman J, et al. Consensus recommendations for a standardized brain tumor imaging protocol in clinical trials. *Neuro Oncol* 2015;17:1188-1198.
- ⁵ Dangouloff-Ros V, Varlet P, Levy R, et al. Imaging features of medulloblastoma: Conventional imaging, diffusion-weighted imaging, perfusion-weighted imaging, and spectroscopy: From general features to subtypes and characteristics. *Neurochirurgie* 2021;67:6-13.
- ⁶ Reddy N, Ellison DW, Soares BP, et al. Pediatric posterior fossa medulloblastoma: The role of diffusion imaging in identifying molecular groups. *J Neuroimaging* 2020;30:503-511.
- ⁷ Jaju A, Li Y, Dahmouh H, et al. Imaging of pediatric brain tumors: A COG Diagnostic Imaging Committee/SPR Oncology Committee/ASPNR White Paper. *Pediatr Blood Cancer* 2023;70 Suppl 4:e30147.
- ⁸ Rogers SN, Udayasankar U, Pruthi S, et al. Imaging of pediatric spine and spinal cord tumors: A COG Diagnostic Imaging Committee/SPR Oncology Committee/ASPNR White Paper. *Pediatr Blood Cancer* 2023;70 Suppl 4:e30150.
- ⁹ Wan B, Wang S, Tu M, et al. The diagnostic performance of perfusion MRI for differentiating glioma recurrence from pseudoprogression: A meta-analysis. *Medicine (Baltimore)* 2017;96:e6333.
- ¹⁰ Barajas RF Jr, Chang JS, Segal MR, et al. Differentiation of recurrent glioblastoma multiforme from radiation necrosis after external beam radiation therapy with dynamic susceptibility-weighted contrast-enhanced perfusion MR imaging. *Radiology* 2009;253:486-496.
- ¹¹ van Dijken BRJ, van Laar PJ, Holtman GA, van der Hoorn A. Diagnostic accuracy of magnetic resonance imaging techniques for treatment response evaluation in patients with high-grade glioma, a systematic review and meta-analysis. *Eur Radiol* 2017;27:4129-4144.
- ¹² Zhang H, Ma L, Wang Q, et al. Role of magnetic resonance spectroscopy for the differentiation of recurrent glioma from radiation necrosis: a systematic review and meta-analysis. *Eur J Radiol* 2014;83:2181-2189.
- ¹³ Gururangan S, Hwang E, Herndon JE II, et al. [18F]fluorodeoxyglucose-positron emission tomography in patients with medulloblastoma. *Neurosurgery*. 2004;55:1280-1288; discussion 1288-1289.
- ¹⁴ Tripathi M, Jain N, Jaimini A, et al. Demonstration of diffuse leptomeningeal metastasis in a treated case of medulloblastoma with F-18 FDG PET/CT. *Clin Nucl Med* 2009;34:530-532.
- ¹⁵ Zhang M, Wong SW, Wright J et al. MRI radiogenomics of pediatric medulloblastoma: A multicenter study. *Radiology* 2022;304:406-416.

Note: All recommendations are category 2A unless otherwise indicated.**Clinical Trials: NCCN believes that the best management of any patient with cancer is in a clinical trial. Participation in clinical trials is especially encouraged.**

**PRINCIPLES OF NEUROPATHOLOGY¹⁻²⁰**

- Medulloblastoma arises in posterior fossa, generally cerebellum, and predominantly occurs within pediatric populations.
- All types of medulloblastomas are embryonal tumors, histologically composed of small, poorly differentiated cells with a high nuclear: cytoplasmic ratio, high levels of mitotic activity, and prominent apoptosis.
- All medulloblastomas are CNS WHO grade 4; however, some molecular groups and subgroups of medulloblastoma show a very good response to current therapeutic regimens and a high rate of cure.
- Medulloblastoma is now fundamentally categorized by molecular group based on 2021 CNS WHO Classification (5th edition). However, morphologic patterns with clinicopathologic utility remain critical to recognize as they correlate well with molecular subtypes and may therefore predict molecular group(s) before molecular data are available, as well as support molecular characterization. To this end, IHC analysis is also of great utility, especially as these stains provide rapid screening for specific genetic alterations (eg, beta-catenin, p53, INI-1/SMARCB1). Integration of morphologic, IHC, and molecular data is always required.
- Currently, five medulloblastoma molecular groups are recognized (2021 CNS WHO Classification, 5th edition):
 - ▶ WNT-activated
 - ▶ SHH-activated, TP53-wild-type,
 - ▶ SHH-activated, TP53-mutant,
 - ▶ Group 3,
 - ▶ Group 4
- Historically, Group 3 and Group 4 were often collectively referred to as “non-WNT/non-SHH medulloblastomas.” DNA methylation profiling supports the existence of eight robust non-WNT/non-SHH subgroups; among these are high-risk DNA methylation patterns associated with a poor prognosis.
- Exceptional cases of medulloblastomas that do not classify precisely with a known group based on molecular profiling, and may thereby receive a diagnosis of “medulloblastoma, not elsewhere classified (NEC).” Examples include medulloblastomas with both WNT-activating and SHH-activating mutations that do not match well with a known methylation profile, medulloblastomas without driver mutations characteristic of a group that do not match a known methylation profile, and others. Though the expected prognoses of such tumors may be unclear, histology and molecular markers, including presence or absence of those associated with more aggressive behavior, may be suggestive.
- Per the 2021 CNS WHO Classification, DNA methylation profiling is recommended for determining medulloblastoma group or subgroup status^a; however, the findings should always be interpreted in conjunction with genetic profiling (TP53 mutation, MYC/MYCN amplification, and germline testing for cancer predisposition syndromes), as well as histologic and IHC parameters. IHC for beta-catenin may be particularly helpful to demonstrate WNT-pathway activation in patients with low-risk, WNT-activated medulloblastoma.
- Timely molecular testing is important for diagnosis.
- Germline testing and genetic counseling is recommended.

^a Additional methods used for assigning molecular group include IHC, RNA-based gene expression profiling, and additional methylation-based analyses among others.

Note: All recommendations are category 2A unless otherwise indicated.

Clinical Trials: NCCN believes that the best management of any patient with cancer is in a clinical trial. Participation in clinical trials is especially encouraged.

Continued

PMB-B
1 OF 3



**PRINCIPLES OF NEUROPATHOLOGY¹⁻²⁰**

A summary of the recognized molecular groups is as follows:

WNT-activated

- Most common in children ages 7–14 years, also affects adult population
- 10% of medulloblastomas
- Classic histology
- Prognosis: Overall survival close to 100% in children
- Characterized by WNT pathway activation
 - ▶ *CTNNB1* mutation (90%)
- Germline mutations uncommon, but rare germline *CMMRD* and *APC* mutations

SHH-activated, TP53-wildtype

- Bimodal age distribution, infants and adults
- 20% of medulloblastomas
- D/N histology exclusive to SHH group, but classic histology also encountered
- Prognosis: intermediate; however, highly variable; overall >80% survival rate in absence of high-risk features (ie, metastatic disease, *MYCN* amplification)
- Frequent genetic mutations: *PTCH1*, *SUFU*, *SMO*, *MLL2*, *MYCN*, *LDB1*, *GLI1*
- *MYCN* amplification independently associated with a poor prognosis in non-infant children and adolescents
- Germline mutations common, frequently inactivating mutations in *PTCH1* (Gorlin syndrome)

SHH-activated, TP53-mutant

- Most common in children aged 4–17 years
- 10%–15% of SHH-activated medulloblastomas
- Large cell/anaplastic histology common
- Prognosis: 5-year overall survival of approximately 40%
- In non-infant children and adolescents with SHH-activated medulloblastoma, *TP53* mutation and *MYCN* amplification are associated with each other and with a very poor outcome worse than that of *TP53* mutation alone
- Defining molecular alterations are as those in SHH-activated, *TP53*-wild-type above; however, must definitionally co-occur with *TP53* mutation
- DNA methylation or transcriptome profiling demonstrate at least 4 provisional molecular subgroups among SHH-activated medulloblastomas (SHH-1, SHH-2, SHH-3, SHH-4); SHH-activated and *TP53*-mutant medulloblastomas frequently belong to subgroup SHH-3
- >50% germline rather than somatic *TP53* alterations (Li-Fraumeni syndrome)

Group 3^b

- Higher proportion in infants (40%), rare in adults
- 25% of medulloblastomas
- Mostly classic histology; however, most tumors with large cell/anaplastic histology are Group 3
- Prognosis: 20%–30% 5-year survival, high tendency of metastases (45%)
- *MYC* amplification, high genomic instability, and isodentric 17q
- Generally not associated with germline mutations

Group 4^b

- Peak incidence 5–15 years of age, 20%–25% of adult patients
- Largest subgroup (35% overall)
- Mostly classic histology
- Prognosis: intermediate, overall survival 75%–90%
- Amplifications in *MYCN* and *CDK6*, *isodentric 17q*
- Generally not associated with germline mutations

^b Group 3 and Group 4 are often collectively referred to as “non-WNT/non-SHH medulloblastomas.” DNA methylation profiling supports the existence of eight robust non-WNT/non-SHH subgroups; among these are high-risk DNA methylation patterns associated with a poor prognosis.

Note: All recommendations are category 2A unless otherwise indicated.

Clinical Trials: NCCN believes that the best management of any patient with cancer is in a clinical trial. Participation in clinical trials is especially encouraged.

References

**PRINCIPLES OF NEUROPATHOLOGY¹⁻²⁰**

- ¹ Medulloblastoma. Wesseling P, Pfister SM, Ellison DW et al. In: WHO Classification of Tumours Editorial Board. Central nervous system tumours [Internet]. Lyon (France): International Agency for Research on Cancer; 2021. (WHO classification of tumours series, 5th ed.; vol. 6). Available from: <https://tumourclassification.iarc.who.int/chapters/45>.
- ² Cavalli FMG, Remke M, Rampasek L, et al. Intertumoral heterogeneity within medulloblastoma subgroups. *Cancer Cell* 2017;31:737-754.e6.
- ³ Clifford SC, Lusher ME, Lindsey JC, et al. Wnt/Wingless pathway activation and chromosome 6 loss characterize a distinct molecular sub-group of medulloblastomas associated with a favorable prognosis. *Cell Cycle* 2006;5:2666-2670.
- ⁴ Ellison DW, Dalton J, Kocak M, et al. Medulloblastoma: clinicopathological correlates of SHH, WNT, and non-SHH/WNT molecular subgroups. *Acta Neuropathol* 2011;121:381-396.
- ⁵ Ellison DW, Kocak M, Dalton J, et al. Definition of disease-risk stratification groups in childhood medulloblastoma using combined clinical, pathologic, and molecular variables. *J Clin Oncol* 2011;29:1400-1407.
- ⁶ Kool M, Korshunov A, Remke M, et al. Molecular subgroups of medulloblastoma: an international meta-analysis of transcriptome, genetic aberrations, and clinical data of WNT, SHH, Group 3, and Group 4 medulloblastomas. *Acta Neuropathol* 2012;123:473-484.
- ⁷ Kool M, Jones DT, Jäger N, et al. ICGC PedBrain Tumor Project. Genome sequencing of SHH medulloblastoma predicts genotype-related response to smoothed inhibition. *Cancer Cell* 2014;25:393-405.
- ⁸ Korshunov A, Sahm F, Okonechnikov K, et al. Desmoplastic/nodular medulloblastomas (DNMB) and medulloblastomas with extensive nodularity (MBEN) disclose similar epigenetic signatures but different transcriptional profiles. *Acta Neuropathol* 2019;137:1003-1015.
- ⁹ Louis DN, Perry A, Burger P. International Society Of Neuropathology--Haarlem. International Society Of Neuropathology--Haarlem consensus guidelines for nervous system tumor classification and grading. *Brain Pathol* 2014;24:429-435.
- ¹⁰ Northcott PA, Shih DJ, Remke M, et al. Rapid, reliable, and reproducible molecular sub-grouping of clinical medulloblastoma samples. *Acta Neuropathol* 2012;123:615-626.
- ¹¹ Northcott PA, Buchhalter I, Morrissy AS, et al. The whole-genome landscape of medulloblastoma subtypes. *Nature* 2017;547:311-317.
- ¹² Robinson G, Parker M, Kranenburg TA, et al. Novel mutations target distinct subgroups of medulloblastoma. *Nature* 2012;488:43-48.
- ¹³ Schwalbe EC, Lindsey JC, Nakjang S, et al. Novel molecular subgroups for clinical classification and outcome prediction in childhood medulloblastoma: a cohort study. *Lancet Oncol* 2017;18:958-971.
- ¹⁴ Tabori U, Baskin B, Shago M, et al. Universal poor survival in children with medulloblastoma harboring somatic TP53 mutations. *J Clin Oncol* 2010;28:1345-1350.
- ¹⁵ Taylor MD, Northcott PA, Korshunov A, et al. Molecular subgroups of medulloblastoma: the current consensus. *Acta Neuropathol* 2012;123:465-472.
- ¹⁶ Waszak SM, Northcott PA, Buchhalter I, et al. Spectrum and prevalence of genetic predisposition in medulloblastoma: a retrospective genetic study and prospective validation in a clinical trial cohort. *Lancet Oncol* 2018;19:785-798.
- ¹⁷ Zhukova N, Ramaswamy V, Remke M, et al. Subgroup-specific prognostic implications of TP53 mutation in medulloblastoma. *J Clin Oncol* 2013;31:2927-2935.
- ¹⁸ Northcott PA, Korshunov A, Witt H, et al. Medulloblastoma comprises four distinct molecular variants. *J Clin Oncol* 2011;29:1408-1414.
- ¹⁹ Orr BA. Pathology, diagnostics, and classification of medulloblastoma. *Brain Pathol* 2020;30:664-678.
- ²⁰ Cotter JA, Hawkins C. Medulloblastoma: WHO 2021 and Beyond. *Pediatr Dev Pathol* 2022;25:23-33.

Note: All recommendations are category 2A unless otherwise indicated.**Clinical Trials: NCCN believes that the best management of any patient with cancer is in a clinical trial. Participation in clinical trials is especially encouraged.**

**PRINCIPLES OF SURGERY¹⁻⁷****General Principles**

- There is general consensus that maximal safe surgical resection should be the routine initial treatment to relieve presenting symptoms, establish diagnosis, and maximize local control. Even when viewed by molecular subtype, GTR and NTR (≤ 1.5 cm² residual) produce roughly equivalent overall survival.
- Surgical management of obstructive hydrocephalus must be considered alongside relief of local mass effect and diagnostic considerations. Adjuvant treatment initiation should not be delayed, once surgical wound healing, hydrocephalus, and brainstem/cranial nerve dysfunction affecting airway protection are adequately addressed. Early physical therapy, occupational therapy, and speech therapy intervention are recommended for cases of posterior fossa syndrome, cerebellar ataxia, or brainstem dysfunction.

Preoperative Assessment

- Treat emergent situations prior to further investigative studies or interventions.
- Provide medical management to temporarily relieve local mass effect (ie, corticosteroids), focal neurologic deficits, or seizure (ie, anti-epileptics).
- Avoid medications that may alter the patient's neurologic examination (eg, narcotics) or increase surgical risks (eg, anticoagulants).
- Patients should undergo gadolinium-enhanced MRI of the full neural axis, preferably before surgery.

Surgical Procedure

- Alleviate symptoms related to local mass effect to increase survival
- Obtain adequate tissue for histopathologic diagnosis and molecular genetic characterization.
- The goal of extent-of-resection should be GTR or at least NTR (≤ 1.5 cm² residual), if feasible in the context of minimizing postoperative neurologic deficits.
- Second-look surgery is recommended for patients with resectable residual disease.
- Re-resection at the time of recurrence may confer overall survival benefit in the setting of a single, focal posterior fossa recurrence.
- Biopsy of recurrent disease may identify actionable molecular findings, or rarely, a secondary malignancy.

Postoperative Management

- Monitor for signs and symptoms of increased intracranial pressure. Either ventriculoperitoneal (VP) shunt or endoscopic third ventriculostomy (ETV) are acceptable CSF diversion techniques.⁸
- Lumbar puncture for CSF studies should be done ≥ 10 days postoperatively and before adjuvant treatment.
- Early consultation with radiation oncology and neurooncology is recommended.
- Early physical therapy, occupational therapy, and speech therapy intervention are recommended in cases of posterior fossa syndrome, cerebellar ataxia, or brainstem dysfunction.
- Consider referral to a child life social worker for family/patient support.

Note: All recommendations are category 2A unless otherwise indicated.

Clinical Trials: NCCN believes that the best management of any patient with cancer is in a clinical trial. Participation in clinical trials is especially encouraged.

References



PRINCIPLES OF SURGERY REFERENCES

- ¹ Louis DN, Perry A, Wesseling P, et al. The 2021 WHO Classification of Tumors of the Central Nervous System: A summary. *Neuro Oncol* 2021;23:1231-1251.
- ² Rutkowski S, von Hoff K, Emser A, et al. Survival and prognostic factors of early childhood medulloblastoma: An international meta-analysis. *J Clin Oncol* 2010;28:4961-4968.
- ³ Schwalbe EC, Lindsey JC, Nakjang S, et al. Novel molecular subgroups for clinical classification and outcome prediction in childhood medulloblastoma: A cohort study. *Lancet Oncol* 2017;18:958-971.
- ⁴ Thompson EM, Hielscher T, Bouffet E, et al. Prognostic value of medulloblastoma extent of resection after accounting for molecular subgroup: A retrospective integrated clinical and molecular analysis. *Lancet Oncol* 2016;17:484-495. Erratum in: *Lancet Oncol* 2022;23:e59.
- ⁵ Ellison DW, Dalton J, Kocak M, et al. Medulloblastoma: Clinicopathological correlates of SHH, WNT, and non-SHH/WNT molecular subgroups. *Acta Neuropathol* 2011;121:381-396.
- ⁶ Albright AL, Wisoff JH, Zeltzer PM, et al. Effects of medulloblastoma resections on outcome in children: a report from the Children's Cancer Group. *Neurosurgery* 1996;38:265-271.
- ⁷ Zeltzer PM, Boyett JM, Finlay JL, et al. Metastasis stage, adjuvant treatment, and residual tumor are prognostic factors for medulloblastoma in children: conclusions from the Children's Cancer Group 921 randomized phase III study. *J Clin Oncol* 1999;17:832-845.
- ⁸ Dewan MC, Lim J, Shannon CN, Wellons JC III. The durability of endoscopic third ventriculostomy and ventriculoperitoneal shunts in children with hydrocephalus following posterior fossa tumor resection: a systematic review and time-to-failure analysis. *J Neurosurg Pediatr* 2017;19:578-584.

Note: All recommendations are category 2A unless otherwise indicated.

Clinical Trials: NCCN believes that the best management of any patient with cancer is in a clinical trial. Participation in clinical trials is especially encouraged.



**PRINCIPLES OF RADIATION THERAPY MANAGEMENT^{1,2}****General Principles**

- Early referral to radiation oncology is recommended.
- Proton therapy should be considered for potential tissue sparing, if available in a timely manner.³
- In the context of avoiding delays in therapy or logistical consideration, photon therapy is an acceptable treatment modality for situations in which proton therapy is not available such as recurrence and logistical situations (such as travel delays).
- Optimizing normal tissue sparing is recommended regardless of modality that is used.
- Enrollment in clinical trials is encouraged.
- Avoid RT interruptions (total - 50 days).

CT simulation/Tumor Volumes

- Restaging and/or planning MRIs are recommended if the interval since prior imaging has been greater than 3 weeks.
- CT simulation for treatment planning should include <0.3 cm slice thickness.
- RT to start within 31–42 days of surgery (31–35 days preferred); up to 42 days is acceptable.
- GTV-primary
 - ▶ Any radiographic residual disease and the tumor bed as defined by combination of pre- and postoperative imaging and inclusive of any surfaces that may still harbor microscopic disease
- GTV-metastasis
 - ▶ Gross tumor as seen on T1 post contrast imaging or T2 in the brain or spine
 - ▶ The volume to metastatic tumor is at the treating physician's discretion for patients with diffuse or high disease burden in the brain and/or spine
- CTV CSI: MRI-defined thecal sac + 1.5 cm inferior or to the bottom S3 or S4, and includes the entire CSF space
- CTV boost: GTV + 10–15 mm can be modified at the level of brainstem 2–5 mm
- CTV metastasis: 5–10 mm
- PTV boost (and metastasis): 3–5 mm
- PTV CSI: 3–7 mm

¹ Michalski JM, Janss AJ, Vezina LG, et al. Children's Oncology Group Phase III trial of reduced-dose and reduced-volume radiotherapy with chemotherapy for newly diagnosed average-risk medulloblastoma. *J Clin Oncol* 2021;39:2685-2697.

² Leary SES, Packer RJ, Li Y, et al. Efficacy of carboplatin and isotretinoin in children with high-risk medulloblastoma: A randomized clinical trial from the Children's Oncology Group. *JAMA Oncol* 2021;7:1313-1321.

³ Kahalley LS, Peterson R, Ris MD, et. al. Superior intellectual outcomes after proton radiotherapy compared with photon radiotherapy for pediatric medulloblastoma. *J Clin Oncol* 2020;38:454-461.

Note: All recommendations are category 2A unless otherwise indicated.

Clinical Trials: NCCN believes that the best management of any patient with cancer is in a clinical trial. Participation in clinical trials is especially encouraged.

Continued

PMB-D
1 OF 3

**PRINCIPLES OF RADIATION THERAPY MANAGEMENT^{1,2}****Radiation Therapy Dose^a**

- **Low, average, and intermediate risk:**
 - **CSI 23.4 Gy in 13 fractions of 1.8 Gy**
 - **Tumor bed boost: 30.6 Gy in 17 fractions of 1.8 Gy (54 Gy total)**
- **High risk and very high risk**
 - **CSI 36 Gy in 20 fractions of 1.8 Gy**
 - **Tumor bed boost: 18–19.8 Gy in 10 fractions of 1.8 Gy (54 Gy–55.8 Gy total)**
 - **Metastasis: 45 Gy (spine), 50.4 Gy (below spinal cord), 54 Gy (intracranial)**
 - **>5 spine lesions: Recommend spine RT to 39.6 Gy with boost to gross disease to 45–50.4 Gy based on spinal cord/cauda equina tolerance**
 - **The dose and volume to metastatic tumor is at the treating physician's discretion for patients with diffuse or high disease burden in the brain**

Craniospinal Radiation

- **Patients who have reached skeletal maturity: Vertebral body outside of the PTV does not need to be targeted**
- **Patients who have not reached skeletal maturity: Vertebral body and posterior elements should be contoured as an OAR structure C1 to the inferior slices/level of PTV**
- **Vertebral body structure: Largely covered by 18 Gy isodose line**
- **Vertebral-body-sparing CSI is allowed for patients who have reached skeletal maturity; for patients who have not reached skeletal maturity, consider growth issues and toxicity**

Radiation Treatment at Relapse

- **If no prior RT or no prior CSI, then CSI with appropriate boost is per high-risk RT recommendations shown above**
- **>6 months since initial RT and any focal recurrence**
 - **Focal treatment recommended**
 - **SRS, fractionated SRS, IMRT allowed**
- **Consider CSI for disseminated recurrence if interval since initial RT >1 year**
 - **CSI dose at discretion of treating physician, may consider twice-a-day (BID) regimen**

Footnotes

^a There are some data to suggest hyperfractionated CSI may reduce late effects, but administration can be challenging.

References

¹ Michalski JM, Janss AJ, Vezina LG, et al. Children's Oncology Group phase III trial of reduced-dose and reduced-volume radiotherapy with chemotherapy for newly diagnosed average-risk medulloblastoma. *J Clin Oncol* 2021;39:2685-2697.

² Leary SES, Packer RJ, Li Y, et al. Efficacy of carboplatin and isotretinoin in children with high-risk medulloblastoma: A randomized clinical trial from the Children's Oncology Group. *JAMA Oncol* 2021;7:1313-1321.

Note: All recommendations are category 2A unless otherwise indicated.

Clinical Trials: NCCN believes that the best management of any patient with cancer is in a clinical trial. Participation in clinical trials is especially encouraged.

Continued

**PMB-D
2 OF 3**



PRINCIPLES OF RADIATION THERAPY MANAGEMENT NORMAL TISSUE CONSTRAINTS^b

Organs at Risk (OAR) ^c	Pediatric Medulloblastoma Constraints
Eyes	Max dose <45 Gy
Lenses	Max dose <10 Gy
Optic nerves and chiasm	Max dose <54 Gy
Pituitary gland/hypothalamus	Mean dose <25 Gy ^d
Hippocampi	Mean dose <30 Gy ^d
Temporal lobes	Max dose <55 Gy ^d
Cochlea	Mean <30 Gy
Brainstem	<ul style="list-style-type: none"> • Photon <ul style="list-style-type: none"> ‣ Dmax <59 Gy ‣ Mean dose <54 Gy • Proton <ul style="list-style-type: none"> ‣ Surface <ul style="list-style-type: none"> ◊ D0.1cc <58 Gy ◊ D10% <55.4 Gy ◊ D50% <52.4 Gy ‣ Core <ul style="list-style-type: none"> ◊ Dmax <56.1 Gy
Spinal cord	Max dose <54 Gy D1cc <50.4 Gy
Uninvolved brain (Brain – PTV)	No more than 1% or 1 cc of the tissue outside of either PTV receiving more than 110% of the prescribed dose ^e
Esophagus	Mean dose <30 Gy
Heart (Left ventricle)	D50% <15 Gy
Kidneys	V25% <12 Gy

^b The noted normal tissue constraints are per COG ACNS0831 and ARAR0331.

^c In general all normal tissues should be as low as reasonably achievable even if the constraint is achieved (ALARA principle).

^d These are for standard-risk CSI (23.4 Gy). For high-risk CSI (36 Gy), these constraints are not applicable, but should be minimized without compromising target coverage.

^e Uninvolved brain is defined by the posterior fossa boost volume.

Note: All recommendations are category 2A unless otherwise indicated.

Clinical Trials: NCCN believes that the best management of any patient with cancer is in a clinical trial. Participation in clinical trials is especially encouraged.



NCCN Guidelines Version 1.2024

Pediatric Medulloblastoma: Children and Adolescents

PRINCIPLES OF SYSTEMIC THERAPY^{a,b,c}

	Low, Average, and Intermediate Risk	High and Very High Risk
Adjuvant Therapy	<p>Chemoradiation (COG)^c</p> <ul style="list-style-type: none"> • Weekly vincristine with RT (COG)¹ <p>Maintenance chemotherapy (COG)^{1,c}</p> <ul style="list-style-type: none"> • Cycle A: Cisplatin, lomustine, vincristine^{1,2} • Cycle B: Cyclophosphamide, vincristine¹ • Cadence of maintenance therapy: AABAABAAB^{1,3} <p>Maintenance chemotherapy (St. Jude protocol)^c</p> <ul style="list-style-type: none"> • Cisplatin, cyclophosphamide, vincristine⁴ 	<p>Chemoradiation (COG)^c</p> <ul style="list-style-type: none"> • Weekly vincristine with RT (COG)⁵ <p>OR</p> <ul style="list-style-type: none"> • Weekly vincristine (+ daily carboplatin during RT for Group 3 tumors only)⁵ <p>Maintenance chemotherapy (COG)^c</p> <ul style="list-style-type: none"> • 6 cycles of chemotherapy as per ACNS0332⁵ <ul style="list-style-type: none"> ▸ Cisplatin, cyclophosphamide, vincristine <p>Maintenance chemotherapy (St. Jude protocol)^c</p> <ul style="list-style-type: none"> • Cisplatin, cyclophosphamide, vincristine⁴

^a Monitor (labs and/or imaging) as clinically indicated.

^b Monitor for toxicity, such as motor neuropathy with vincristine and ototoxicity with cisplatin.

^c The COG and St. Jude's protocols should not be interchanged. If patients start on one protocol, then they should not be switched to another protocol.

Note: All recommendations are category 2A unless otherwise indicated.

Clinical Trials: NCCN believes that the best management of any patient with cancer is in a clinical trial. Participation in clinical trials is especially encouraged.

[Continued
References](#)

**PMB-E
1 OF 3**





PRINCIPLES OF SYSTEMIC THERAPY^a

	All Risk Categories
Recurrent or Progressive Disease	<ul style="list-style-type: none"> • Temozolomide (TMZ) and irinotecan + bevacizumab (TEMR)^{d,e,f,6} • TMZ/topotecan (TOTEM)⁷ • Anti-angiogenic metronomic therapy (eg, MEMMAT regimen)^{8,9,10,11} <ul style="list-style-type: none"> ▶ Thalidomide, celecoxib, fenofibrate, oral etoposide, oral cyclophosphamide, bevacizumab,^e intraventricular etoposide • Carboplatin/etoposide¹² • Clinical trial

^a Monitor (labs and/or imaging) as clinically indicated.

^d The addition of bevacizumab to TMZ/irinotecan significantly reduced the risk of death and an event-free survival (EFS) event in children with recurrent medulloblastoma.

^e An FDA-approved biosimilar is an appropriate substitute for bevacizumab.

^f For patients who recently had surgery, consider temporary deferral of initiation of bevacizumab to allow for proper wound healing.

Note: All recommendations are category 2A unless otherwise indicated.

Clinical Trials: NCCN believes that the best management of any patient with cancer is in a clinical trial. Participation in clinical trials is especially encouraged.

[References](#)



**PRINCIPLES OF SYSTEMIC THERAPY**
REFERENCES

- ¹ Michalski JM, Janss AJ, Vezina LG, et al. Children's Oncology Group phase III trial of reduced-dose and reduced-volume radiotherapy with chemotherapy for newly diagnosed average-risk medulloblastoma. *J Clin Oncol* 2021;39:2685-2697.
- ² Gajjar A, Chintagumpala M, Ashley D, et al. Risk-adapted craniospinal radiotherapy followed by high-dose chemotherapy and stem-cell rescue in children with newly diagnosed medulloblastoma (St Jude Medulloblastoma-96): long-term results from a prospective, multicentre trial. *Lancet Oncol* 2006;7:813-820.
- ³ Packer RJ, Zhou T, Holmes E, et al. Survival and secondary tumors in children with medulloblastoma receiving radiotherapy and adjuvant chemotherapy: results of Children's Oncology Group trial A9961. *Neuro Oncol* 2013;15:97-103.
- ⁴ Gajjar A, Robinson GW, Smith KS, et al. Outcomes by clinical and molecular features in children with medulloblastoma treated with risk-adapted therapy: Results of an international phase III trial (SJMB03). *J Clin Oncol* 2021;39:822-835.
- ⁵ Leary SES, Packer RJ, Li Y, et al. Efficacy of carboplatin and isotretinoin in children with high-risk medulloblastoma: A randomized clinical trial from the Children's Oncology Group. *JAMA Oncol* 2021;7:1313-1321.
- ⁶ Levy AS, Krailo M, Chi S, et al. Temozolomide with irinotecan versus temozolomide, irinotecan plus bevacizumab for recurrent medulloblastoma of childhood: Report of a COG randomized Phase II screening trial. *Pediatr Blood Cancer* 2021;68:e29031.
- ⁷ Le Teuff G, Castaneda-Heredia A, Dufour C, et al; European consortium Innovative Therapies for Children with Cancer (ITCC). Phase II study of temozolomide and topotecan (TOTEM) in children with relapsed or refractory extracranial and central nervous system tumors including medulloblastoma with post hoc Bayesian analysis: A European ITCC study. *Pediatr Blood Cancer* 2020;67:e28032.
- ⁸ Peyrl A, Chocholous M, Kieran MW, et al. Antiangiogenic metronomic therapy for children with recurrent embryonal brain tumors. *Pediatr Blood Cancer* 2012;59:511-517.
- ⁹ Robison NJ, Campigotto F, Chi SN, et al. A phase II trial of a multi-agent oral antiangiogenic (metronomic) regimen in children with recurrent or progressive cancer. *Pediatr Blood Cancer* 2014;61:636-642.
- ¹⁰ Slavc I, Mayr L, Stepien N, et al. Improved long-term survival of patients with recurrent medulloblastoma treated with a "MEMMAT-like" metronomic antiangiogenic approach. *Cancers (Basel)* 2022;14:5128.
- ¹¹ Winnicki C, Leblond P, Bourdeaut F, et al. Retrospective national "Real Life" experience of the SFCE with the metronomic MEMMAT and MEMMAT-like protocol. *J Clin Med* 2023;12:1415.
- ¹² Gaab C, Adolph JE, Tippelt S, et al. Local and systemic therapy of recurrent medulloblastomas in children and adolescents: Results of the P-HIT-REZ 2005 study. *Cancers (Basel)* 2022;14:471.

Note: All recommendations are category 2A unless otherwise indicated.**Clinical Trials: NCCN believes that the best management of any patient with cancer is in a clinical trial. Participation in clinical trials is especially encouraged.**



**ABBREVIATIONS**

AI	artificial intelligence	EFS	event-free survival	NGS	next-generation sequencing
ALARA	as low as reasonably achievable	ETV	endoscopic third entriculostomy	NTR	near total resection
APC	adenomatous polyposis coli	FAP	familial adenomatous polyposis	OAR	organ at risk
ASL	arterial spin labeling	FDG	fluorodeoxyglucose	PS	performance status
AYA	adolescent and young adult	FLAIR	fluid-attenuated inversion recovery	PFS	progression-free survival
bSSFP	balanced steady-state free precession	GBCA	gadolinium-based contrast agent	PTV	planning target volume
CBC	complete blood count	GBM	glioblastoma multiforme	SHH	sonic hedgehog
CI	confidence interval	GRE	gradient echo	SIB	simultaneous integrated boost
cMMRD	constitutional mismatch repair deficiency	GTR	gross tumor resection	SRS	stereotactic radiosurgery
CNS	central nervous system	GTV	gross tumor volume	STR	subtotal resection
COG	Children's Oncology Group	H&E	hematoxylin and eosin	SWI	susceptibility weighted imaging
CSF	cerebrospinal fluid	H&P	history and physical	TKD	tyrosine kinase domain
CSI	craniospinal irradiation	IGRT	image-guided radiation therapy	TMB	tumor mutational burden
CTV	clinical target volume	IHC	immunohistochemistry	TRK	tropomyosin receptor kinase
DCE	dynamic contrast-enhanced	IMRT	intensity-modulated radiation therapy	TSE	turbo spin echo
DIPG	diffuse intrinsic pontine glioma	MAPK	mitogen-activated protein kinase	VP	ventriculoperitoneal
DSC	dynamic susceptibility contrast-enhanced	MMR	mismatch repair	WNT	wingless
DTI	diffusion tensor imaging	MR	magnetic resonance		
DVT	deep vein thrombosis	NBCCS	nevroid basal cell carcinoma syndrome		
DWI	diffusion-weighted imaging	NEC	not elsewhere classified		
D/N	desmoplastic and nodular	NF1	neurofibromatosis type 1		



NCCN Categories of Evidence and Consensus	
Category 1	Based upon high-level evidence, there is uniform NCCN consensus that the intervention is appropriate.
Category 2A	Based upon lower-level evidence, there is uniform NCCN consensus that the intervention is appropriate.
Category 2B	Based upon lower-level evidence, there is NCCN consensus that the intervention is appropriate.
Category 3	Based upon any level of evidence, there is major NCCN disagreement that the intervention is appropriate.

All recommendations are category 2A unless otherwise indicated.

NCCN Categories of Preference	
Preferred intervention	Interventions that are based on superior efficacy, safety, and evidence; and, when appropriate, affordability.
Other recommended intervention	Other interventions that may be somewhat less efficacious, more toxic, or based on less mature data; or significantly less affordable for similar outcomes.
Useful in certain circumstances	Other interventions that may be used for selected patient populations (defined with recommendation).

All recommendations are considered appropriate.

NCCN Guidelines Version 1.2024 Pediatric Central Nervous System Cancers

Discussion

This discussion corresponds to the NCCN Guidelines for Pediatric Central Nervous System Cancers. Last updated on October 31, 2022.

Table of Contents

Overview	MS-2
Literature Search Criteria and Guidelines Update Methodology	MS-2
Tumor Types	MS-2
Principles of Management	MS-2
WHO Classification of Pediatric CNS Tumors	MS-3
Pediatric Diffuse High-Grade Gliomas	MS-3
Introduction.....	MS-5
Principles of Brain and Spine Tumor Imaging	MS-5
Principles of Pathology.....	MS-7
Principles of Surgery.....	MS-8
Principles of Radiation Therapy Management.....	MS-9
Principles of Systemic Therapy	MS-10
NCCN Recommendations	MS-13
References	MS-15





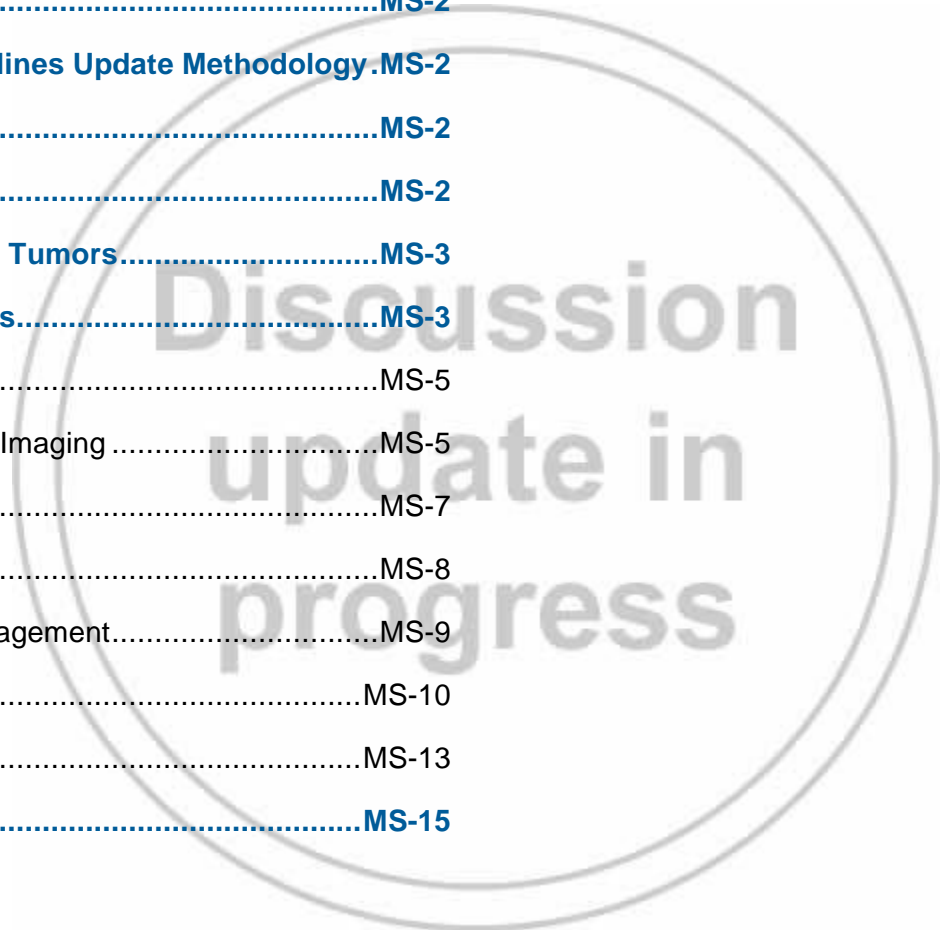

NCCN Guidelines Version 1.2024

Pediatric Central Nervous System Cancers

Overview

Pediatric central nervous system (CNS) tumors are fundamentally different than adult CNS tumors in terms of tumor type, histology, tumor location, molecular characterization, and treatment options. Although pediatric tumors are rare, accounting for only 1% of all tumor diagnoses, they are the leading cause of disease-related death in children. CNS cancers are the second most common malignancy in children after leukemia and lymphoma combined.² They account for 26% of all pediatric tumors and are the leading cause of cancer-related death in children.³ More than 4000 brain and spinal cord tumors are diagnosed each year in children and teens, and the incidence rate has remained stagnant in recent years.² According to the Central Brain Tumor Registry of the United States (CBTRUS) Statistical Report, the incidence rate of primary CNS tumors in children younger than 14 years was 5.83 per 100,000 population between 2013 and 2017.⁴ The most common malignant pediatric CNS tumors are gliomas, embryonal tumors consisting of predominately medulloblastomas, and germ cell tumors.⁴

Literature Search Criteria and Guidelines Update Methodology

Prior to the publication of the NCCN Clinical Practice Guidelines (NCCN Guidelines®) Pediatric Central Nervous System Cancers, an electronic search of the PubMed database was performed to obtain key literature in the field of neuro-oncology, using the following search terms: pediatric diffuse high-grade glioma. The PubMed database was chosen because it remains the most widely used resource for medical literature and indexes peer-reviewed biomedical literature.⁵

The search results were narrowed by selecting studies in humans published in English. Results were confined to the following article types: Clinical Trial, Phase II; Clinical Trial, Phase III; Clinical Trial, Phase IV;

Practice Guideline; Guidelines; Randomized Controlled Trial; Meta-Analysis; Systematic Reviews; and Validation Studies.

The data from key PubMed articles and articles from additional sources deemed as relevant to these Guidelines and discussed by the panel have been included in this version of the Discussion section (eg, e-publications ahead of print, meeting abstracts). Recommendations for which high-level evidence is lacking are based on the panel's review of lower-level evidence and expert opinion.

The complete details of the Development and Update of the NCCN Guidelines are available on the NCCN website (www.NCCN.org).

Tumor Types

The NCCN Guidelines® for Pediatric Central Nervous System Cancers focus on the management of pediatric patients with malignant diseases of the CNS. These guidelines will be updated annually to include new information or treatment philosophies as they become available. However, because this field continually evolves, practitioners should use all available information to determine the best clinical options for their patients. The initial version of the Guidelines addresses pediatric diffuse high-grade gliomas. Additional tumor types will be addressed in subsequent versions of the Guidelines.

Principles of Management

Several important principles guide surgical management and treatment with radiation therapy (RT) and systemic therapy for children with CNS tumors, including tumor histology, patient age and performance status, location of the tumor in the brain, resectability of the tumor, and prior management. All patients with pediatric diffuse high-grade gliomas should be cared for by a multidisciplinary team with experience managing CNS tumors. The involvement of pediatric oncologists/neuro-oncologists,



NCCN Guidelines Version 1.2024

Pediatric Central Nervous System Cancers

pediatric radiation oncologists, pathologists with expertise in neuropathology and molecular pathology, pediatric neuroradiologists, and pediatric neurosurgeons is strongly encouraged. The pathologic diagnosis is critical and may be difficult to accurately determine without sufficient tumor tissue. Review of the tumor tissue by an experienced neuropathologist is highly recommended.

The information contained in the algorithms and principles of management sections are designed to help clinicians navigate the complex management of pediatric patients with CNS tumors. Systemic therapy options are listed in the *Principles of Systemic Therapy*; however, enrollment in a clinical trial is the preferred treatment for eligible patients.

WHO Classification of Pediatric CNS Tumors

Due to the unique nature of childhood tumors made clear by advancements in molecular analyses, pediatric tumors are now covered in a separate volume of the recently published fifth edition of the World Health Organization (WHO) Classification of Tumors of the Central Nervous System (WHO CNS5).^{1,6} The inaugural WHO Classification of Pediatric CNS Tumors featured fundamental paradigm shifts affecting pediatric CNS tumor classification, including the use of a layered, integrated diagnostic approach involving both histologic and molecular analyses; the inclusion of novel, molecularly-defined tumor entities; the adaptation of tumor grading as a measure for differential aggressiveness within a tumor type rather than between tumor types; and the widespread introduction of novel molecular diagnostic tools for tumor classification.

Pediatric Diffuse High-Grade Gliomas

In WHO CNS5, gliomas are divided into four distinct categories: adult-type diffuse gliomas (the majority of primary brain tumors in adults), pediatric-type diffuse low-grade gliomas (expected to have good prognoses), pediatric-type diffuse high-grade gliomas (expected to have

poor prognosis); and circumscribed astrocytic gliomas (referring to their more concentrated growth pattern).⁶

The NCCN Guidelines for Pediatric CNS Cancers currently include recommendations for the management of the four types of pediatric-type diffuse high-grade gliomas recognized in WHO CNS5⁶:

- diffuse hemispheric glioma, H3 G34-mutant
- diffuse pediatric-type high-grade glioma, *H3*-wildtypes and *IDH*-wildtype
- infant-type hemispheric glioma
- diffuse midline glioma (DMG), H3 K27-altered

The first three are newly recognized tumor entities. Diffuse hemispheric glioma, H3 G34-mutant is a malignant, infiltrative glioma of the cerebral hemispheres with a missense mutation in the *H3F3A* gene that results in a G34R/V substitution of histone H3. Diffuse pediatric-type high-grade glioma, *H3*-wild-type and *IDH*-wild-type represents a mixture of distinct molecular subtypes specified as being wildtype for both *H3* and *IDH* gene families. Infant-type hemispheric glioma is a novel tumor type typically occurring in newborns and very young children and is associated with fusion genes involving *ALK*, *ROS1*, *NTRK1/2/3*, or *MET*. While not a new entity, the nomenclature was changed from DMG, H3 K27-mutant to DMG, H3 K27-altered in order to include subtypes with a different mechanism for the loss of H3K27 trimethylation (eg, EZHIP protein overexpression).^{1,6}



NCCN Guidelines Version 1.2024

Pediatric Central Nervous System Cancers

Introduction

Epidemiology

Pediatric diffuse high-grade glioma has an incidence rate of roughly 1.8 per 100,000 population and represents approximately 15% of all intracranial neoplasms diagnosed in children and adolescents younger than 19 years.^{2,7} Although incidence rates generally decrease with age from 0 to 19 years, they are highest for age groups 0 to 4 years (6.18 per 100,000 population) and 15 to 19 years (7.09 per 100,000 population).⁴ The prognosis for these highly aggressive tumors is generally poor with 5-year survival rates of less than 20% despite the use of combined modality therapies of surgery, RT, and systemic therapy.⁷ Prognosis and survival rates depend on multiple factors including the age at presentation, tumor location, sex, extent of resection, histological subtype and genomic profile.⁸ While diagnosis is more common in females, males typically have higher mortality rates from CNS tumors.⁴

Risk Factors

Although the cause of most pediatric CNS tumors is unknown, several genetic and environmental factors have been linked to an increased risk of primary brain tumor development in children. Certain inherited cancer predisposition syndromes, including neurofibromatosis type-1 (NF-1), Li-Fraumeni syndrome, and Turcot syndrome/Lynch syndrome/constitutional mismatch repair deficiency (cMMRD), are associated with increased susceptibility to pediatric diffuse high-grade gliomas.⁹⁻¹¹ Exposure to high-dose ionizing radiation has also been linked to pediatric brain malignancies.^{9,12,13} Ionizing radiation has more carcinogenic potential in children because they are more radiosensitive than adults and have more potential years of life to express the risk.¹³ Estimated risk is higher for younger children, and the estimated latency between radiation exposure and brain tumor development is 7 to 9 years, with meningiomas and gliomas being the most common radiation-induced tumor types.^{4,8,9,13}

Clinical Presentation

Presentation and symptoms depend largely on tumor location and patient age at the time of diagnosis.¹⁴ The most common symptoms include effects of increased intracranial pressure, such as headaches that worsen over time, nausea, vomiting, and blurred vision. These may be caused by growth of the tumor, swelling in the brain, or blocked flow of cerebrospinal fluid.² Other presenting symptoms include seizure, hemiparesis, monoparesis, cranial nerve deficits, ataxia, hemisensory loss, dysphasia, aphasia, and memory impairment. Presenting symptoms among infants include increasing head circumference and loss of developmental milestones. School-age children may experience poor school performance, fatigue, and personality changes. Symptoms may occur gradually and worsen over time, or occur suddenly, such as with a seizure.²

Treatment Overview

Treatment for pediatric diffuse high-grade glioma depends on many factors such as the type of tumor, its location and size, how far it has spread, and the age and overall health of the patient.² The main treatment paradigm includes surgery followed by systemic therapy with or without radiation therapy. The goals of surgery include the safe reduction of tumor-associated mass effect and obtaining adequate tissue for histological and molecular classification. The location and size of the tumor and the general condition of the patient are important determinants of surgical outcome.^{8,9,15,16} Cranial radiation may result in developmental impairments in young children; therefore it is reasonable to omit RT in children younger than 3 years.⁸ Despite surgery and adjuvant therapy, pediatric diffuse high-grade gliomas typically have a poor prognosis. Referral for cancer predisposition evaluation and/or genetic counseling should be considered.



NCCN Guidelines Version 1.2024

Pediatric Central Nervous System Cancers

Principles of Brain and Spine Tumor Imaging

Conventional MRI is recommended for tumor diagnosis, surgical guidance, and therapeutic monitoring. It may be complemented by advanced neuroimaging techniques such as MR perfusion imaging, MR spectroscopy, and PET to enhance diagnostic capability, differentiate radiation necrosis from active neoplasm, and guide biopsy. Imaging is always recommended to investigate the etiology of emergent signs and symptoms. Below is a list of imaging modalities used in neuro-oncology to make treatment decisions.

MRI of the Brain and/or Spine

Conventional MRI of the entire neural axis (with and without intravenous [IV] contrast) is the imaging modality of choice for the evaluation of pediatric diffuse high-grade gliomas.¹⁷ MRI offers excellent soft tissue contrast and depiction of neoplasms through a combination of standard, universally available pulse sequences. An additional benefit of MRI is that there is no exposure of the patient to ionizing radiation. Pediatric diffuse high-grade gliomas typically show an infiltrative growth pattern and present as large, heterogeneous, poorly differentiated, intracranial masses with indistinct borders occupying most of one hemisphere or spread through the corpus callosum into the other hemisphere.⁸ They may demonstrate mass effect on surrounding structures, hemorrhage, increased perfusion, vasogenic edema, and a variable degree of contrast enhancement.¹⁷ Higher grade components commonly enhance and demonstrate restricted diffusion, which is a key feature that reflects the high-grade nature of the tumor.⁸ Limitations of MRI include the relatively long examination time; requirement of deep sedation/anesthesia for younger children; metal from surgery and implants causing artifacts; and the fact that some implants are unsafe in the MRI environment.

Compared to gray matter, pediatric diffuse high-grade gliomas may demonstrate iso- to hypointense T1 signal and hyperintense T2 signal

with surrounding edema, which is apparent on fluid attenuation inversion recovery (FLAIR) images. Different signal characteristics can be seen in the case of tumor hemorrhage, such as T1 hyperintense, T2 hypointense, and low signal on susceptibility-weighted imaging.¹⁷ Therefore, basic MRI sequences of the brain should include T1-weighted images before contrast, T1-weighted images in two planes after contrast (one of which would ideally be acquired as a 3D sequence), T2-weighted, T2-FLAIR, and diffusion-weighted imaging (DWI) and gradient echo or susceptibility-weighted (blood-sensitive) imaging. These images should be utilized for preliminary diagnostic evaluation and immediate postoperative follow-up (ideally within 24–48 hours after surgery, if clinically feasible) to evaluate disease burden (measurable and non-measurable disease) on initial examination and extent of resection on immediate postoperative scan.¹⁸⁻²¹

Basic MRI imaging of the spine should include post-contrast sagittal and axial T1-weighted images of the entire neural axis; additional sequences such as heavily T2-weighted images and/or DWI may be considered. These images should be utilized to evaluate for leptomeningeal metastasis. Preoperative spine imaging should be performed at the time of brain imaging since many children require sedation to tolerate the examination.

Follow-up studies of the brain and spine should be performed at intervals defined by the treatment algorithms (see *NCCN Recommendations* below). More frequent imaging may be necessary in the event of clinical deterioration or evolving imaging findings concerning for recurrent or residual disease. Longitudinal follow-up studies may be complemented by MR perfusion or MR spectroscopy to assess response to therapy or to evaluate for progression, pseudo-progression, or radiation necrosis. Postoperative spine MRI evaluating for leptomeningeal spread of neoplasm should be delayed 2 to 3 weeks to avoid confusion with blood byproducts.





NCCN Guidelines Version 1.2024

Pediatric Central Nervous System Cancers

MR Perfusion

MR perfusion refers to a group of techniques that measure cerebral blood volume (CBV) and/or cerebral blood flow (CBF) in neoplasms. These techniques may be useful for grading, response assessment, identifying malignant degeneration and pseudo-progression, distinguishing radiation necrosis from recurrent neoplasm, and choosing biopsy site.²²⁻²⁴ Limitations of MR perfusion include the degradation of reliability by adjacent metal, blood by-products, air, and bone/soft tissue interface; and other general limitations of MRI as listed above. Generally, most high-grade gliomas show higher perfusion (increased CBV and/or CBF) than low-grade gliomas.^{17,25}

Various MR perfusion techniques include dynamic susceptibility contrast-enhanced [DSC], dynamic contrast-enhanced [DCE], and arterial spin labeling [ASL] perfusion. The choice among these will depend upon user availability and preference. DSC perfusion is the most commonly used technique. Due to the need for power injectors and large-bore IV access, DSC is challenging to perform on infants but is feasible in young children.¹⁷ Other limitations include calcification and hemorrhage-induced susceptibility within the tumor and contrast leakage due to breakdown of the blood-brain barrier.¹⁷ DCE can be used as an alternative or complementary technique to DSC, although few studies have assessed its use in children.^{26,27} The advantages of DCE over DSC are fewer artifacts, multiparametric characterization of tumor microvasculature, and the quantification of leakage to assess blood-brain barrier integrity²⁸; however, DSC typically offers better blood volume estimation than DCE.²⁹

ASL perfusion, which uses magnetically labeled water as contrast, has been shown to be effective in grading and choosing biopsy site in children with brain tumors.³⁰⁻³² ASL lacks contrast injection and high-flow injections making it advantageous for pediatric use. Other advantages include easier potential for CBF quantification, better image quality in

younger children due to their immature sinus cavities, and the ability to repeat the test if the patient moves.^{17,33} Limitations of ASL perfusion include a low signal-to-noise ratio, the need for greater magnetic field strength and the fact that assessment is limited to CBF.³⁴

MR Spectroscopy

MR spectroscopy is used to assess the metabolites of tissues including neoplasms and may be useful for grading, response assessment, identifying malignant degeneration and pseudo-progression, distinguishing radiation necrosis from recurrent neoplasm, and choosing biopsy site.^{17,24,35} The choice between single voxel and multivoxel spectroscopy will depend on user preference and availability. The limitations of MR spectroscopy include the degradation of reliability by adjacent metal, blood by-products, and bone/soft tissue/air interfaces; long and complex acquisitions; nonstandard acquisitions; nonstandard post-processing; and post-processing time.

A systematic review and meta-analysis comprising 455 patients across 18 studies showed that MR spectroscopy alone has only moderate diagnostic ability to differentiate glioma recurrence from radiation necrosis, and should therefore be combined with other techniques for this purpose.³⁵ Conversely, another systematic review and meta-analysis comparing the diagnostic accuracy of advanced MRI techniques to conventional MRI found that MR spectroscopy had the highest diagnostic accuracy for treatment response evaluation in patients with high-grade glioma, supporting its use for this purpose.²⁴

CT of the Brain

MRI scans are used more often than CT scans for brain and spine imaging because they are more detailed and do not use radiation. However, there are some circumstances in which CT scan provides advantages over MRI. CT offers higher sensitivity to dystrophic calcification in neoplasms. It also provides greater detail of bone





NCCN Guidelines Version 1.2024

Pediatric Central Nervous System Cancers

structures and therefore might show the effects of tumors on the skull.² CT also has a shorter acquisition time and sedation is generally not needed. Limitations of CT include limited soft tissue contrast; patient exposure to ionizing radiation; and metal-caused artifacts.

On CT, pediatric diffuse high-grade gliomas typically present as heterogeneous lesions with mass effect, poorly defined margins, and variable areas of hyperattenuation, which may reflect hemorrhage, necrosis or surrounding edema. Contrast-enhanced CT features are variable.¹⁷

CT of the brain (without contrast or with and without contrast) is ideal for rapid assessment in the acute or immediate postoperative setting and for the evaluation of acute intracranial hemorrhage, ventriculomegaly, and shunt related issues. CT should also be used in patients in whom an MRI is contraindicated because of unsafe implants or foreign bodies.

Brain PET Studies

Brain PET studies assess brain tissue metabolism using a radiopharmaceutical, usually the glucose metabolism tracer FDG. PET is typically combined with anatomical imaging and may be useful in differentiating between neoplasm and radiation necrosis, tumor grading, or identifying more aggressive focus for biopsy. Since PET scan images are not as detailed as CT or MRI, it is used mostly as a complementary test to provide information about whether abnormal areas seen on other imaging tests are likely to be tumors.³⁶ PET is more likely to be helpful for identifying high-grade tumors than low-grade tumors.³⁶ Additional limitations of PET include availability of radioisotopes and radiation exposure to the patient.

Supplemental Imaging for Preoperative Planning

Isotropic volumetric MRI may be used for preoperative planning to accurately localize the neoplasms by co-registering the data with intraoperative guidance software. This technique is often complemented

with isotropic CT studies to improve localization. Functional MRI studies can be used to depict spatial relationships between eloquent cortex (eg, regions of the brain primarily responsible for speech, vision, and motor and sensory function) and the neoplasms to serve as a road map and promote safe resections. Diffusion tensor imaging (DTI) may also be used to localize major white matter tracts underlying the eloquent cortex that could also compromise vital functions if injured during surgery.

Principles of Pathology

There are major molecular and genetic differences between pediatric and adult CNS tumors, which is established in WHO CNS5.^{1,6,17} In contrast to tumors in adults, tumors in children typically carry a much lower burden of genetic aberrations (except for hypermutant tumors), and are often driven by a single genetic driver event, such as a point mutation or translocation leading to an oncogenic fusion.^{1,6} The NCCN Guidelines describe guiding principles for the diagnosis of pediatric CNS tumors according to the parameters of WHO CNS5.^{1,6} A general workflow for processing of tissue and tumor characterization using histologic, immunohistochemical (IHC), and molecular data is presented in the *Principles of Pathology* section of the algorithm. However, this is not meant to serve as an exhaustive algorithm for diagnosis and classification of the multitude of subtypes of pediatric diffuse high-grade gliomas that have presently been described.

Standard Histopathologic Examination and Classification

Integrated histopathologic and molecular characterization of gliomas per WHO CNS5 should be standard practice.⁶ Molecular and genetic characterization complements standard histopathologic analysis, providing additional diagnostic and prognostic information that improves diagnostic accuracy and aids in treatment and clinical trial selection. Therefore, histologic and IHC examination should be performed on all tumors. Care should be taken to conserve tissue, and IHC studies for





NCCN Guidelines Version 1.2024

Pediatric Central Nervous System Cancers

molecular markers may be skipped in lieu of submitting tissue directly for molecular studies in cases where the specimen is scant. Commonly used IHC markers for molecular alterations, and broad indications for using them, are listed in the algorithm (see *Commonly Used IHC Markers for High-Grade Glial Tumors*). However, as stated previously, this is not intended to be an exhaustive list. Molecular alterations demonstrated by IHC may require confirmation by molecular methods (see *Molecular Characterization* below).

Molecular Characterization

Pediatric diffuse high-grade gliomas comprise a biologically diverse group of tumors. There is a high degree of histologic overlap and non-specificity of histologic features amongst the numerous recognized pathologic entities of pediatric tumors, and underlying molecular alterations in pediatric gliomas are distinct from those seen in adults. This uncertainty that can be posed by overlapping tumor features underscores the immense importance of molecular testing in pediatric tumor diagnostics. Molecular testing in many cases is critical to diagnosis, distinguishing high-grade tumors from lower grade counterparts, and uncovering alterations that have been demonstrated to be prognostically relevant.³⁷⁻⁴² In addition, clinical trial stratification is becoming increasingly dependent on molecular characterization. See Table 1 on PEDCNS-B 3 of 4 in the algorithm for molecular alterations of significance in pediatric gliomas.

In light of the sheer number of genes of interest, in conjunction with the many types of recurrent alterations (including point mutations, insertion/deletions, copy number variations, and fusions), broad molecular testing is required for comprehensive classification of pediatric diffuse high-grade gliomas. Broad molecular testing should include detection of copy number and gene fusions via next-generation sequencing (NGS) with fusion detection (*ROS1*, *MET*, *NTRK1/2/3*, *ALK*, *FGFR1/2/3*), RNA sequencing, or high-resolution copy number array. DNA

methylation-based analysis may offer objective, more precise tumor classification; however, it should not be used as a first-line molecular test. In the pediatric population, dedicated germline testing should be strongly considered in the appropriate clinical context, recognizing that not all sequencing assays readily distinguish between germline and somatic variants.^{43,44}

Limited Tissue Sample/Specimen

In cases where there is limited tissue available for processing, care should be taken to prioritize obtaining the following tests: hematoxylin and eosin (H&E) histology, limited IHC panel, NGS, and methylation profiling. The limited IHC panels should only use stains that would provide essential diagnostic information. In cases of particularly limited tissue, stains for mutations (such as *IDH1* R132H or *BRAF* V600E) already covered by NGS can be omitted if redundant.

Principles of Surgery

Surgical resection plays an important role in the primary treatment of non-pontine pediatric diffuse high-grade gliomas. The goals of surgery are maximal safe tumor resection, alleviation of symptoms related to increased intracranial pressure or tumor mass effect, increased survival, decreased need for corticosteroids, and obtainment of adequate tissue for a pathologic diagnosis and molecular genetic characterization. The histology and location of the tumor, as well as the extent of possible resection, are significant prognostic factors which influence the decision for surgical management.⁴⁵ Surgical resection is not feasible for patients with DMG of the pons (previously called diffuse intrinsic pontine glioma [DIPG]) or most other brainstem tumors.

Preoperative Assessment

All patients being considered for surgery should undergo a preoperative assessment including laboratory work, imaging, and multidisciplinary





NCCN Guidelines Version 1.2024

Pediatric Central Nervous System Cancers

consult. Advanced imaging can be considered in cases where patients may benefit from it. Emergent situations should be treated prior to further investigative studies or interventions. Consider medical management to treat focal neurologic deficits, seizure, and pain (ie, dexamethasone, anti-epileptics, acetaminophen). However, medications that may alter the patient's neurologic examination or increase surgical risks (eg, narcotics) should be avoided. Outside of emergent clinical presentations, multidisciplinary case discussion should be utilized for treatment planning and optimization of patient care, including radiation oncology, neurosurgery, radiology, and oncology/neuro-oncology. Physical therapy/occupational therapy and sleep and swallow assessments can be considered to assist with comorbidity management and referral to a child life social worker can be considered for family/patient support.

Surgical Procedure

Study-level and individual patient data meta-analyses, as well as a small number of prospective and retrospective studies have demonstrated an association between greater extent of resection and improved overall survival (OS) and progression-free survival (PFS) in patients with pediatric diffuse high-grade gliomas.⁴⁶⁻⁵³ In the HIT-GBM study of 85 pediatric patients with malignant non-pontine gliomas, gross total resection (GTR) was the strongest predictor of OS and event-free survival (EFS).⁵² In the HIT-GBM-C study, 5-year OS was significantly improved in patients with tumors that were completely resected prior to combination chemoradiotherapy (63%; N = 21) when compared to historical controls (17%; $P = .003$).⁵¹

Nearly all diffuse high-grade gliomas recur. Re-resection at the time of recurrence may improve outcomes, although evidence varies widely.^{48,54} As in adult patients with diffuse high-grade gliomas, tumor involvement in specific critical brain areas and poor performance status may be associated with unfavorable re-resection outcomes.⁵⁴

Postoperative Management

After surgical resection, patients should be monitored for signs and symptoms of increased intracranial pressure, fluctuations in blood pressure, and sodium and serum osmolarity. Prophylaxis for seizures, infections, and deep vein thrombosis (DVT) can be considered.⁵⁵

Principles of Radiation Therapy Management

RT plays an essential role in the adjuvant treatment of patients with pediatric diffuse high-grade gliomas who are aged 3 years and older.^{56,57} Out of concern for long-term complications with brain development, it is reasonable to omit RT in patients younger than 3 years.^{8,9,15,16} Child life specialists, audio and video distraction techniques, and other pediatric-friendly interventions are recommended to improve pediatric tolerance of RT without anesthesia. The dose of RT administered varies depending on the setting and pathology. See *Principles of Radiation Therapy Management* in the algorithm for specific information.

Following surgery, patients aged 3 years and older with pediatric diffuse high-grade gliomas (except for those with pontine DMG) are treated with RT combined with concurrent and/or adjuvant systemic therapy.^{56,57}

Initiation of RT is recommended whenever the patient has recovered from surgery and should begin within 4 to 8 weeks of resection.

Intensity-modulated RT (IMRT) is used in most instances to allow reduction of risk or magnitude of side effects from treatment. Accepted normal tissue constraints should be used, and although the prognosis of these patients is often poor, as low as reasonably achievable (ALARA) principle still applies to the lenses, retina, pituitary gland/hypothalamus, cochlea, lacrimal glands, hippocampi, temporal lobes, spinal cord, and uninvolved brain. Normal tissue constraints can be found in the *Principles of Radiation Therapy Management* in the algorithm. Proton therapy, which offers maximal sparing of normal tissue, may be considered for patients with better prognoses (eg, IDH1-mutated tumors, 1p/19q-codeleted,





NCCN Guidelines Version 1.2024

Pediatric Central Nervous System Cancers

younger age), since most of the data are derived from studies involving pediatric patients with low-grade glioma.⁵⁸⁻⁶²

The majority of studies on re-irradiation are from adult high-grade glioma studies of recurrent glioblastoma multiforme (GBM) and have suggested improvements in PFS, but limited OS gains.^{54,63-66} Multiple dosing schedules have been reported for re-irradiation, including stereotactic radiosurgery (SRS).^{54,64-67} One of the few pediatric studies conducted was a retrospective cohort study of 40 children with recurrent supratentorial high-grade glioma who had received at least one course of RT.⁶⁸ Of the 40 children, 14 received re-irradiation and had improved median survival from the time of first disease progression when compared with the 26 patients who were not offered re-irradiation (9.4 vs. 3.8 months; $P = .005$), suggesting that re-irradiation can be effective for short-term disease control.

Patients with pontine DMG should begin RT as soon as possible after diagnosis, regardless of age, given the highly effective nature of this modality for symptom control.¹⁶ Dose-escalated RT and concurrent or adjuvant systemic therapy have produced disappointing results in patients with pontine DMG, and are therefore not recommended.^{16,69-73} The panel recommends using IMRT, but 3D conformal RT is also an acceptable option.¹⁵ Hypofractionated RT has been evaluated as an alternative to standard fractionation in the first-line and re-irradiation settings, although data are limited and studies are ongoing to assess the benefits and safety of this approach.⁷⁴⁻⁷⁶ Although recent data have shown hypofractionated RT to be statistically noninferior to conventional RT,^{77,78} larger, multi-institutional trials are needed to elucidate the optimal technique, dose, and fractionation for RT in the treatment of pediatric patients with pontine DMG. Patients with pontine DMG whose tumors progress or recur following initial RT have poor prognosis and limited treatment options. Palliative re-irradiation has been shown to alleviate symptoms in these patients and improve quality of life.⁷⁹⁻⁸¹

Principles of Systemic Therapy

Combined Modality Therapy

The panel's preference for the use of RT with concurrent and adjuvant temozolomide (TMZ) and lomustine for patients aged 3 years or older is supported by the results of the phase II COG ACNS0423 trial, which reported the results of 108 pediatric patients with high-grade gliomas who received RT with concurrent and adjuvant TMZ plus lomustine for 6 cycles following maximal surgical resection.⁵⁶ The 3-year EFS and OS were significantly improved compared to the participants of the ACNS0126 study who received adjuvant TMZ alone without lomustine (0.22 vs. 0.11; $P = .019$ and 0.28 vs. 0.19; $P = .019$, respectively).^{56,57} The addition of lomustine also resulted in significantly better EFS and OS in participants without gross-total resection ($P = .019$ and $P = .00085$, respectively). Although the addition of lomustine resulted in modest outcome benefits compared to TMZ alone, survival rates remained low. Therefore, use of this regimen without lomustine is also an option for adjuvant therapy.⁵⁷

Chemotherapy

It is reasonable to avoid RT in patients younger than 3 years due to the risk of brain injury; therefore, chemotherapy alone is recommended for these patients. The chemotherapy regimens recommended by the panel in this setting are cyclophosphamide; vincristine, cisplatin, and etoposide; and vincristine, carboplatin, and TMZ.^{82,83} A Pediatric Oncology Group study showed that high-grade gliomas in children younger than 3 years are sensitive to chemotherapy.⁸² In this study, 18 children younger than 3 years with malignant gliomas were treated with postoperative chemotherapy with cyclophosphamide and vincristine for two cycles. Of the 10 patients evaluated for neuroradiologic response, the partial response rate was 60% and the 5-year PFS rate was 43%. In the Head Start II and III trials, 32 children younger than 6 years with newly-diagnosed high-grade gliomas were treated with four cycles of





NCCN Guidelines Version 1.2024

Pediatric Central Nervous System Cancers

induction chemotherapy with vincristine, carboplatin, and TMZ followed by myeloablative chemotherapy and stem cell rescue.⁸³ The 5-year EFS and OS rates were 25% and 36%, respectively. Children younger than 3 years had improved 5-year EFS and OS (44% and 63%, respectively) compared to older children (31% and 38% for children aged 36–71 months and 0% and 13% for children 72 months and older).

Targeted Therapy

Recent advances in molecular technology have enabled the development of molecular agents capable of targeting the biological drivers of pediatric diffuse high-grade gliomas.⁸⁴ These targeted therapies provide a means for treating pediatric patients without the involvement of cytotoxic chemotherapy and radiation. Evidence for the use of several targeted therapies in the treatment of patients with pediatric diffuse high-grade gliomas with various molecular signatures is discussed in further detail below.

BRAF V600E Mutated Tumor

The *BRAF V600E* point mutation, which results in constitutive activation of the MEK/ERK pathway, is detected in approximately 10% to 15% of pediatric high-grade gliomas.⁸⁵⁻⁸⁷ Many tumors that initially respond to BRAF inhibition eventually develop resistance due to reactivation of the MAPK pathway.^{88,89} Combined therapy targeting BRAF and downstream MEK has shown success in several clinical trials in adults with cancer.⁸⁸⁻⁹⁰ However, data on this regimen in the pediatric population are limited to small case series and reports.^{91,92} In one such case series, three pediatric patients with *BRAF V600E* mutated high-grade gliomas exhibited clinical responses to combined BRAF/MEK blockade using dabrafenib and trametinib.⁹¹ One patient who received the combination as maintenance therapy following resection and RT remained disease-free for 20 months, at which time disease progression was noted. The other two patients who were treated with the combined

regimen at the time of disease progression or at initial diagnosis, experienced a reduction in tumor size and stabilized disease for 32 and 23 months, respectively. None of the patients exhibited significant toxicities.

BRAF blockade with vemurafenib has also shown early success in treating patients with pediatric diffuse high-grade gliomas.^{84,93,94} In the phase I trial of the Pacific Pediatric Neuro-Oncology Consortium study (PNO-002), 19 pediatric patients with recurrent or progressive *BRAF V600E* mutated high-grade gliomas were treated with vemurafenib for a median of 23 cycles.⁸⁴ One patient had a complete response, 5 patients had partial responses and 13 patients experienced stabilized disease. Grade ≥ 3 adverse events included secondary keratoacanthoma, rash, and fever. Due to promising anti-tumor activity and manageable toxicities, the phase II part of the trial is currently ongoing ([NCT01748149](https://clinicaltrials.gov/ct2/show/study/NCT01748149)).

TRK-Fusion Positive Tumor

Gene fusions involving *NTRK1*, *NTRK2*, or *NTRK3* encode for TRK fusion proteins (TRKA, TRKB, TRKC) that have increased kinase function and are implicated in the oncogenesis of many solid tumors.^{95,96} The small-molecule TRK inhibitors larotrectinib and entrectinib have demonstrated activity in several trials of adults and children with various cancers.⁹⁷⁻¹⁰⁰ In the multicenter phase I SCOUT trial, 24 pediatric and adolescent patients (aged 1 month to 21 years; median age, 4.5 years) with advanced solid or primary CNS tumors were treated with larotrectinib, regardless of TRK fusion status.⁹⁹ In patients with TRK-fusion positive tumors, the objective response rate (ORR) was 93% compared to 0% in patients without TRK fusion. In addition to a high ORR, larotrectinib was also well tolerated, with most patients experiencing only grade 1 adverse events and dose-limiting toxicity in





NCCN Guidelines Version 1.2024

Pediatric Central Nervous System Cancers

one patient. The phase II part of this trial is currently ongoing and recruiting patients ([NCT02637687](#)).

The phase I/II STARTRK-NG trial assessed the activity of entrectinib in 43 pediatric patients (aged <22 years) with solid tumors including primary CNS tumors, regardless of TRK fusion status.⁹⁸ In patients with TRK-fusion positive tumors, the ORR was 58% and the median duration of treatment was 11 months. The median duration of response was not reached. Treatment with entrectinib resulted in antitumor activity in patients with TRK-fusion positive tumors; however, it also led to dose-limiting toxicities in four patients (9%). The most common treatment-related adverse events were weight gain (49%) and bone fractures (21%). The phase II part of this trial is currently ongoing ([NCT02650401](#)).

Hypermutant Tumor

The inherited cancer predisposition syndrome cMMRD often leads to the development of pediatric diffuse high-grade gliomas characterized by a higher mutational burden than typically seen in sporadically occurring brain tumors or other solid tumors.¹⁰¹ The resultant hypermutant tumors may be amenable to immune checkpoint inhibition; however, evidence of their efficacy is currently limited to small case reports and single-institution experiences.¹⁰¹⁻¹⁰³ In one such case report, two siblings with recurrent hypermutant pediatric diffuse high-grade gliomas were treated with the anti-programmed death-1 (PD-1) inhibitor nivolumab, which resulted in significant clinical and radiologic responses in both children following several months of treatment.¹⁰¹ A retrospective chart review of 11 pediatric patients with recurrent or refractory CNS tumors treated with ipilimumab, nivolumab and/or pembrolizumab at Dana-Farber/Boston Children's Hospital showed that immune checkpoint inhibitors are reasonably well tolerated in pediatric patients and warrant further study in clinical trials.¹⁰³

Palliative Systemic Therapy for Recurrent or Progressive Disease

Despite aggressive primary management, most patients with pediatric diffuse high-grade gliomas will experience recurrence or disease progression.¹⁰¹ Patients with recurrent or progressive disease have a median OS of less than 6 months, and no effective therapies currently exist.¹⁰¹ The use of systemic therapy for the management of recurrent or progressive disease depends on the extent of disease and the patient's condition. Targeted therapy based on the molecular composition of the tumor is recommended for patients with good performance status. This includes but is not limited to the following: checkpoint blockade for high tumor mutational burden (TMB) or personal or family history of cMMRD; RAF and MEK inhibition for tumors with BRAF V600E mutation, and TRK inhibitors for tumors with NTRK gene fusion. See *Targeted Therapy* above for more information about these therapy options.

Patients with poor performance status may receive palliative chemotherapy with oral etoposide,¹⁰⁴ bevacizumab (or an U.S. Food and Drug Administration [FDA]-approved biosimilar),¹⁰⁵ or single-agent nitrosoureas (lomustine or carmustine).⁵⁶ In a phase II trial, 28 children with recurrent brain and solid tumors received daily oral etoposide for 21 consecutive days with courses repeating every 28 days pending bone marrow recovery.¹⁰⁴ Three out of the four patients with medulloblastoma exhibited a partial response and two of the five patients with ependymoma responded (one with a complete response and one with a partial response), demonstrating activity for etoposide in recurrent brain tumors. Toxicity was manageable with only one hospitalization for neutropenic fever and two patients who withdrew due to treatment-related adverse events (one with grade 4 thrombocytopenia and one with grade 2 mucositis).

The multicenter phase II HERBY trial evaluated the addition of bevacizumab to RT plus TMZ for treatment of pediatric patients (N = 121; aged between 3 and 18 years) with newly diagnosed non-pontine





NCCN Guidelines Version 1.2024

Pediatric Central Nervous System Cancers

high-grade gliomas.¹⁰⁵ Median EFS did not differ significantly between the treatment groups and the addition of bevacizumab did not reduce the risk of death. Since adding BEV to RT+TMZ did not improve EFS in pediatric patients with newly diagnosed high-grade gliomas, the panel has reserved use of bevacizumab (or an FDA-approved biosimilar) as a single agent in the palliative setting for patients with recurrent or progressive disease.

NCCN Recommendations

Radiologic Presentation and Multidisciplinary Review

When a patient presents with a clinical and radiologic picture suggestive of pediatric diffuse high-grade gliomas, input from a multidisciplinary team is needed for treatment planning. The involvement of pediatric oncologists/neuro-oncologists, pediatric radiation oncologists, pathologists with expertise in neuropathology and molecular pathology, pediatric neuroradiologists, and pediatric neurosurgeons with specific expertise in the management of pediatric high-grade gliomas is strongly encouraged. Neurosurgical input is needed to determine the feasibility of maximal safe resection. A pathologic diagnosis is critical and may be difficult to accurately determine without sufficient tumor tissue obtained during biopsy. Review of the tumor tissue by an experienced neuropathologist is highly recommended.

Primary Treatment and Pathologic Diagnosis

For primary treatment of pediatric diffuse high-grade gliomas, the NCCN Guidelines recommend maximal safe resection with the goal of image-verified complete resection, whenever possible. If the patient is symptomatic because of mass tumor effect but complete resection is not feasible, then subtotal resection is recommended for tissue diagnosis and debulking. A postoperative MRI is recommended, ideally within 24 to 48 hours after surgery, to confirm extent of resection.¹⁸⁻²¹ If a clinically beneficial cytoreduction is not feasible, then a stereotactic biopsy or open biopsy is recommended for pathologic analysis. Recommendations for

molecular testing of diffuse high-grade glioma tumors are provided in the *Principles of Brain Tumor Pathology* section. The resulting information should be used to form a pathologic diagnosis. Detection of genetic alterations may also expand clinical trial options for the patient.

Adjuvant Therapy

The NCCN Panel recommends clinical trial enrollment whenever possible as the preferred treatment option for all pediatric patients with diffuse high-grade gliomas. Outside of a clinical trial, patients aged 3 years and older with pediatric diffuse high-grade gliomas, except DMG, H3 K27-altered or other tumor with a pontine tumor location, can receive standard brain RT with concurrent and adjuvant TMZ without lomustine or with lomustine (preferred).^{56,57} Standard brain RT alone and standard brain RT with concurrent TMZ and adjuvant targeted therapy based upon the molecular composition of the tumor are also options in this setting. Patients younger than 3 years can receive systemic chemotherapy with either cyclophosphamide, vincristine, cisplatin, and etoposide⁸² or vincristine, carboplatin, and TMZ⁸³ to delay the need for RT or with adjuvant targeted therapy based upon the molecular composition of the tumor. See *Targeted Therapy* above for more information on specific recommendations.

Patients with non-pontine DMG, H3 K27-altered can receive either standard brain RT alone or standard brain RT with concurrent and adjuvant TMZ alone or with lomustine. Patients with pontine located tumors, including DMG, H3 K27-altered or pediatric diffuse high-grade glioma, H3 wild-type, and IDH wild-type, should receive standard brain RT alone if clinical trial enrollment is not possible.

Follow-up and Recurrence

Most pediatric patients with diffuse high-grade gliomas eventually develop tumor recurrence or progression. Therefore, patients with recurrent or progressive disease should be followed closely with brain MRI scans



NCCN Guidelines Version 1.2024

Pediatric Central Nervous System Cancers

starting at 2 to 6 weeks post-irradiation, then every 2 to 3 months for 1 year, then every 3 to 6 months indefinitely after the completion of treatment for newly diagnosed disease. Pseudo-progression may occur within 6 to 9 months after RT and can be seen on MRI; therefore, pseudo-progression should be considered if MRI changes are noted in this time period. Management of recurrent or progressive disease depends on the extent of disease and the patient's condition. The efficacy of current treatment options remains poor; therefore, enrollment in a clinical trial, whenever possible, is preferred for the management of recurrent or progressive disease. Surgical resection of locally recurrent disease is reasonable followed by an additional brain MRI scan. However, enrollment in a phase 0 or preoperative clinical trial should be considered before resection. If recurrent or progressive local disease is not resectable or if it is diffuse with multiple lesions, then surgery can still be considered for large symptomatic lesions. Re-resection at the time of recurrence may improve outcomes; however, tumor involvement in specific critical brain areas and poor performance status may be associated with unfavorable re-resection outcomes.

Preferred systemic therapy options for recurrent disease include but are not limited to dabrafenib/trametinib⁹¹ or vemurafenib⁸⁴ for *BRAF* V600E-mutated tumors, larotrectinib⁹⁹ or entrectinib⁹⁸ for *TRK*-fusion positive tumors, and nivolumab^{101,102} or pembrolizumab¹⁰³ for hypermutant tumors. Re-irradiation, if feasible, is an alternative option. Patients with poor performance status should receive palliative/best supportive care. Recommended regimens for palliation are oral etoposide,¹⁰⁴ bevacizumab (or an FDA-approved biosimilar),¹⁰⁵ or nitrosoureas (lomustine or carmustine).⁵⁶

Summary

Pediatric CNS cancers are the leading cause of cancer-related death in children. Pediatric diffuse high-grade gliomas are highly aggressive tumors

with poor prognoses. Referral for cancer predisposition evaluation and/or genetic counseling should be considered for patients with pediatric diffuse high-grade gliomas linked to certain inherited cancer predisposition syndromes. All patients should be cared for by a multidisciplinary team with experience managing pediatric CNS tumors. Clinical trial participation is recommended as the preferred treatment option for patients with pediatric diffuse high-grade gliomas. Outside of a clinical trial, the main treatment paradigm includes surgery followed by systemic therapy with or without radiation therapy. Recent advances in molecular profiling have expanded the use of targeted therapies in patients whose tumors harbor certain alterations. However, nearly all patients will experience recurrent disease which has limited treatment options. Subsequent versions of the Guidelines will address additional tumor types.





NCCN Guidelines Version 1.2024

Pediatric Central Nervous System Cancers

References

1. Pfister SM, Reyes-Mugica M, Chan JKC, et al. A summary of the inaugural WHO classification of pediatric tumors: Transitioning from the optical into the molecular era. *Cancer Discov* 2022;12:331-355. Available at: <https://www.ncbi.nlm.nih.gov/pubmed/34921008>.
2. American Cancer Society. Key Statistics for Brain and Spinal Cord Tumors in Children. 2022. Available at: <https://www.cancer.org/cancer/brain-spinal-cord-tumors-children/about/key-statistics.html>. Accessed April 26, 2022.
3. American Cancer Society. Cancer Facts and Figures 2022. Available at: <https://www.cancer.org/latest-news/facts-and-figures-2022.html>. Accessed April 26, 2022.
4. Ostrom QT, Patil N, Cioffi G, et al. CBTRUS statistical report: Primary brain and other central nervous system tumors diagnosed in the United States in 2013-2017. *Neuro Oncol* 2020;22:iv1-iv96. Available at: <https://www.ncbi.nlm.nih.gov/pubmed/33123732>.
5. U.S. National Library of Medicine-Key MEDLINE® Indicators. Available at: http://www.nlm.nih.gov/bsd/bsd_key.html. Accessed July 24, 2014.
6. Louis DN, Perry A, Wesseling P, et al. The 2021 WHO classification of tumors of the central nervous system: A summary. *Neuro Oncol* 2021;23:1231-1251. Available at: <https://www.ncbi.nlm.nih.gov/pubmed/34185076>.
7. Coleman C, Stoller S, Grotzer M, et al. Pediatric hemispheric high-grade glioma: targeting the future. *Cancer Metastasis Rev* 2020;39:245-260. Available at: <https://www.ncbi.nlm.nih.gov/pubmed/31989507>.
8. Subramanian S, Ahmad T. Childhood Brain Tumors. StatPearls. Treasure Island (FL); 2022.
9. Johnson KJ, Cullen J, Barnholtz-Sloan JS, et al. Childhood brain tumor epidemiology: a brain tumor epidemiology consortium review. *Cancer Epidemiol Biomarkers Prev* 2014;23:2716-2736. Available at: <https://www.ncbi.nlm.nih.gov/pubmed/25192704>.
10. Hottinger AF, Khakoo Y. Neurooncology of familial cancer syndromes. *J Child Neurol* 2009;24:1526-1535. Available at: <https://www.ncbi.nlm.nih.gov/pubmed/19955345>.
11. Stefanaki K, Alexiou GA, Stefanaki C, Prodromou N. Tumors of central and peripheral nervous system associated with inherited genetic syndromes. *Pediatr Neurosurg* 2012;48:271-285. Available at: <https://www.ncbi.nlm.nih.gov/pubmed/23796843>.
12. Braganza MZ, Kitahara CM, Berrington de Gonzalez A, et al. Ionizing radiation and the risk of brain and central nervous system tumors: a systematic review. *Neuro Oncol* 2012;14:1316-1324. Available at: <https://www.ncbi.nlm.nih.gov/pubmed/22952197>.
13. Ostrom QT, Adel Fahmideh M, Cote DJ, et al. Risk factors for childhood and adult primary brain tumors. *Neuro Oncol* 2019;21:1357-1375. Available at: <https://www.ncbi.nlm.nih.gov/pubmed/31301133>.
14. Udaka YT, Packer RJ. Pediatric brain tumors. *Neurol Clin* 2018;36:533-556. Available at: <https://www.ncbi.nlm.nih.gov/pubmed/30072070>.
15. Vern-Gross TZ, Schreiber JE, Broniscer A, et al. Prospective evaluation of local control and late effects of conformal radiation therapy in children, adolescents, and young adults with high-grade glioma. *Neuro Oncol* 2014;16:1652-1660. Available at: <https://www.ncbi.nlm.nih.gov/pubmed/24908655>.
16. Pollack IF, Agnihotri S, Broniscer A. Childhood brain tumors: current management, biological insights, and future directions. *J Neurosurg Pediatr* 2019;23:261-273. Available at: <https://www.ncbi.nlm.nih.gov/pubmed/30835699>.
17. Goncalves FG, Viaene AN, Vossough A. Advanced magnetic resonance imaging in pediatric glioblastomas. *Front Neurol*





NCCN Guidelines Version 1.2024

Pediatric Central Nervous System Cancers

2021;12:733323. Available at:

<https://www.ncbi.nlm.nih.gov/pubmed/34858308>.

18. Cooney TM, Cohen KJ, Guimaraes CV, et al. Response assessment in diffuse intrinsic pontine glioma: recommendations from the Response Assessment in Pediatric Neuro-Oncology (RAPNO) working group. *Lancet Oncol* 2020;21:e330-e336. Available at:

<https://www.ncbi.nlm.nih.gov/pubmed/32502459>.

19. Erker C, Tamrazi B, Poussaint TY, et al. Response assessment in paediatric high-grade glioma: recommendations from the Response Assessment in Pediatric Neuro-Oncology (RAPNO) working group. *Lancet Oncol* 2020;21:e317-e329. Available at:

<https://www.ncbi.nlm.nih.gov/pubmed/32502458>.

20. Jaspan T, Morgan PS, Warmuth-Metz M, et al. Response assessment in pediatric neuro-oncology: Implementation and expansion of the RANO criteria in a randomized phase II trial of pediatric patients with newly diagnosed high-grade gliomas. *AJNR Am J Neuroradiol* 2016;37:1581-1587. Available at:

<https://www.ncbi.nlm.nih.gov/pubmed/27127006>.

21. Ellingson BM, Bendszus M, Boxerman J, et al. Consensus recommendations for a standardized brain tumor imaging protocol in clinical trials. *Neuro Oncol* 2015;17:1188-1198. Available at:

<https://www.ncbi.nlm.nih.gov/pubmed/26250565>.

22. Barajas RF, Jr., Chang JS, Segal MR, et al. Differentiation of recurrent glioblastoma multiforme from radiation necrosis after external beam radiation therapy with dynamic susceptibility-weighted contrast-enhanced perfusion MR imaging. *Radiology* 2009;253:486-496. Available at:

<https://www.ncbi.nlm.nih.gov/pubmed/19789240>.

23. Wan B, Wang S, Tu M, et al. The diagnostic performance of perfusion MRI for differentiating glioma recurrence from pseudoprogression: A meta-analysis. *Medicine (Baltimore)* 2017;96:e6333. Available at:

<https://www.ncbi.nlm.nih.gov/pubmed/28296759>.

24. van Dijken BRJ, van Laar PJ, Holtman GA, van der Hoorn A. Diagnostic accuracy of magnetic resonance imaging techniques for treatment response evaluation in patients with high-grade glioma, a systematic review and meta-analysis. *Eur Radiol* 2017;27:4129-4144. Available at: <https://www.ncbi.nlm.nih.gov/pubmed/28332014>.

25. Dallery F, Bouzerar R, Michel D, et al. Perfusion magnetic resonance imaging in pediatric brain tumors. *Neuroradiology* 2017;59:1143-1153. Available at: <https://www.ncbi.nlm.nih.gov/pubmed/28861622>.

26. Vajapeyam S, Stamoulis C, Ricci K, et al. Automated processing of dynamic contrast-enhanced MRI: Correlation of advanced pharmacokinetic metrics with tumor grade in pediatric brain tumors. *AJNR Am J Neuroradiol* 2017;38:170-175. Available at: <https://www.ncbi.nlm.nih.gov/pubmed/27633807>.

27. Miyazaki K, Jerome NP, Collins DJ, et al. Demonstration of the reproducibility of free-breathing diffusion-weighted MRI and dynamic contrast enhanced MRI in children with solid tumours: a pilot study. *Eur Radiol* 2015;25:2641-2650. Available at: <https://www.ncbi.nlm.nih.gov/pubmed/25773937>.

28. Heye AK, Culling RD, Valdes Hernandez Mdel C, et al. Assessment of blood-brain barrier disruption using dynamic contrast-enhanced MRI. A systematic review. *Neuroimage Clin* 2014;6:262-274. Available at: <https://www.ncbi.nlm.nih.gov/pubmed/25379439>.

29. Anzalone N, Castellano A, Cadioli M, et al. Brain gliomas: Multicenter standardized assessment of dynamic contrast-enhanced and dynamic susceptibility contrast MR images. *Radiology* 2018;287:933-943. Available at: <https://www.ncbi.nlm.nih.gov/pubmed/29361245>.

30. Dangouloff-Ros V, Deroulers C, Foissac F, et al. Arterial spin labeling to predict brain tumor grading in children: Correlations between histopathologic vascular density and perfusion MR imaging. *Radiology* 2016;281:553-566. Available at: <https://www.ncbi.nlm.nih.gov/pubmed/27257950>.





NCCN Guidelines Version 1.2024

Pediatric Central Nervous System Cancers

31. Hales PW, d'Arco F, Cooper J, et al. Arterial spin labelling and diffusion-weighted imaging in paediatric brain tumours. *Neuroimage Clin* 2019;22:101696. Available at:

<https://www.ncbi.nlm.nih.gov/pubmed/30735859>.

32. Yeom KW, Mitchell LA, Lober RM, et al. Arterial spin-labeled perfusion of pediatric brain tumors. *AJNR Am J Neuroradiol* 2014;35:395-401.

Available at: <https://www.ncbi.nlm.nih.gov/pubmed/23907239>.

33. Deibler AR, Pollock JM, Kraft RA, et al. Arterial spin-labeling in routine clinical practice, part 1: technique and artifacts. *AJNR Am J Neuroradiol* 2008;29:1228-1234. Available at:

<https://www.ncbi.nlm.nih.gov/pubmed/18372417>.

34. Gupta PK, Saini J, Sahoo P, et al. Role of dynamic contrast-enhanced perfusion magnetic resonance imaging in grading of pediatric brain tumors on 3T. *Pediatr Neurosurg* 2017;52:298-305. Available at:

<https://www.ncbi.nlm.nih.gov/pubmed/28848203>.

35. Zhang H, Ma L, Wang Q, et al. Role of magnetic resonance spectroscopy for the differentiation of recurrent glioma from radiation necrosis: a systematic review and meta-analysis. *Eur J Radiol* 2014;83:2181-2189. Available at:

<https://www.ncbi.nlm.nih.gov/pubmed/25452098>.

36. American Cancer Society. Tests for Brain and Spinal Cord Tumors in Children. 2022. Available at:

<https://www.cancer.org/cancer/brain-spinal-cord-tumors-children/detection-diagnosis-staging/how-diagnosed.html>. Accessed July 25, 2022.

37. Ryall S, Zapotocky M, Fukuoka K, et al. Integrated molecular and clinical analysis of 1,000 pediatric low-grade gliomas. *Cancer Cell* 2020;37:569-583.e5. Available at:

<https://www.ncbi.nlm.nih.gov/pubmed/32289278>.

38. Clarke M, Mackay A, Ismer B, et al. Infant high-grade gliomas comprise multiple subgroups characterized by novel targetable gene fusions and favorable outcomes. *Cancer Discov* 2020;10:942-963.

Available at: <https://www.ncbi.nlm.nih.gov/pubmed/32238360>.

39. Guerreiro Stucklin AS, Ryall S, Fukuoka K, et al. Alterations in ALK/ROS1/NTRK/MET drive a group of infantile hemispheric gliomas. *Nature Communications* 2019;10:4343. Available at:

<https://doi.org/10.1038/s41467-019-12187-5>.

40. Johnson A, Severson E, Gay L, et al. Comprehensive genomic profiling of 282 pediatric low- and high-grade gliomas reveals genomic drivers, tumor mutational burden, and hypermutation signatures. *Oncologist* 2017;22:1478-1490. Available at:

<https://www.ncbi.nlm.nih.gov/pubmed/28912153>.

41. Ellison DW, Hawkins C, Jones DTW, et al. cIMPACT-NOW update 4: diffuse gliomas characterized by MYB, MYBL1, or FGFR1 alterations or BRAF(V600E) mutation. *Acta Neuropathol* 2019;137:683-687. Available at: <https://www.ncbi.nlm.nih.gov/pubmed/30848347>.

42. Louis DN, Wesseling P, Aldape K, et al. cIMPACT-NOW update 6: new entity and diagnostic principle recommendations of the cIMPACT-Utrecht meeting on future CNS tumor classification and grading. *Brain Pathol* 2020;30:844-856. Available at:

<https://www.ncbi.nlm.nih.gov/pubmed/32307792>.

43. Zhang J, Walsh MF, Wu G, et al. Germline mutations in predisposition genes in pediatric cancer. *N Engl J Med* 2015;373:2336-2346. Available at: <https://www.ncbi.nlm.nih.gov/pubmed/26580448>.

44. Akhavanfard S, Padmanabhan R, Yehia L, et al. Comprehensive germline genomic profiles of children, adolescents and young adults with solid tumors. *Nat Commun* 2020;11:2206. Available at:

<https://www.ncbi.nlm.nih.gov/pubmed/32371905>.

45. Balogun JA, Rutka JT. Surgery of intracranial gliomas in children. *Prog Neurol Surg* 2018;30:204-217. Available at:

<https://www.ncbi.nlm.nih.gov/pubmed/29241176>.

46. Pollack IF, Boyett JM, Yates AJ, et al. The influence of central review on outcome associations in childhood malignant gliomas: results from the CCG-945 experience. *Neuro Oncol* 2003;5:197-207. Available at:

<https://www.ncbi.nlm.nih.gov/pubmed/12816726>.





NCCN Guidelines Version 1.2024

Pediatric Central Nervous System Cancers

47. Finlay JL, Boyett JM, Yates AJ, et al. Randomized phase III trial in childhood high-grade astrocytoma comparing vincristine, lomustine, and prednisone with the eight-drugs-in-1-day regimen. *Children's Cancer Group. J Clin Oncol* 1995;13:112-123. Available at: <https://www.ncbi.nlm.nih.gov/pubmed/7799011>.

48. Silva da Costa MD, Camargo NC, Dastoli PA, et al. High-grade gliomas in children and adolescents: is there a role for reoperation? *J Neurosurg Pediatr* 2020;27:160-169. Available at: <https://www.ncbi.nlm.nih.gov/pubmed/33307529>.

49. McCrea HJ, Bander ED, Venn RA, et al. Sex, Age, Anatomic Location, and Extent of Resection Influence Outcomes in Children With High-grade Glioma. *Neurosurgery* 2015;77:443-452; discussion 452-453. Available at: <https://www.ncbi.nlm.nih.gov/pubmed/26083157>.

50. Napieralska A, Krzywon A, Mizia-Malarz A, et al. High-Grade Gliomas in Children-A Multi-Institutional Polish Study. *Cancers (Basel)* 2021;13. Available at: <https://www.ncbi.nlm.nih.gov/pubmed/33923337>.

51. Wolff JE, Driever PH, Erdlenbruch B, et al. Intensive chemotherapy improves survival in pediatric high-grade glioma after gross total resection: results of the HIT-GBM-C protocol. *Cancer* 2010;116:705-712. Available at: <https://www.ncbi.nlm.nih.gov/pubmed/19957326>.

52. Kramm CM, Wagner S, Van Gool S, et al. Improved survival after gross total resection of malignant gliomas in pediatric patients from the HIT-GBM studies. *Anticancer Res* 2006;26:3773-3779. Available at: <https://www.ncbi.nlm.nih.gov/pubmed/17094400>.

53. Hatoum R, Chen J-S, Lavergne P, et al. Extent of Tumor Resection and Survival in Pediatric Patients With High-Grade Gliomas: A Systematic Review and Meta-analysis. *JAMA Network Open* 2022;5:e2226551. Available at: <https://doi.org/10.1001/jamanetworkopen.2022.26551>.

54. Birk HS, Han SJ, Butowski NA. Treatment options for recurrent high-grade gliomas. *CNS Oncol* 2017;6:61-70. Available at: <https://www.ncbi.nlm.nih.gov/pubmed/28001091>.

55. Greenhalgh J, Weston J, Dundar Y, et al. Antiepileptic drugs as prophylaxis for postcraniotomy seizures. *Cochrane Database Syst Rev* 2020;4:CD007286. Available at: <https://www.ncbi.nlm.nih.gov/pubmed/32343399>.

56. Jakacki RI, Cohen KJ, Buxton A, et al. Phase 2 study of concurrent radiotherapy and temozolomide followed by temozolomide and lomustine in the treatment of children with high-grade glioma: a report of the Children's Oncology Group ACNS0423 study. *Neuro Oncol* 2016;18:1442-1450. Available at: <https://www.ncbi.nlm.nih.gov/pubmed/27006176>.

57. Cohen KJ, Pollack IF, Zhou T, et al. Temozolomide in the treatment of high-grade gliomas in children: a report from the Children's Oncology Group. *Neuro Oncol* 2011;13:317-323. Available at: <https://www.ncbi.nlm.nih.gov/pubmed/21339192>.

58. Chambrelant I, Eber J, Antoni D, et al. Proton Therapy and Gliomas: A Systematic Review. *Radiation* 2021;1:218-233. Available at: <https://www.mdpi.com/2673-592X/1/3/19>.

59. Mizumoto M, Oshiro Y, Yamamoto T, et al. Proton Beam Therapy for Pediatric Brain Tumor. *Neurol Med Chir (Tokyo)* 2017;57:343-355. Available at: <https://www.ncbi.nlm.nih.gov/pubmed/28603224>.

60. Hug EB, Muentner MW, Archambeau JO, et al. Conformal proton radiation therapy for pediatric low-grade astrocytomas. *Strahlenther Onkol* 2002;178:10-17. Available at: <https://www.ncbi.nlm.nih.gov/pubmed/11977386>.

61. Greenberger BA, Pulsifer MB, Ebb DH, et al. Clinical outcomes and late endocrine, neurocognitive, and visual profiles of proton radiation for pediatric low-grade gliomas. *Int J Radiat Oncol Biol Phys* 2014;89:1060-1068. Available at: <https://www.ncbi.nlm.nih.gov/pubmed/25035209>.

62. Hauswald H, Rieken S, Ecker S, et al. First experiences in treatment of low-grade glioma grade I and II with proton therapy. *Radiat Oncol* 2012;7:189. Available at: <https://www.ncbi.nlm.nih.gov/pubmed/23140402>.





NCCN Guidelines Version 1.2024

Pediatric Central Nervous System Cancers

63. Skeie BS, Enger PO, Brogger J, et al. gamma knife surgery versus reoperation for recurrent glioblastoma multiforme. *World Neurosurg* 2012;78:658-669. Available at:

<https://www.ncbi.nlm.nih.gov/pubmed/22484078>.

64. Minniti G, Niyazi M, Alongi F, et al. Current status and recent advances in reirradiation of glioblastoma. *Radiation Oncology* 2021;16:36. Available at:

<https://doi.org/10.1186/s13014-021-01767-9>.

65. Ziu M, Goyal S, Olson JJ. Congress of Neurological Surgeons systematic review and evidence-based guidelines update on the role of radiation therapy in the management of progressive and recurrent glioblastoma in adults. *Journal of Neuro-Oncology* 2022;158:255-264. Available at:

<https://doi.org/10.1007/s11060-021-03857-w>.

66. Amelio D, Amichetti M. Radiation therapy for the treatment of recurrent glioblastoma: an overview. *Cancers (Basel)* 2012;4:257-280. Available at:

<https://www.ncbi.nlm.nih.gov/pubmed/24213239>.

67. Shrieve DC, Alexander E, 3rd, Wen PY, et al. Comparison of stereotactic radiosurgery and brachytherapy in the treatment of recurrent glioblastoma multiforme. *Neurosurgery* 1995;36:275-282; discussion 282-284. Available at:

<https://www.ncbi.nlm.nih.gov/pubmed/7731507>.

68. Tsang DS, Oliveira C, Bouffet E, et al. Repeat irradiation for children with supratentorial high-grade glioma. *Pediatr Blood Cancer* 2019;66:e27881. Available at:

<https://www.ncbi.nlm.nih.gov/pubmed/31207154>.

69. Pollack IF, Stewart CF, Kocak M, et al. A phase II study of gefitinib and irradiation in children with newly diagnosed brainstem gliomas: a report from the Pediatric Brain Tumor Consortium. *Neuro Oncol* 2011;13:290-297. Available at:

<https://www.ncbi.nlm.nih.gov/pubmed/21292687>.

70. Jennings MT, Sposto R, Boyett JM, et al. Preradiation chemotherapy in primary high-risk brainstem tumors: phase II study CCG-9941 of the Children's Cancer Group. *J Clin Oncol* 2002;20:3431-3437. Available at:

<https://www.ncbi.nlm.nih.gov/pubmed/12177103>.

71. Cohen KJ, Heideman RL, Zhou T, et al. Temozolomide in the treatment of children with newly diagnosed diffuse intrinsic pontine gliomas: a report from the Children's Oncology Group. *Neuro Oncol* 2011;13:410-416. Available at:

<https://www.ncbi.nlm.nih.gov/pubmed/21345842>.

72. Bradley KA, Zhou T, McNall-Knapp RY, et al. Motexafin-gadolinium and involved field radiation therapy for intrinsic pontine glioma of childhood: a Children's Oncology Group phase 2 study. *Int J Radiat Oncol Biol Phys* 2013;85:e55-60. Available at:

<https://www.ncbi.nlm.nih.gov/pubmed/23092726>.

73. Freeman CR, Krischer JP, Sanford RA, et al. Final results of a study of escalating doses of hyperfractionated radiotherapy in brain stem tumors in children: a Pediatric Oncology Group study. *Int J Radiat Oncol Biol Phys* 1993;27:197-206. Available at:

<https://www.ncbi.nlm.nih.gov/pubmed/8407392>.

74. Gallitto M, Lazarev S, Wasserman I, et al. Role of radiation therapy in the management of diffuse intrinsic pontine glioma: A systematic review. *Adv Radiat Oncol* 2019;4:520-531. Available at:

<https://www.ncbi.nlm.nih.gov/pubmed/31360809>.

75. Zaghloul MS, Eldebawy E, Ahmed S, et al. Hypofractionated conformal radiotherapy for pediatric diffuse intrinsic pontine glioma (DIPG): a randomized controlled trial. *Radiother Oncol* 2014;111:35-40. Available at:

<https://www.ncbi.nlm.nih.gov/pubmed/24560760>.

76. Hu X, Fang Y, Hui X, et al. Radiotherapy for diffuse brainstem glioma in children and young adults. *Cochrane Database Syst Rev* 2016:CD010439. Available at:

<https://www.ncbi.nlm.nih.gov/pubmed/27378212>.

77. Zaghloul MS, Akoush H, Ahmed S, et al. Hypofractionated Radiation for Pediatric Diffuse Intrinsic Pontine Glioma (DIPG): Younger Children Have Better Survival. *Int J Radiat Oncol Biol Phys* 2018;101:1008-1009. Available at:

<https://www.sciencedirect.com/science/article/pii/S0360301618302001>.





NCCN Guidelines Version 1.2024

Pediatric Central Nervous System Cancers

78. Zaghloul MS, Nasr A, Tolba M, et al. Hypofractionated Radiation Therapy For Diffuse Intrinsic Pontine Glioma: A Noninferiority Randomized Study Including 253 Children. *Int J Radiat Oncol Biol Phys* 2022;113:360-368. Available at: <https://www.ncbi.nlm.nih.gov/pubmed/35150788>.

79. Freese C, Takiar V, Fouladi M, et al. Radiation and subsequent reirradiation outcomes in the treatment of diffuse intrinsic pontine glioma and a systematic review of the reirradiation literature. *Pract Radiat Oncol* 2017;7:86-92. Available at: <https://www.ncbi.nlm.nih.gov/pubmed/28274399>.

80. Lu VM, Welby JP, Mahajan A, et al. Reirradiation for diffuse intrinsic pontine glioma: a systematic review and meta-analysis. *Childs Nerv Syst* 2019;35:739-746. Available at: <https://www.ncbi.nlm.nih.gov/pubmed/30879125>.

81. Amsbaugh MJ, Mahajan A, Thall PF, et al. A phase 1/2 trial of reirradiation for diffuse intrinsic pontine glioma. *Int J Radiat Oncol Biol Phys* 2019;104:144-148. Available at: <https://www.ncbi.nlm.nih.gov/pubmed/30610915>.

82. Duffner PK, Krischer JP, Burger PC, et al. Treatment of infants with malignant gliomas: the Pediatric Oncology Group experience. *J Neurooncol* 1996;28:245-256. Available at: <https://www.ncbi.nlm.nih.gov/pubmed/8832466>.

83. Espinoza JC, Haley K, Patel N, et al. Outcome of young children with high-grade glioma treated with irradiation-avoiding intensive chemotherapy regimens: Final report of the Head Start II and III trials. *Pediatr Blood Cancer* 2016;63:1806-1813. Available at: <https://www.ncbi.nlm.nih.gov/pubmed/27332770>.

84. Nicolaidis T, Nazemi KJ, Crawford J, et al. Phase I study of vemurafenib in children with recurrent or progressive BRAF(V600E) mutant brain tumors: Pacific Pediatric Neuro-Oncology Consortium study (PNOC-002). *Oncotarget* 2020;11:1942-1952. Available at: <https://www.ncbi.nlm.nih.gov/pubmed/32523649>.

85. Gierke M, Sperveslage J, Schwab D, et al. Analysis of IDH1-R132 mutation, BRAF V600 mutation and KIAA1549-BRAF fusion transcript status in central nervous system tumors supports pediatric tumor classification. *J Cancer Res Clin Oncol* 2016;142:89-100. Available at: <https://www.ncbi.nlm.nih.gov/pubmed/26115961>.

86. Kleinschmidt-DeMasters BK, Aisner DL, Birks DK, Foreman NK. Epithelioid GBMs Show a High Percentage of BRAF V600E Mutation. *The Am J Surg Pathol* 2013;37:685-698. Available at: <https://www.ncbi.nlm.nih.gov/pubmed/23552385>.

87. Schindler G, Capper D, Meyer J, et al. Analysis of BRAF V600E mutation in 1,320 nervous system tumors reveals high mutation frequencies in pleomorphic xanthoastrocytoma, ganglioglioma and extra-cerebellar pilocytic astrocytoma. *Acta Neuropathol* 2011;121:397-405. Available at: <https://www.ncbi.nlm.nih.gov/pubmed/21274720>.

88. Hatzivassiliou G, Song K, Yen I, et al. RAF inhibitors prime wild-type RAF to activate the MAPK pathway and enhance growth. *Nature* 2010;464:431-435. Available at: <https://doi.org/10.1038/nature08833>.

89. Poulikakos PI, Zhang C, Bollag G, et al. RAF inhibitors transactivate RAF dimers and ERK signalling in cells with wild-type BRAF. *Nature* 2010;464:427-430. Available at: <https://doi.org/10.1038/nature08902>.

90. Su F, Viros A, Milagre C, et al. RAS Mutations in Cutaneous Squamous-Cell Carcinomas in Patients Treated with BRAF Inhibitors. *New England Journal of Medicine* 2012;366:207-215. Available at: <https://www.nejm.org/doi/full/10.1056/NEJMoa1105358>.

91. Toll SA, Tran HN, Cotter J, et al. Sustained response of three pediatric BRAF(V600E) mutated high-grade gliomas to combined BRAF and MEK inhibitor therapy. *Oncotarget* 2019;10:551-557. Available at: <https://www.ncbi.nlm.nih.gov/pubmed/30728904>.

92. Marks AM, Bindra RS, DiLuna ML, et al. Response to the BRAF/MEK inhibitors dabrafenib/trametinib in an adolescent with a BRAF V600E mutated anaplastic ganglioglioma intolerant to vemurafenib. *Pediatric*





NCCN Guidelines Version 1.2024

Pediatric Central Nervous System Cancers

Blood & Cancer 2018;65:e26969. Available at:

<https://onlinelibrary.wiley.com/doi/abs/10.1002/pbc.26969>.

93. Robinson GW, Orr BA, Gajjar A. Complete clinical regression of a BRAF V600E-mutant pediatric glioblastoma multiforme after BRAF inhibitor therapy. *BMC Cancer* 2014;14:258. Available at:

<https://doi.org/10.1186/1471-2407-14-258>.

94. Bautista F, Paci A, Minard-Colin V, et al. Vemurafenib in pediatric patients with BRAFV600E mutated high-grade gliomas. *Pediatric Blood & Cancer* 2014;61:1101-1103. Available at:

<https://onlinelibrary.wiley.com/doi/abs/10.1002/pbc.24891>.

95. Gatalica Z, Xiu J, Swensen J, Vranic S. Molecular characterization of cancers with NTRK gene fusions. *Mod Pathol* 2019;32:147-153. Available at:

<https://www.ncbi.nlm.nih.gov/pubmed/30171197>.

96. Amatu A, Sartore-Bianchi A, Siena S. NTRK gene fusions as novel targets of cancer therapy across multiple tumour types. *ESMO Open* 2016;1:e000023. Available at:

<https://www.ncbi.nlm.nih.gov/pubmed/27843590>.

97. Drilon A, Laetsch TW, Kummar S, et al. Efficacy of Larotrectinib in TRK Fusion-Positive Cancers in Adults and Children. *N Engl J Med* 2018;378:731-739. Available at:

<https://www.ncbi.nlm.nih.gov/pubmed/29466156>.

98. Desai AV, Robinson GW, Gauvain K, et al. Entrectinib in children and young adults with solid or primary CNS tumors harboring NTRK, ROS1 or ALK aberrations (STARTRK-NG). *Neuro Oncol* 2022;24:1776-1789. Available at:

<https://www.ncbi.nlm.nih.gov/pubmed/35395680>.

99. Laetsch TW, DuBois SG, Mascarenhas L, et al. Larotrectinib for paediatric solid tumours harbouring NTRK gene fusions: phase 1 results from a multicentre, open-label, phase 1/2 study. *Lancet Oncol* 2018;19:705-714. Available at:

<https://www.ncbi.nlm.nih.gov/pubmed/29606586>.

100. Doebele RC, Drilon A, Paz-Ares L, et al. Entrectinib in patients with advanced or metastatic NTRK fusion-positive solid tumours: integrated analysis of three phase 1-2 trials. *Lancet Oncol* 2020;21:271-282. Available at:

<https://www.ncbi.nlm.nih.gov/pubmed/31838007>.

101. Bouffet E, Larouche V, Campbell BB, et al. Immune Checkpoint Inhibition for Hypermutant Glioblastoma Multiforme Resulting From Germline Biallelic Mismatch Repair Deficiency. *J Clin Oncol* 2016;34:2206-2211. Available at:

<https://www.ncbi.nlm.nih.gov/pubmed/27001570>.

102. Larouche V, Atkinson J, Albrecht S, et al. Sustained complete response of recurrent glioblastoma to combined checkpoint inhibition in a young patient with constitutional mismatch repair deficiency. *Pediatr Blood Cancer* 2018;65:e27389. Available at:

<https://www.ncbi.nlm.nih.gov/pubmed/30160041>.

103. Cacciotti C, Choi J, Alexandrescu S, et al. Immune checkpoint inhibition for pediatric patients with recurrent/refractory CNS tumors: a single institution experience. *J Neurooncol* 2020;149:113-122. Available at:

<https://www.ncbi.nlm.nih.gov/pubmed/32627129>.

104. Needle MN, Molloy PT, Geyer JR, et al. Phase II study of daily oral etoposide in children with recurrent brain tumors and other solid tumors. *Med Pediatr Oncol* 1997;29:28-32. Available at:

<https://www.ncbi.nlm.nih.gov/pubmed/9142202>.

105. Grill J, Massimino M, Bouffet E, et al. Phase II, open-label, randomized, multicenter trial (HERBY) of bevacizumab in pediatric patients with newly diagnosed high-grade glioma. *J Clin Oncol* 2018;36:951-958. Available at:

<https://www.ncbi.nlm.nih.gov/pubmed/29412784>.